



**PATIENT**

Luna Hansen

**SPECIES**

Feline

**BREED**

Domestic Medium Hair

**SEX**

Spayed female

**AGE**

1 ½ years

**WEIGHT**

5.9 lbs

**INTERPRETED BY**

Eric Lindquist, DMV  
DABVP, Cert. IVUSS

**IMAGING  
PERFORMED BY**

Dr. Krell

**HOSPITAL NAME**

Paws and Prairie AC

**REFERRING VET**

Dr. Krell

**INVOICE**

42833

**DATE**

12/1/22

**PRESENTING CLINICAL SIGNS**

History: Weight loss and GI symptoms noted this fall, lost 1.8 lbs since last spring. Owner feeding kitten food now to help increase nutrition/calories. Other cats are normal. Has been dewormed with profender twice, spring and fall. Patient is a good mouser. Weight did increase from 5.6lbs on 11/16 to 5.9 lbs today.

Abnormal PE/Chem/CBC/UA Results: PE: Thin BCS, unkempt coat, ownl. CBC: neutrophilia 15210/uL, eos 2543 u/L, RBC 6.28M/uL, Hg 9.3g/dL Chem: SDMA 18ug/dL, ALT 22 U/L, AST 14, U/L, AG 27 mmol/L

**ULTRASONOGRAPHIC EXAMINATION OF THE ABDOMEN**

**Urinary System**

The **urinary bladder**, trigone, and pelvic urethra presented normal thicknesses and normal tone. The ureters were not visible which is normal. No uroliths or sediment were visualized and anechoic urine was present. No evidence of inflammatory or neoplastic changes was noted. Ureteral papillae were normal.

The **kidneys** revealed normal size and structure, corticomedullary definition and ratio for this age. The cortices presented largely uniform texture with normal echogenic relationship to liver and spleen. Medullary structure differed distinctly from the cortex and no evidence of pelvic dilation was present. The capsules were acceptably uniform without significant irregularities. The left kidney measured 3.26 cm. The right kidney measured 3.77 cm.

**Adrenal Glands**

Both **adrenal glands** were visualized and recognized as having normal shape, size, position and echogenicity for this breed. The phrenic vasculature, glandular echogenicity and detail were unremarkable. Capsule, cortex, and medullary definition were normal for this age patient. The left adrenal gland measured 0.35 cm. The right adrenal gland measured 0.33 cm.

**Spleen**

The **spleen** presented a smooth homogeneous parenchyma hyperechoic to liver and renal cortical parenchyma. The capsule was smooth without noticeable expansion or deviation from within the spleen or adjacent pathology. The splenic vasculature demonstrated normal volume without signs of congestion or thrombosis. No sonographic evidence of acute or chronic inflammatory, neoplastic, or infarctual changes was noted.

**Liver**

The **liver** images submitted revealed subjectively normal liver size, contour, and structure. Parenchymal echogenicity was naturally coarse and hypoechoic to the spleen. Vascular and biliary tracts were of normal volume with no evidence of congestion. The gallbladder presented acceptably thin walls with primarily anechoic content. The cystic and common bile ducts were normal. No pathological hepatic



**PATIENT**

Luna Hansen

lymphadenopathy was evident. No overt structural evidence of inflammatory, infiltrative or regenerative pathology was evident.

**SPECIES**

Feline

**Gastrointestinal**

Examination of the **gastrointestinal tract** revealed a stomach and intestine free of stasis, of normal wall thickness, acceptable curvilinear mural detail, and peristaltic activity. Small and large intestine demonstrated normal luminal chyme and stool consistency respectively. No obstructive or overt infiltrative disease was noted. No associated abnormal lymphatic activity was noted.

**BREED**

Domestic Medium Hair

**Pancreas**

**SEX**

Spayed female

The base and limbs of the **pancreas** were observed to be largely isoechoic to surrounding omental fat. Pancreatic duct and capsular contour were acceptably normal and parenchyma respected normal curvilinear patterns. No overt evidence of active inflammatory or neoplastic disease was noted.

**AGE**

1 ½ years

**ULTRASONOGRAPHIC FINDINGS**

Structurally unremarkable abdomen.

**WEIGHT**

5.9 lbs

**INTERPRETATION OF THE FINDINGS & FURTHER RECOMMENDATIONS**

**INTERPRETED BY**

Eric Lindquist, DMV  
DABVP, Cert. IVUSS

There was no evidence of visceral pathology responsible for the weight loss. Occult parasitism, malassimilation and environmental issues should be all be considered, yet structurally there was no evidence of visceral disease.

**IMAGING PERFORMED BY**

Dr. Krell

**HOSPITAL NAME**

Paws and Prairie AC

**REFERRING VET**

Dr. Krell

**INVOICE**

42833

**DATE**

12/1/22





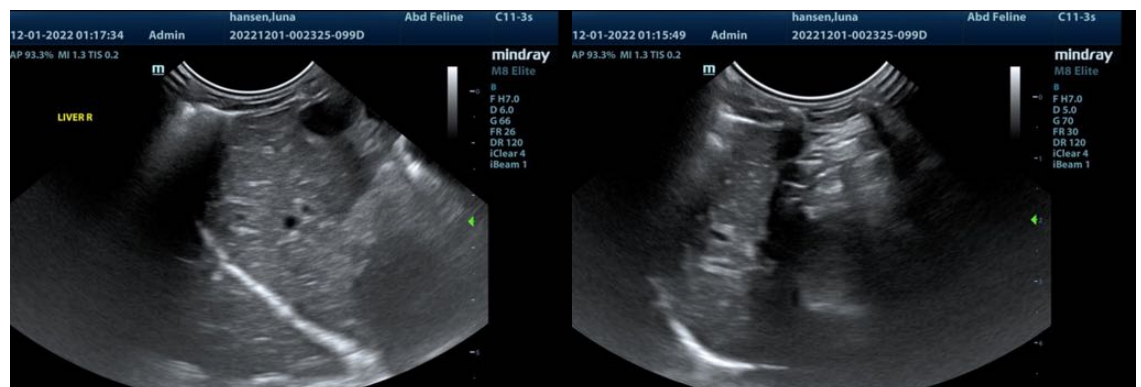

**PATIENT**

Luna Hansen

**SPECIES**

Feline

**BREED**

Domestic Medium Hair

**SEX**

Spayed female

**AGE**

1 ½ years

**WEIGHT**

5.9 lbs



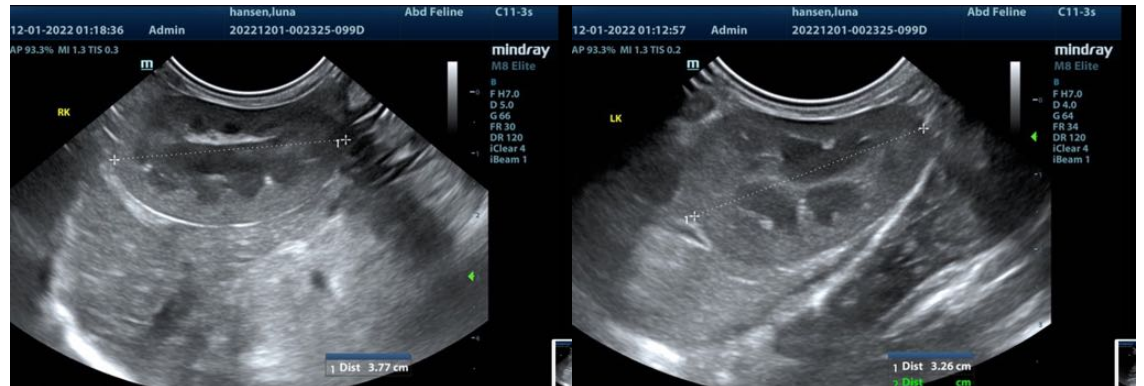

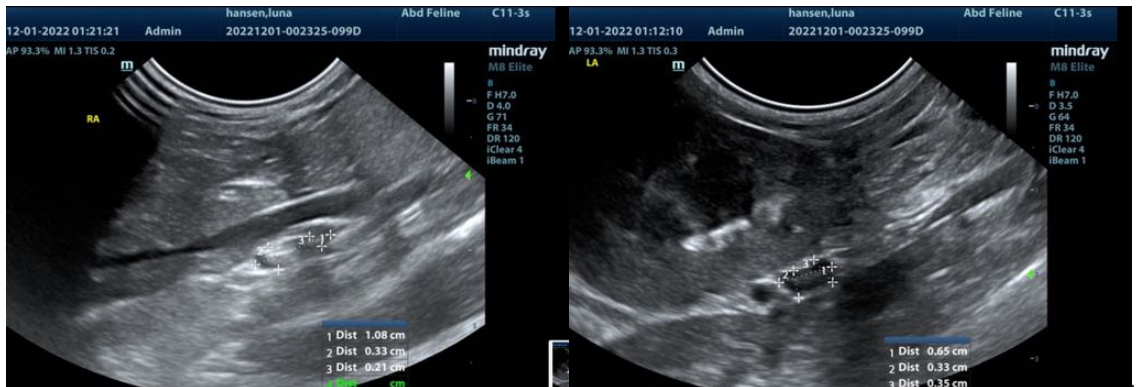

**INTERPRETED BY**

Eric Lindquist, DMV  
DABVP, Cert. IVUSS

**IMAGING PERFORMED BY**

Dr. Krell

**HOSPITAL NAME**

Paws and Prairie AC

**REFERRING VET**

Dr. Krell

**INVOICE**

42833

**DATE**

12/1/22

The information and recommendations provided are based on the images presented by the referring veterinarian/sonographer. No evaluation can be communicated regarding pathology that was not visible in the image/video clips provided.

Thank you for this referral. If the clinical or image interpretation does not parallel your findings or if I can be of any further assistance please contact me.

**Eric Lindquist, DMV, DABVP, Cert. IVUSS, CEO of SonoPath.com**  
info@SonoPath.com