



## PATIENT

Elsa Thomas

## SPECIES

Feline

## BREED

British Shorthair

## SEX

Spayed female

## AGE

7 years

## WEIGHT

12 lbs

## INTERPRETED BY

Eric Lindquist, DMV  
DABVP, Cert. IVUS

## IMAGING PERFORMED BY

Dr. Ryan Leal

## HOSPITAL NAME

Wellesley AH

## REFERRING VET

Dr. Dean

## INVOICE

68807

## DATE

11/18/25

## PRESENTING CLINICAL SIGNS

History: Pt presents for prescreening echo. Pt had pre-anesthetic labwork done prior to COHAT later this week which revealed a mild elevation in ProBNP. Screening echo pursued prior to COHAT anesthesia. Medications: Gabapentin PRN Problem List: Dental disease Mild elevation in ProBNP Abnormal PE/Chem/CBC/UA Results: PE: BCS 5/9, Brachycephalic conformation, no murmur, normal sinus rhythm, heavy calculus and moderate gingivitis CBC/Chem: Neut 2.6k (L); K 3.6 (L) ProBNP 130 (H)

## PRE-ANESTHETIC ECHOCARDIOGRAM

8 efficiency video clips from SDEP protocol provided.

All four chambers revealed normal volumes and contractility. No pericardial or pleural effusion noted. No gross abnormalities that would preclude anesthesia.

## INTERPRETATION OF THE FINDINGS & FURTHER RECOMMENDATIONS

**Category 1:** Anesthetic risk is considered normal to mild. No gross abnormalities noted on SDEPR Screening Echo to contraindicate anesthesia. Minimal to no left atrial enlargement noted on images presented.

- However, judicious fluid administration is advised with careful RR/RE monitoring to screen for fluid overload.
- Monitoring of blood pressure, SpO<sub>2</sub>, CO<sub>2</sub>, and auscultation of heart and lungs during anesthesia should be done during every procedure.





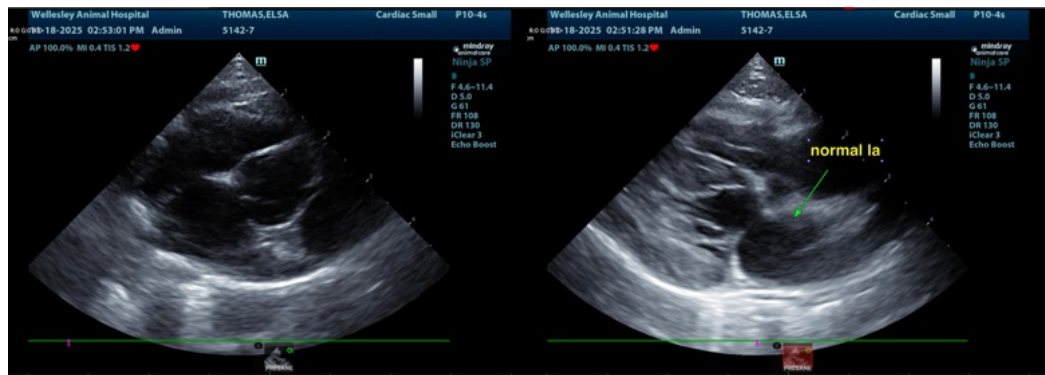

## PATIENT

Elsa Thomas

## SPECIES

Feline

## BREED

British Shorthair

## SEX

Spayed female

## AGE

7 years

## WEIGHT

12 lbs

## INTERPRETED BY

Eric Lindquist, DMV  
DABVP, Cert. IVUSS

## IMAGING PERFORMED BY

Dr. Ryan Leal

## HOSPITAL NAME

Wellesley AH

## REFERRING VET

Dr. Dean

## INVOICE

68807

## DATE

11/18/25



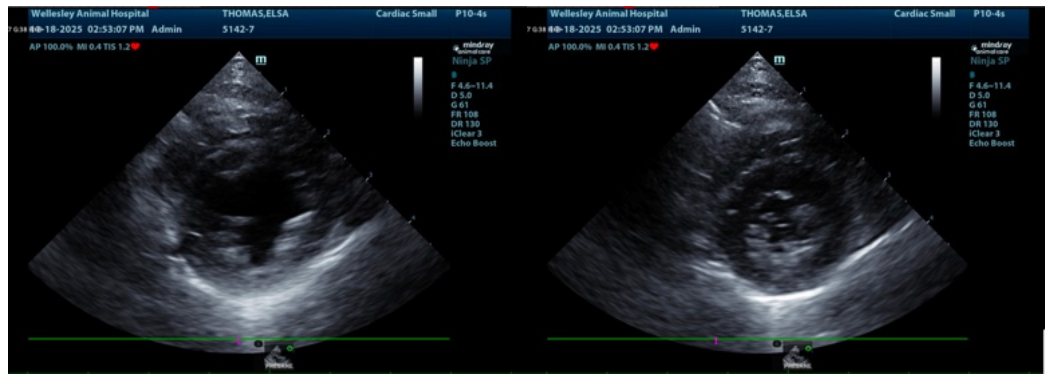

The information and recommendations provided are based on the images presented by the referring veterinarian/sonographer. No evaluation can be communicated regarding pathology that was not visible in the image/video clips provided.

Thank you for this referral. If the clinical or image interpretation does not parallel your findings or if I can be of any further assistance please contact me.

Eric Lindquist, DMV, DABVP (CFM), Cert. IVUSS, CEO of SonoPath.com

[info@SonoPath.com](mailto:info@SonoPath.com)