

IMAGING PERFORMED BY

IntraPet.com



DATE
10/22/21

PRESENTING CLINICAL SIGNS

History: Trouble breathing, fluid on the left side of the chest. No other history provided by the referring veterinarian. Hx from Animal Emergency Hospital included in attachments for reference.

Current Medications: Hydroxyzine/ Azithromycin.

PATIENT

Lab Results: Recheck results not provided. ER results (10/14) included in attachment.

Sunshine McGibney

Radiographs: ER radiographs attached separately.

Date of Previous IntraPet Ultrasound: No previous IntraPet scans.

Sedation: declined

Stat Report: not requested

SPECIES

Feline

ULTRASONOGRAPHIC EXAMINATION OF THE THORAX

BREED

Domestic Shorthair

The thorax in this patient revealed fat density that measured 1.54 cm. The fat density super imposed the heart. No free fluid was noted. The heart revealed normal volume. There was a large area in the left thorax in the visible plain that revealed a 3.0 x 2.0 cm fat density. The heart presented normal volume and contractility.

SEX

Neutered male

ULTRASONOGRAPHIC FINDINGS

Normal heart.

Severe fat deposition throughout the chest.

AGE

6/6/17

INTERPRETATION OF THE FINDINGS & FURTHER RECOMMENDATIONS

WEIGHT

25.7 lbs

Primary insult complicated by excessive thoracic fat likely playing a role in this patient. Other causes of respiratory distress such as respiratory manifestation such as pain related disease or abdominal pathology should be considered.

INTERPRETED BY

Eric Lindquist, DMV
DABVP, Cert. IVUSS

HOSPITAL NAME

Chadwell AH

REFERRING VET

Dr. Gold

INVOICE

92587





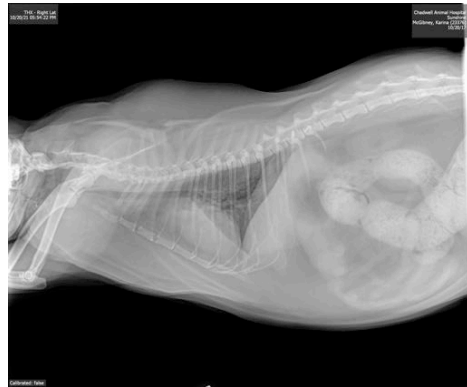

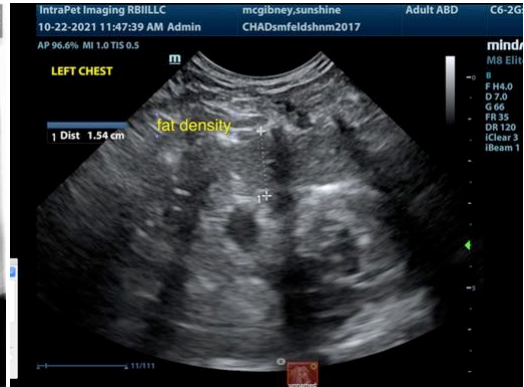

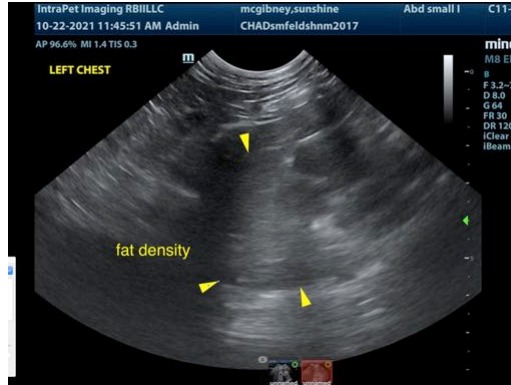

The information and recommendations provided are based on the images presented by the referring veterinarian. No evaluation can be communicated regarding pathology that was not visible in the image/video clips provided.

Thank you for this referral. If the clinical or image interpretation does not parallel your findings or if I can be of any further assistance please contact me.

Eric Lindquist, DMV, DABVP, Cert. IVUSS, CEO of SonoPath.com
Eric.Lindquist@SonoPath.com