



**PATIENT**

Morris Ploetner

**PRESENTING CLINICAL SIGNS**

History: FNA liver mass

**SPECIES**

Feline

**ULTRASONOGRAPHIC EXAMINATION**

Ultrasound-guided FNA was performed without complication.

**BREED**

Domestic Shorthair

**SEX**

Neutered male

**AGE**

16 years

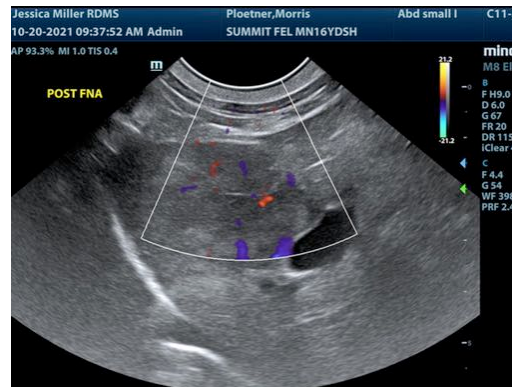

**WEIGHT**

9.7 lbs

The information and recommendations provided are based on the images presented by the referring veterinarian. No evaluation can be communicated regarding pathology that was not visible in the image/video clips provided.

**INTERPRETED BY**

Eric Lindquist, DMV  
DABVP, Cert. IVUSS

**Eric Lindquist**, DMV, DABVP, Cert. IVUSS, CEO of SonoPath.com  
info@SonoPath.com

**IMAGING PERFORMED BY**

Jessica Miller, RDMS

**HOSPITAL NAME**

Summit Dog and Cat

**REFERRING VET**

Dr. Levitian

**INVOICE**

92512

**DATE**

10/20/21