



PATIENT

Raven Bailey

SPECIES

Feline

BREED

Domestic Medium Hair

SEX

Neutered male

AGE

1 year

WEIGHT

11.1 lbs

INTERPRETED BY

Eric Lindquist, DMV
DABVP, Cert. IVUSS

IMAGING PERFORMED BY

Dr. Leal

HOSPITAL NAME

Blairstown AH

REFERRING VET

Dr. Zeliff

INVOICE

40168

DATE

10/19/22

PRESENTING CLINICAL SIGNS

History: Cat presented ADR. Was neutered at another hospital 5 days ago. Has been lethargic since that time. Bloodwork shows increased WBC (24K), PCV = 29%, rest Chem/CBC WNL. Temp - 103.7. Has been on clavamox and onsiar from other vet for 2 days. Ultrasound done for further diagnostics

ULTRASONOGRAPHIC EXAMINATION OF THE ABDOMEN

Urinary System

The **urinary bladder**, trigone, and pelvic urethra presented normal thicknesses and normal tone. The ureters were not visible which is normal. No uroliths or sediment were visualized and anechoic urine was present. No evidence of inflammatory or neoplastic changes was noted. Ureteral papillae were normal.

The **kidneys** were structurally normal; however, fluid filled viscus was noted and measured 4.0 cm. This was egg shaped and cranial to the urinary bladder with regional inflammation. Fluid extended to the caudal aspects of the kidneys and retroperitoneal space.

Adrenal Glands

Both **adrenal glands** were visualized and recognized as having normal shape, size, position and echogenicity for this breed. The phrenic vasculature, glandular echogenicity and detail were unremarkable. Capsule, cortex, and medullary definition were normal for this age patient. The left adrenal gland measured 0.4 cm. The right adrenal gland measured 0.4 cm.

Spleen

The **spleen** presented a smooth homogeneous parenchyma hyperechoic to liver and renal cortical parenchyma. The capsule was smooth without noticeable expansion or deviation from within the spleen or adjacent pathology. The splenic vasculature demonstrated normal volume without signs of congestion or thrombosis. No sonographic evidence of acute or chronic inflammatory, neoplastic, or infarctual changes was noted.

Liver

The **liver** images submitted revealed subjectively normal liver size, contour, and structure. Parenchymal echogenicity was naturally coarse and hypoechoic to the spleen. Vascular and biliary tracts were of normal volume with no evidence of congestion. The gallbladder presented acceptably thin walls with primarily anechoic content. The cystic and common bile ducts were normal. No pathological hepatic lymphadenopathy was evident. No overt structural evidence of inflammatory, infiltrative or regenerative pathology was evident.



PATIENT

Raven Bailey

SPECIES

Feline

BREED

Domestic Medium Hair

SEX

Neutered male

AGE

1 year

WEIGHT

11.1 lbs

INTERPRETED BY

Eric Lindquist, DMV
DABVP, Cert. IVUSS

IMAGING PERFORMED BY

Dr. Leal

HOSPITAL NAME

Blairstown AH

REFERRING VET

Dr. Zeliff

INVOICE

40168

DATE

10/19/22

Gastrointestinal

Examination of the **gastrointestinal tract** revealed a stomach and intestine free of stasis, of normal wall thickness, acceptable curvilinear mural detail, and peristaltic activity. Small and large intestine demonstrated normal luminal chyme and stool consistency respectively. No obstructive or overt infiltrative disease was noted. No associated abnormal lymphatic activity was noted.

Pancreas

The base and limbs of the **pancreas** were observed to be largely isoechoic to surrounding omental fat. Pancreatic duct and capsular contour were acceptably normal and parenchyma respected normal curvilinear patterns. No overt evidence of active inflammatory or neoplastic disease was noted.

ULTRASONOGRAPHIC FINDINGS

Fluid filled viscus with regional peritonitis in the caudal abdomen.

INTERPRETATION OF THE FINDINGS & FURTHER RECOMMENDATIONS

Assessment for hermaphroditism is recommended in this patient. Exploratory surgery is warranted with debridement of pathological tissue and abdominal lavage. Underlying abscessation may be an issue. Ultrasound-guided FNA or drainage of the fluid with cytopsin and FIP titers can also be considered. Coagulopathy should also be considered.





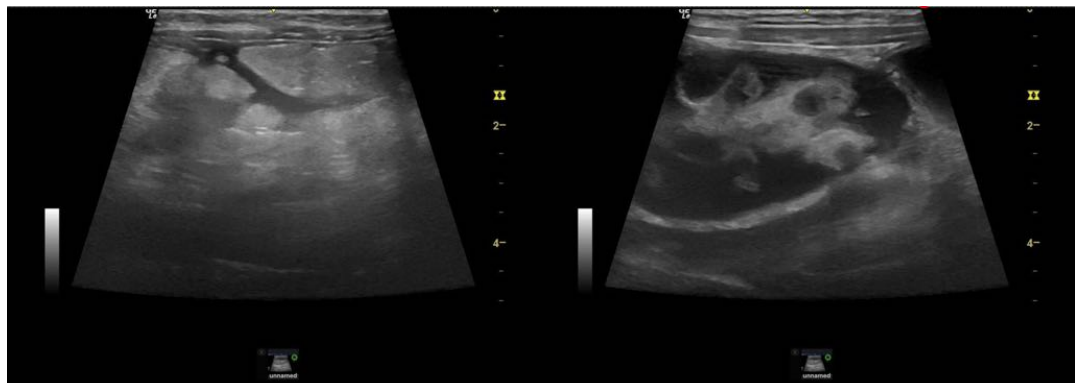

PATIENT

Raven Bailey

SPECIES

Feline

BREED

Domestic Medium Hair

SEX

Neutered male

AGE

1 year

WEIGHT

11.1 lbs

INTERPRETED BY

Eric Lindquist, DMV
DABVP, Cert. IVUS

IMAGING PERFORMED BY

Dr. Leal

HOSPITAL NAME

Blairstown AH

REFERRING VET

Dr. Zeliff

INVOICE

40168

DATE

10/19/22





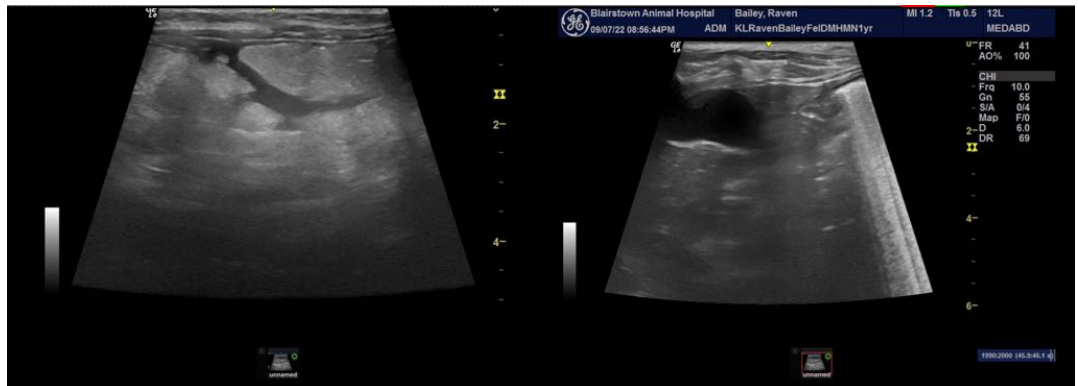

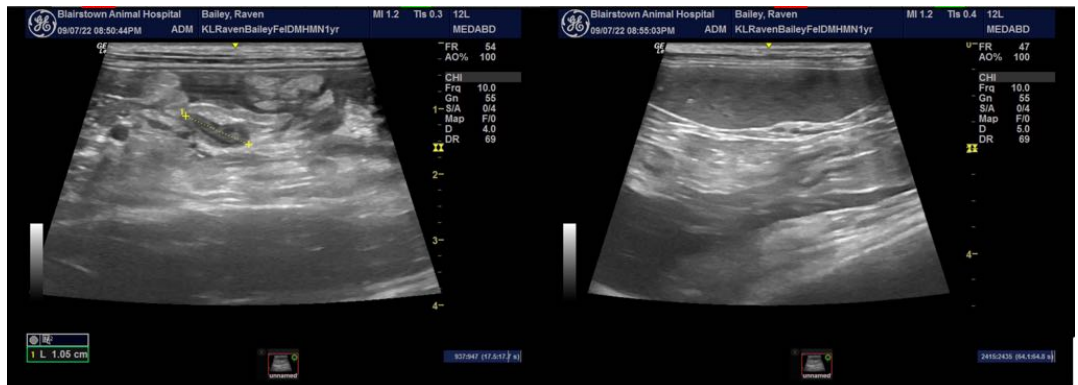

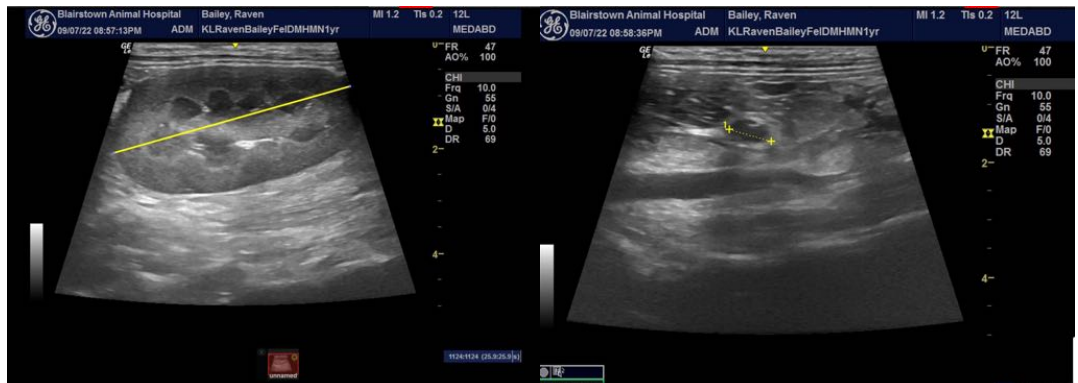

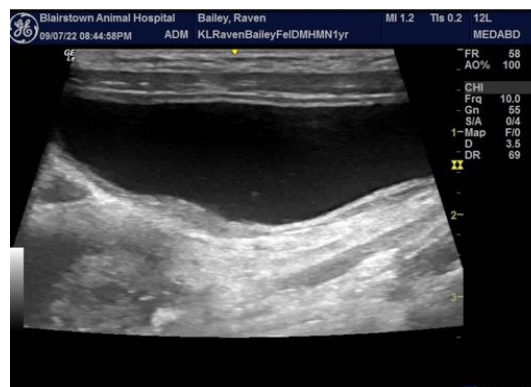

PATIENT

Raven Bailey

SPECIES

Feline

The information and recommendations provided are based on the images presented by the referring veterinarian/sonographer. No evaluation can be communicated regarding pathology that was not visible in the image/video clips provided.

BREED

Domestic Medium Hair

Thank you for this referral. If the clinical or image interpretation does not parallel your findings or if I can be of any further assistance please contact me.

SEX

Neutered male

Eric Lindquist, DMV, DABVP, Cert. IVUSS, CEO of SonoPath.com
info@SonoPath.com

AGE

1 year

WEIGHT

11.1 lbs

INTERPRETED BY

Eric Lindquist, DMV
DABVP, Cert. IVUSS

**IMAGING
PERFORMED BY**

Dr. Leal

HOSPITAL NAME

Blairstown AH

REFERRING VET

Dr. Zeff

INVOICE

40168

DATE

10/19/22