



PATIENT

Yoshi Oliver

PRESENTING CLINICAL SIGNS

History: 1/6/2022: LOSS OF APPETITE STARTED ABOUT 5 DAYS AGO. O NOTICED P LOSING WEIGHT. P HAS NOT BEEN ACTING LIKE HIMSELF. O STATES P FELL FROM SISTERS ARMS AND MAY HAVE BEEN INJURED BUT NOT SURE.

SPECIES

Feline

Abnormal PE/Chem/CBC/UA Results:1/6/2022: Hydration: N Mentation: N EENT: N Oral Cavity: mm pale pink Lymph Nodes: N Skin: small amt flea dirt CV/Respiratory: mildly tachycardic, purring non-stop Abd/GI: feels empty Uro/Perineum: N Musculoskeletal: No pain on palpation of joints, spine, long bones Neurological: N CBC/Chem HCT 19.9 - r/o fleas, GI parasites, FELV Chem WNL FeLV/FIV - FeLV positive Radiographs taken showed Mild hepatomegaly - r/o metabolic, infiltrative disease including round cell neoplasia

BREED

DSH

SEX

Neutered Male

ULTRASONOGRAPHIC EXAMINATION OF THE ABDOMEN

Urinary System

The **urinary bladder**, trigone, and pelvic urethra presented normal thicknesses and normal tone. The ureters were not visible which is normal. No uroliths or sediment were visualized and anechoic urine was present. No evidence of inflammatory or neoplastic changes were noted. Ureteral papillae were normal.

AGE

9 Months

WEIGHT

5.75 Lbs.

The **kidneys** revealed normal size and structure, corticomedullary definition and ratio for this age. The cortices presented largely uniform texture with normal echogenic relationship to liver and spleen. Medullary structure differed distinctly from the cortex and no evidence of pelvic dilation was present. The capsules were acceptably uniform without significant irregularities. The left kidney measured 3.5 cm. The right kidney measured 3.2 cm.

INTERPRETED BY

Eric Lindquist, DMV
DABVP, Cert. IVUSS

Adrenal Glands

The regions of the **adrenal glands** revealed no evident pathology.

IMAGING PERFORMED BY

Rivera

Spleen

The **spleen** presented a smooth homogeneous parenchyma hyperechoic to liver and renal cortical parenchyma. The capsule was smooth without noticeable expansion or deviation from within the spleen or adjacent pathology. The splenic vasculature demonstrated normal volume without signs of congestion or thrombosis. No sonographic evidence of acute or chronic inflammatory, neoplastic, or infarctual changes were noted.

HOSPITAL NAME

DPC Veterinary H

Liver

The **liver** was mildly enlarged with slight coarse architecture. Hepatic vascularity appeared normal. The gallbladder and common bile duct were unremarkable.

REFERRING VET

Feldt

Gastrointestinal

INVOICE

13341

Some minor soft shadowing material was noted in the **pylorus**, nonobstructive, measuring approximately 1.5 cm. The material has a hair-type density. The small intestine and colon were unremarkable.

DATE

1/9/22

Pancreas



PATIENT

Yoshi Oliver

The base and limbs of the **pancreas** were observed to be largely isoechoic to surrounding omental fat. Pancreatic duct and capsular contour were acceptably normal and parenchyma respected normal curvilinear patterns. No overt evidence of active inflammatory or neoplastic disease was noted.

SPECIES

Feline

ULTRASONOGRAPHIC FINDINGS

- Minor hairball density in the stomach
- Non-specific hepatomegaly

BREED

DSH

INTERPRETATION OF THE FINDINGS & FURTHER RECOMMENDATIONS

If liver enzyme elevations are present, then FNA of the liver indicated. Given the anemia, CBC path review warranted as no evidence of hemorrhage or cause of anemia is present.

SEX

Neutered Male

AGE

9 Months

WEIGHT

5.75 Lbs.



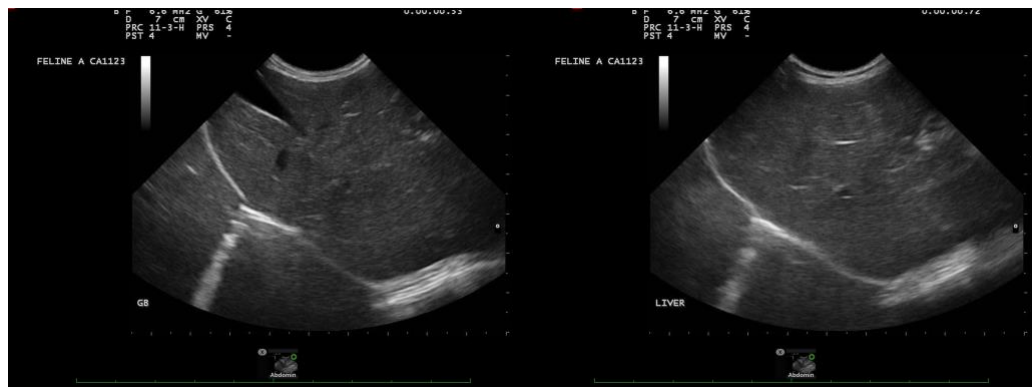

INTERPRETED BY

Eric Lindquist, DMV
DABVP, Cert. IVUSS

IMAGING PERFORMED BY

Rivera

HOSPITAL NAME

DPC Veterinary H



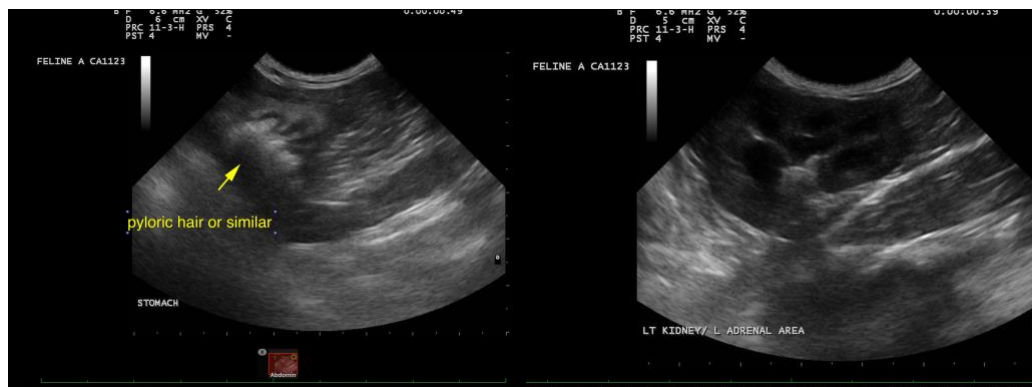

REFERRING VET

Feldt

The information and recommendations provided are based on the images presented by the referring veterinarian. No evaluation can be communicated regarding pathology that was not visible in the image/video clips provided.

Thank you for this referral. If the clinical or image interpretation does not parallel your findings or if I can be of any further assistance please contact me.

INVOICE

13341

Eric Lindquist, DMV, DABVP, Cert. IVUSS, CEO of SonoPath.com
info@SonoPath.com

DATE

1/9/22