



**PATIENT**

Pepe Lallement

**SPECIES**

Feline

**BREED**

Turkish Van

**SEX**

Neutered male

**AGE**

9 years

**WEIGHT**

16.2 lbs

**INTERPRETED BY**

Eric Lindquist, DMV  
DABVP, Cert. IVUSS

**IMAGING PERFORMED BY**

Susan Lincoski

**HOSPITAL NAME**

University Drive VH

**REFERRING VET**

Dr. Lincoski

**INVOICE**

70972

**DATE**

1/27/26

**PRESENTING CLINICAL SIGNS**

Follow-up scan. Pepe has been taking Felcycin -CA1 and Clopidogrel. He is doing very well. Bloodwork pending.

**ULTRASONOGRAPHIC EXAMINATION OF THE HEART**

The echocardiogram in this patient demonstrated volume overload of the left and right atria with mitral and tricuspid insufficiency. There was no pericardial effusion noted. Mild left ventricular hypertrophy was noted with adequate contractility.

FELINE CARDIAC PARAMETERS	BODY WEIGHT	HR (BPM)	IVSd (cm)	LVIDd (cm)	LWVd (cm)	FS (%)	EF (%)
NORMAL PARAMETER	-----	150-240	0.3-0.6	1.0-2.1	0.25-0.6	35-67	80-100
PATIENT	16.2 lbs	200	0.9	1.5	0.9	26	55
FELINE CARDIAC PARAMETERS	LA/AO (M-mode)	LA/AO HEART BASE (Sisson)	LAD LA MAX 4 Chamber		LVOT VEL. (m/s)	RVOT VEL. (m/s)	IVRT (m/)
NORMAL PARAMETER	<1.5	1.6	0.7-1.7		<1.6	<1.3	40-60
PATIENT	>2.4		2.5			0.8	NM
Adapted from June Boon, Veterinary Echocardiography, 1998 Sisson D et al. JVIM 1991; 5: 232, Jacobs et al. Am J Vet Res 1985; 46:1705							

**ULTRASONOGRAPHIC FINDINGS**

Hypertrophic cardiomyopathy with left atrial enlargement, progressed from the prior sonogram.

**INTERPRETATION OF THE FINDINGS & FURTHER RECOMMENDATIONS**

I recommend adding ace inhibitor to the protocol at 0.5 mg/kg s.i.d., Atenolol therapy at 6.25-12.5 mg s.i.d. to b.i.d. to reach target resting heart rate <14480. A recheck echocardiogram is recommended a month after initiating therapy.



**PATIENT**

Pepe Lallement

**SPECIES**

Feline

**BREED**

Turkish Van

**SEX**

Neutered male

**AGE**

9 years

**WEIGHT**

16.2 lbs

**INTERPRETED BY**

Eric Lindquist, DMV  
DABVP, Cert. IVUSS

**IMAGING  
PERFORMED BY**

Susan Lincoski

**HOSPITAL NAME**

University Drive VH

**REFERRING VET**

Dr. Lincoski

**INVOICE**

70972

**DATE**

1/27/26





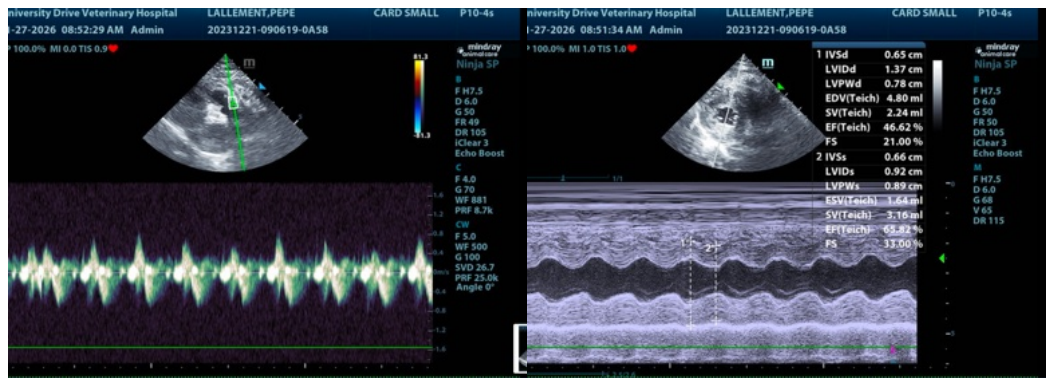

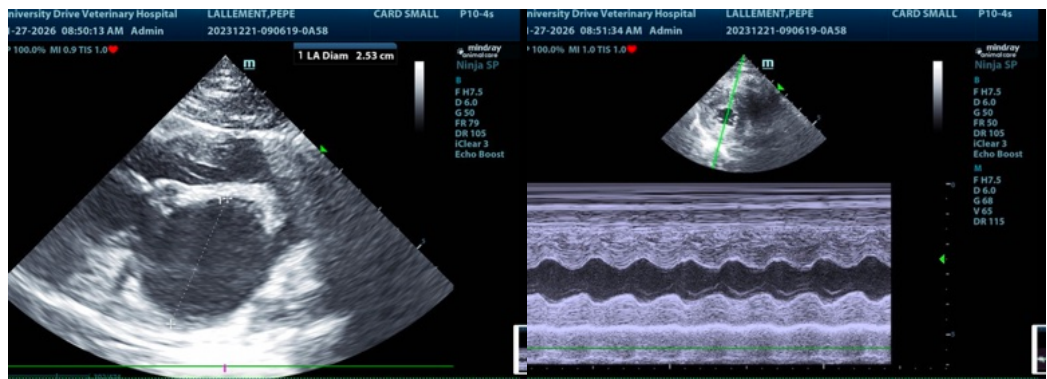

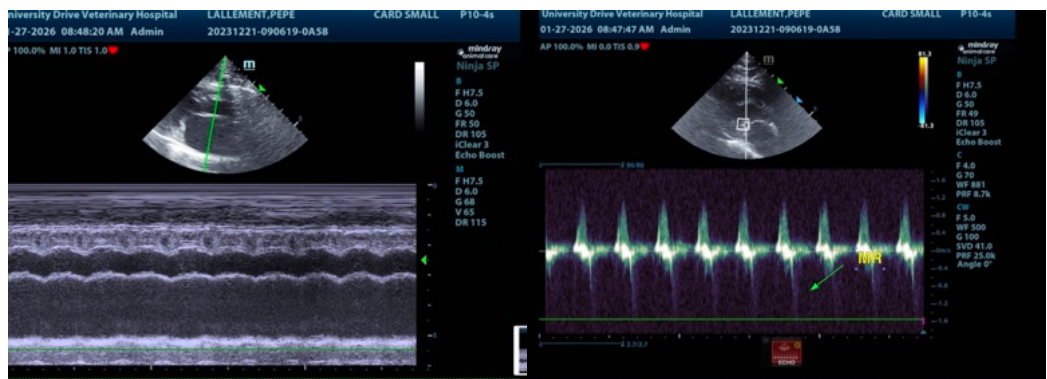

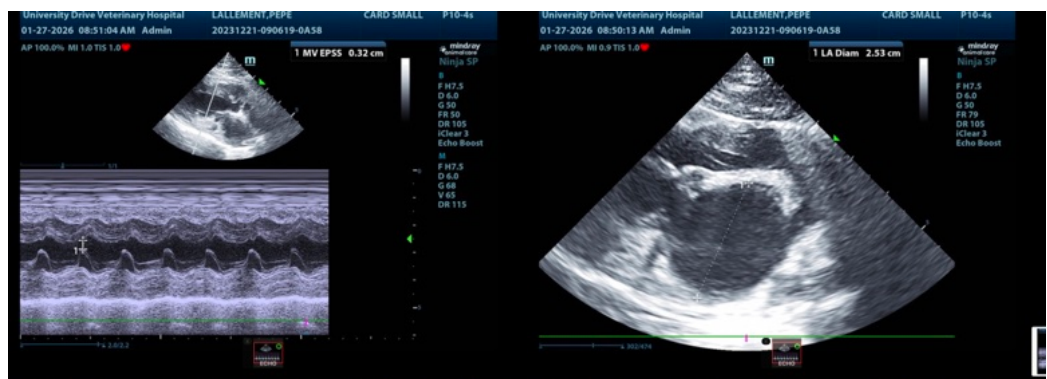

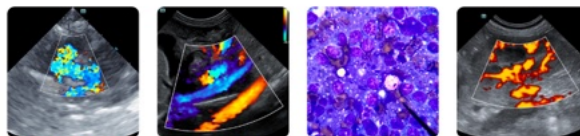

## PATIENT

Pepe Lallement

## SPECIES

Feline

## BREED

Turkish Van

## SEX

Neutered male

## AGE

9 years

## WEIGHT

16.2 lbs

## INTERPRETED BY

Eric Lindquist, DMV  
DABVP, Cert. IVUSS

## IMAGING PERFORMED BY

Susan Lincoski

## HOSPITAL NAME

University Drive VH

## REFERRING VET

Dr. Lincoski

## INVOICE

70972

## DATE

1/27/26



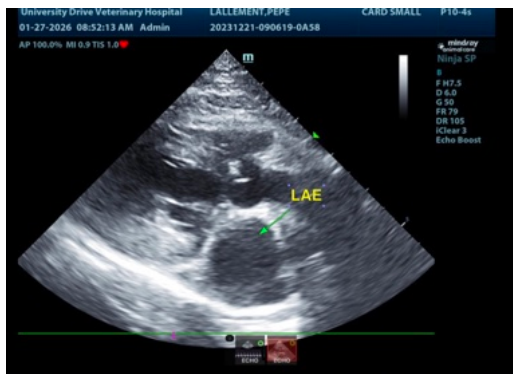

The information and recommendations provided are based on the images presented by the referring veterinarian/sonographer. No evaluation can be communicated regarding pathology that was not visible in the image/video clips provided.

Thank you for this referral. If the clinical or image interpretation does not parallel your findings or if I can be of any further assistance please contact me.

Eric Lindquist, DMV, DABVP (CFM), Cert. IVUSS, CEO of SonoPath.com

[info@SonoPath.com](mailto:info@SonoPath.com)