



## PATIENT

Cooper Martin

## SPECIES

Canine

## BREED

Golden Retriever

## SEX

Neutered male

## AGE

8 years

## WEIGHT

96 lbs

## INTERPRETED BY

Eric Lindquist, DMV  
DABVP, Cert. IVUS

## IMAGING PERFORMED BY

Julia Bakker, DVM

## HOSPITAL NAME

Orange Blossom  
Veterinary Imaging

## REFERRING VET

Dr. Garner

## INVOICE

70349

## DATE

1/20/26

## PRESENTING CLINICAL SIGNS

- Hypercalcemia screening

## ULTRASONOGRAPHIC EXAMINATION OF THE THYROID

The left and right thyroid lobes were imaged in this patient. There was no evidence of gross pathology and no evidence of parathyroid tumors. Salivary glands, vasculature, trachea and larynx all appeared unremarkable.

## ULTRASONOGRAPHIC FINDINGS

Normal thyroid lobes, no evidence of pathology.

## INTERPRETATION OF THE FINDINGS & FURTHER RECOMMENDATIONS

Cranial mediastinal imaging is warranted as well as spinal radiographs to assess for potential cranial mediastinal lymph node pathology or lytic spinal lesions. Anal gland palpation and imaging would also be appropriate.





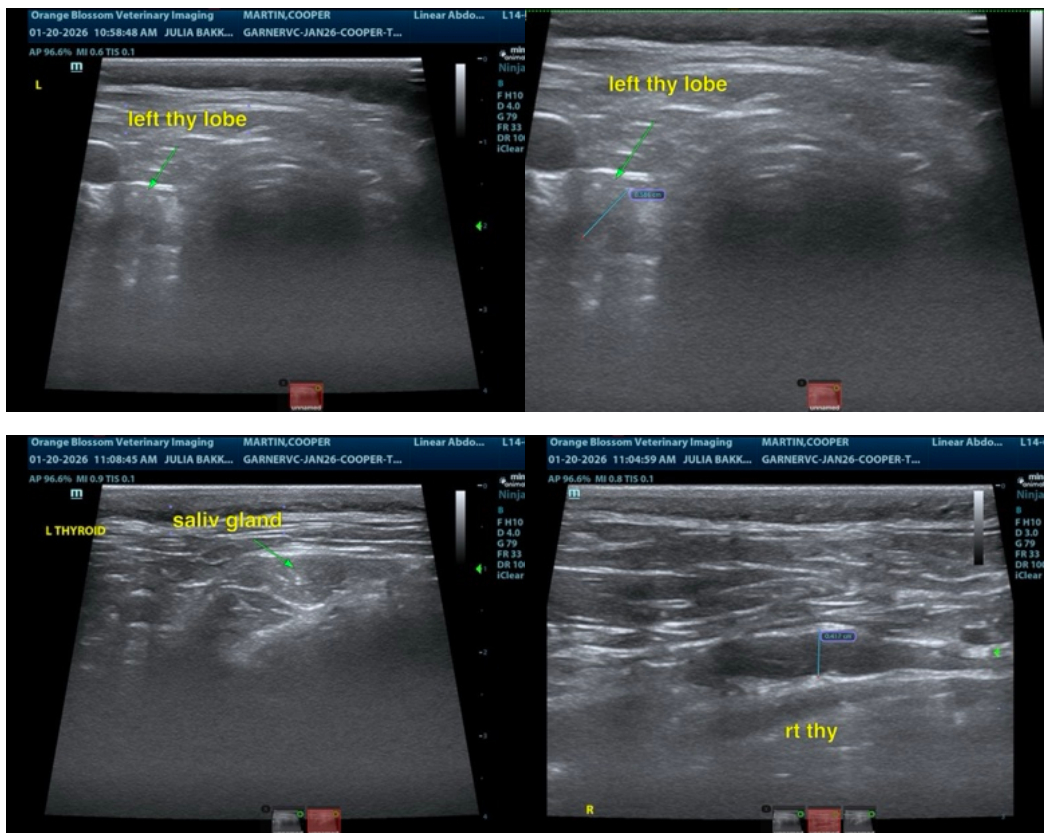

## PATIENT

Cooper Martin

## SPECIES

Canine

## BREED

Golden Retriever

## SEX

Neutered male

## AGE

8 years

## WEIGHT

96 lbs

## INTERPRETED BY

Eric Lindquist, DMV  
DABVP, Cert. IVUSS

## IMAGING PERFORMED BY

Julia Bakker, DVM

## HOSPITAL NAME

Orange Blossom  
Veterinary Imaging

## REFERRING VET

Dr. Garner

## INVOICE

70349

## DATE

1/20/26

The information and recommendations provided are based on the images presented by the referring veterinarian/sonographer. No evaluation can be communicated regarding pathology that was not visible in the image/video clips provided.

Thank you for this referral. If the clinical or image interpretation does not parallel your findings or if I can be of any further assistance please contact me.

Eric Lindquist, DMV, DABVP (CFM), Cert. IVUSS, CEO of SonoPath.com

[info@SonoPath.com](mailto:info@SonoPath.com)