



PATIENT	PRESENTING CLINICAL SIGNS
Frankenstein Torres	History: (Mild anemia, abnormal PPL) and pet condition and muscle wasting, FIV (+) Current meds: Prednisolone drops
SPECIES	Abnormal PE/Chem/CBC/UA Results: Diag - WNL/FPL- Abnormal/CBC-HCT 30, WBCs 3.0, RBC 6.02/ T4 -3.1
Feline	
BREED	ULTRASONOGRAPHIC EXAMINATION OF THE ABDOMEN
DLH	Urinary System
SEX	The urinary bladder , trigone, and pelvic urethra presented normal thicknesses and normal tone. The ureters were not visible which is normal. No uroliths or sediment were visualized, and anechoic urine was present. No evidence of inflammatory or neoplastic changes were noted. Ureteral papillae were normal.
Neutered Male	
AGE	The kidneys revealed normal size and structure, corticomedullary definition and ratio for this age. The cortices presented largely uniform texture with normal echogenic relationship to liver and spleen. Medullary structure differed distinctly from the cortex and no evidence of pelvic dilation was present. The capsules were acceptably uniform without significant irregularities. The right kidney measured 4.57 cm. The left kidney measured 4.06 cm.
4 Years	
WEIGHT	Adrenal Glands
N/A	The regions of the adrenal glands revealed no evidence of pathology.
INTERPRETED BY	Spleen
Eric Lindquist, DMV DABVP, Cert. IVUSS	Severe splenomegaly was noted. The spleen measured 2.38 cm. Scalloping contour and granular appearance were noted.
IMAGING PERFORMED BY	Liver
Val Shumskaya	The liver was uniform. The gallbladder and common bile duct were unremarkable. No evidence of passive congestion/hepatic vein dilation.
HOSPITAL NAME	Gastrointestinal
Animal Paradise Hospital	Examination of the gastrointestinal tract revealed a stomach and intestine free of stasis, of normal wall thickness, acceptable curvilinear mural detail, and peristaltic activity. Small and large intestine demonstrated normal luminal chyme and stool consistency respectively. No obstructive or overt infiltrative disease was noted. No associated abnormal lymphatic activity was noted.
REFERRING VET	Pancreas
Dr. Elshafie	The base and limbs of the pancreas were observed to be largely isoechoic to surrounding omental fat. Pancreatic duct and capsular contour were acceptably normal and parenchyma respected normal curvilinear patterns. No overt evidence of active inflammatory or neoplastic disease was noted. The left limb measured 0.68 cm.
INVOICE	Free Abdomen
20662	
DATE	The abdomen revealed a large amount of echogenic free fluid. Enhanced echogenic mesentery was noted throughout the abdomen.
1/20/23	



PATIENT

Frankenstein Torres

ULTRASONOGRAPHIC FINDINGS

- Splenomegaly with free fluid, suspect mastocytosis, lymphomatosis or similar
- Enhanced mesentery throughout the abdomen

SPECIES

Feline

INTERPRETATION OF THE FINDINGS & FURTHER RECOMMENDATIONS

Prognosis is guarded depending upon splenic FNA results and abdominocentesis and cytospin. Direct exploratory surgery could also be considered with expectations of splenectomy and inspection for any cause of hemorrhage, if frank blood is noted in abdominocentesis.

BREED

DLH

SEX

Neutered Male

AGE

4 Years

WEIGHT

N/A

INTERPRETED BY

Eric Lindquist, DMV
DABVP, Cert. IVUSS

IMAGING PERFORMED BY

Val Shumskaya

HOSPITAL NAME

Animal Paradise
Hospital

REFERRING VET

Dr. Elshafie



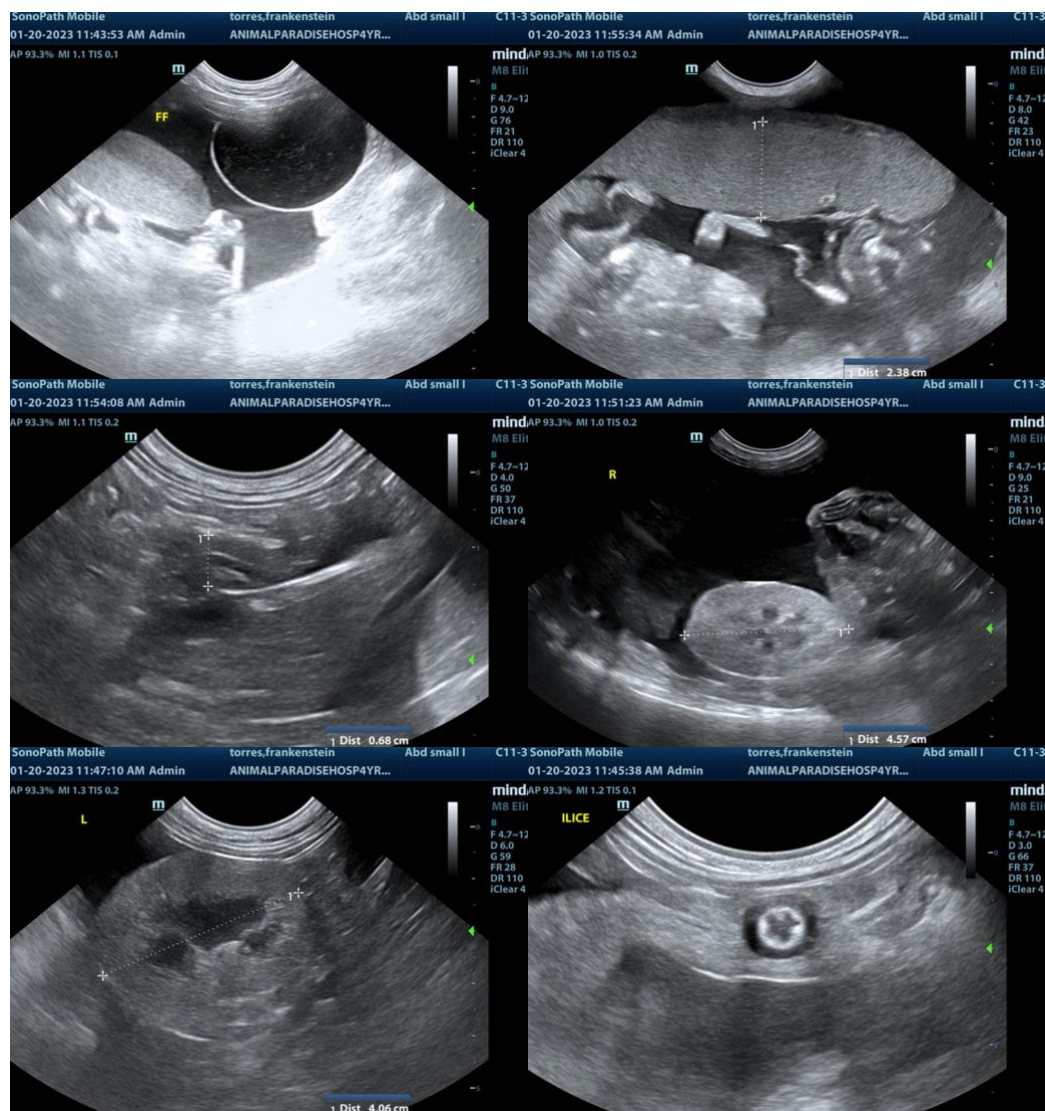

INVOICE

20662

DATE

1/20/23



PATIENT

Frankenstein Torres

SPECIES

Feline

BREED

DLH

SEX

Neutered Male

AGE

4 Years

WEIGHT

N/A

INTERPRETED BY

Eric Lindquist, DMV
DABVP, Cert. IVUSS

**IMAGING
PERFORMED BY**

Val Shumskaya

HOSPITAL NAME

Animal Paradise
Hospital

REFERRING VET

Dr. Elshafie

INVOICE

20662

DATE

1/20/23



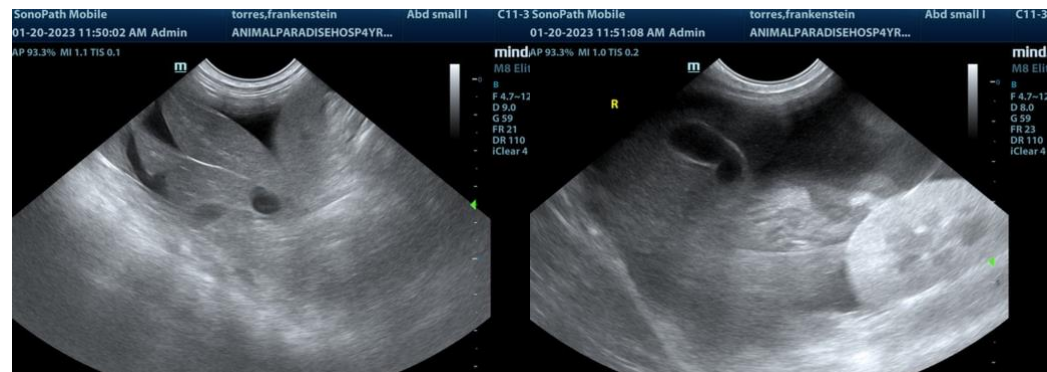

The information and recommendations provided are based on the images presented by the referring veterinarian. No evaluation can be communicated regarding pathology that was not visible in the image/video clips provided.

Thank you for this referral. If the clinical or image interpretation does not parallel your findings or if I can be of any further assistance please contact me.

Eric Lindquist, DMV, DABVP, Cert. IVUSS, CEO of SonoPath.com
info@SonoPath.com