
PATIENT

Romeo Flores

SPECIES

Canine

BREED

Great Dane

SEX

Intact Male

AGE

4 Years 4 Months

WEIGHT

Not Provided

INTERPRETED BY

Eric Lindquist, DMV, DABVP (CFM), Cert. IVUSS

IMAGING PERFORMED BY

Rebecca Hamilton

HOSPITAL NAME

Sova Animal Hospital

REFERRING VET

Dr. Dodson

INVOICE

72947

DATE

1/2/26

PRESENTING CLINICAL SIGNS

New HM noted on PE 12/11/25 2/6 Left systolic. Intact male, otherwise asymptomatic. Meds: Sentinel

ULTRASONOGRAPHIC EXAMINATION OF THE HEART

CANINE CARDIAC PARAMETERS	MR VMAX (m/s)	TR VMAX (m/s)	LA/AO (M-Mode)	LA/AO (Heart Base; Swe)	FS (%)	EF (%)	EPSS (cm)
NORMAL PARAMETER	4.5-5.5	<2.7	1.3	Up to 1.6	28-40	40-100	<0.6
PATIENT	--	--	1.0	1.4	32	61	0.5
CANINE CARDIAC PARAMETERS	**HR** (BPM)	**AV VMAX** (m/s)	**PV MAX** (m/s)	**BODY WEIGHT** (kg)	**LAD** LA MAX 4 Chamber	**LVIDd** Avg; 2D and m-mode short axis (cm)	**LVIDs** Avg; 2D and m-mode short axis (cm)
NORMAL PARAMETER	50-100	0.7-1.7	0.7-1.6				
PATIENT	118	1.8	1.1	NP	4.6	5.1	--

E-wave velocity = 0.7

Cardiac Presentation

The echocardiogram in this patient demonstrated normal **left atrial** size based on 3 separate methods of LA evaluation. The cranial and caudal **mitral** valve leaflets presented normal linear structure, extension in systole, and union in diastole with normal kinesis. The **left ventricle** presented thicknesses with linear contour and was not dilated nor restricted. The **myocardium** presented normal echogenicity without subjective evidence of significant fibrotic or ischemic disease. **Contractility** of the ventricular walls was adequate and in normal range for this patient evidenced by the fractional shortening measurement and subjective evaluation of the different regions of the myocardium. The **left ventricular outflow** tract demonstrated normal laminar flow and subjective structural integrity. The **right atrium** and auricle revealed normal size, structure and content. No evidence of masses was noted. Trivial **tricuspid** insufficiency noted, not clinically significant. The **right ventricle** was of normal size (1/3 diameter of LV), chordae structure, myocardial echogenicity and thickness. **Pulmonary outflow** tract assessment revealed normal valve structure, laminar flow, and diameter (approx.1:1 pa/ao ratio). No visible **pericardial** or free pleura fluid was noted. The cranial **mediastinum and pericardial and extra-cardiac regions** were free of masses in the visible window.

ULTRASONOGRAPHIC FINDINGS

- Structurally unremarkable heart.
- Trivial tricuspid insufficiency yet no evidence of hemodynamically significant turbulence.

PATIENT

Romeo Flores

SPECIES

Canine

BREED

Great Dane

SEX

Intact Male

AGE

4 Years 4 Months

WEIGHT

Not Provided

INTERPRETED BY

Eric Lindquist, DMV, DABVP (CFM), Cert. IVUSS

IMAGING PERFORMED BY

Rebecca Hamilton

HOSPITAL NAME

Sova Animal Hospital

REFERRING VET

Dr. Dodson

INVOICE

72947

DATE

1/2/26

INTERPRETATION OF THE FINDINGS & FURTHER RECOMMENDATIONS

Note that the left ventricular outflow tract velocity is at the upper limits of normal. Periodic ejection flow murmur may occur at this velocity, yet no evidence of significant disease. No contraindication to anesthetic procedure.

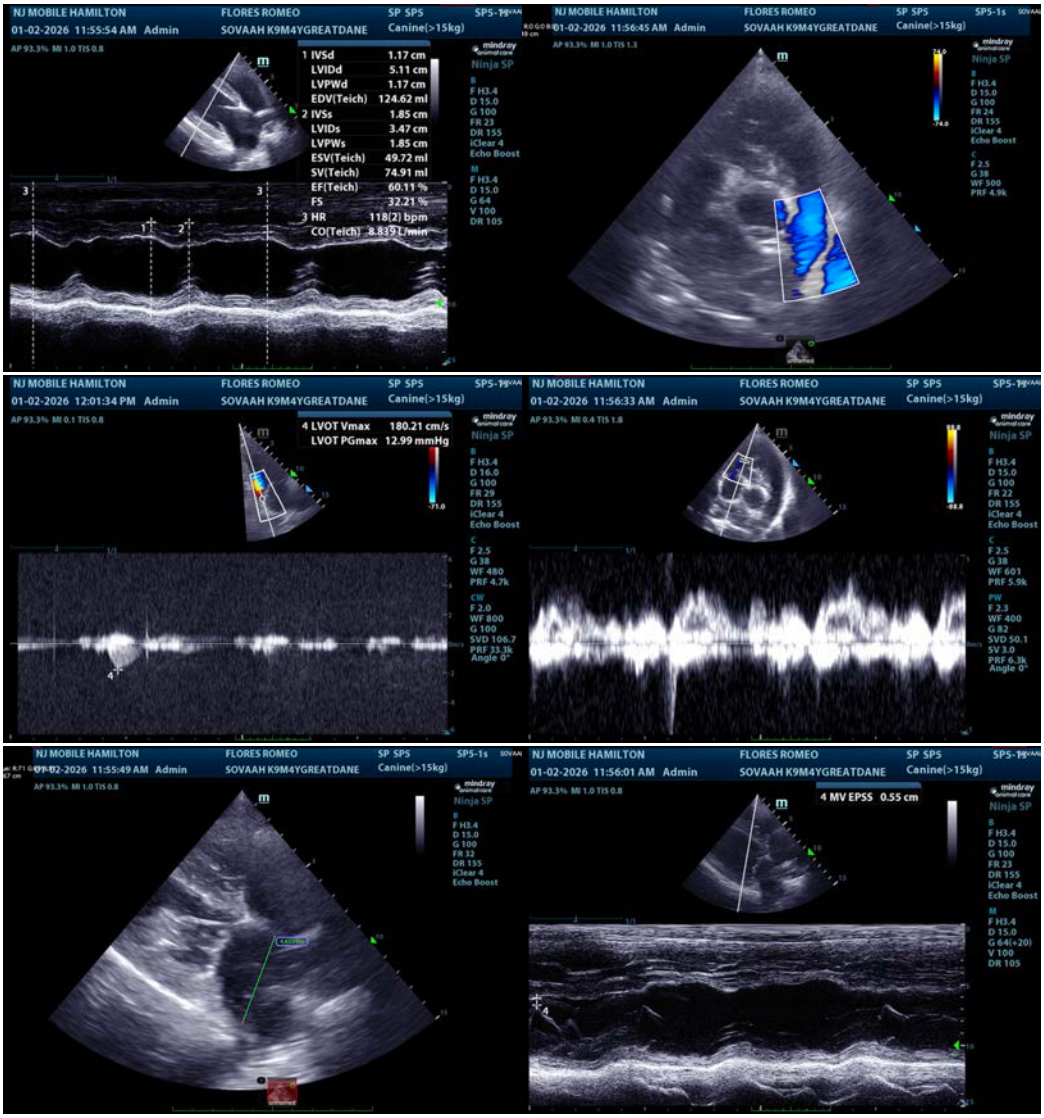

PATIENT

Romeo Flores

SPECIES

Canine

BREED

Great Dane

SEX

Intact Male

AGE

4 Years 4 Months

WEIGHT

Not Provided

INTERPRETED BY

Eric Lindquist, DMV, DABVP (CFM), Cert. IVUSS

IMAGING PERFORMED BY

Rebecca Hamilton

HOSPITAL NAME

Sova Animal Hospital

REFERRING VET

Dr. Dodson

INVOICE

72947

DATE

1/2/26

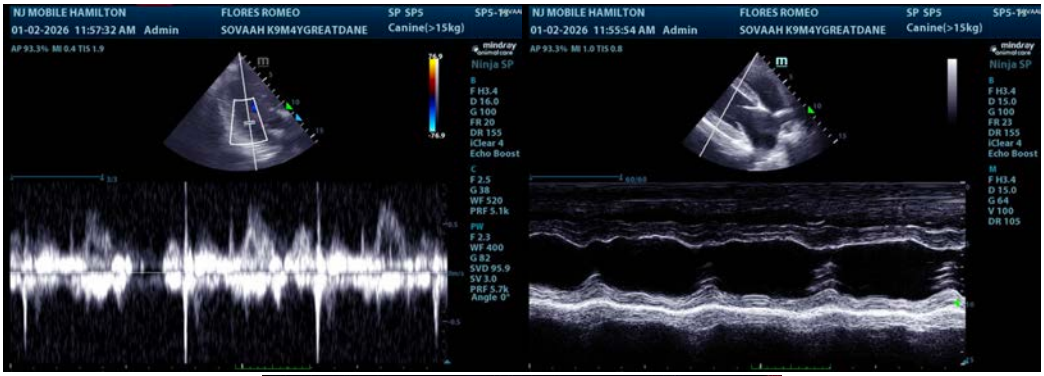

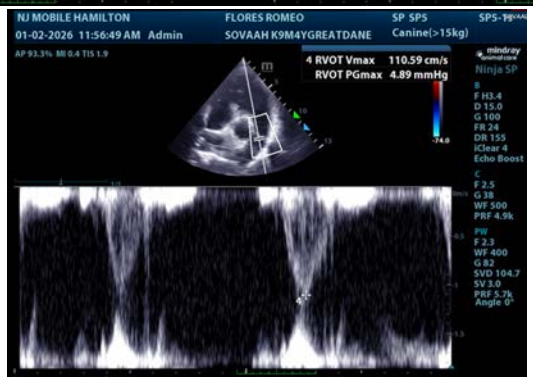

The information and recommendations provided are based on the images presented by the referring veterinarian/sonographer. No evaluation can be communicated regarding pathology that was not visible in the image/video clips provided.

Thank you for this referral. If the clinical or image interpretation does not parallel your findings or if I can be of any further assistance please contact me.

Eric Lindquist, DMV, DABVP(CFM), Cert. IVUSS,
CEO, Owner, Founder -- SonoPath.com
info@SonoPath.com