



PATIENT

Bella Andrade

PRESENTING CLINICAL SIGNS

Dog is pregnant, owner noticed some clear d/c.

SPECIES

Canine

LIMITED ULTRASONOGRAPHIC EXAMINATION

4 still images and 5 videos submitted.

BREED

Frenchie

The **urinary bladder**, trigone, and pelvic urethra presented normal thicknesses and normal tone. The ureters were not visible which is normal. No uroliths or sediment were visualized and anechoic urine was present. No evidence of inflammatory or neoplastic changes were noted. Ureteral papillae were normal.

SEX

Female

The **kidneys** revealed normal size and structure, corticomedullary definition and ratio for this age. The cortices presented largely uniform texture with normal echogenic relationship to liver and spleen. Medullary structure differed distinctly from the cortex and no evidence of pelvic dilation was present. The capsules were acceptably uniform without significant irregularities. The left kidney measured 3.55 cm. The right kidney measured 4.96 cm.

AGE

1 Year

Viable pregnancy was evident. No obvious evidence of pathology.

ULTRASONOGRAPHIC FINDINGS

- Viable pregnancy

WEIGHT

22 Pounds

INTERPRETATION OF THE FINDINGS & FURTHER RECOMMENDATIONS

The pregnancy is advanced, likely between 50-55 days, yet views were limited.

INTERPRETED BY

Eric Lindquist, DMV



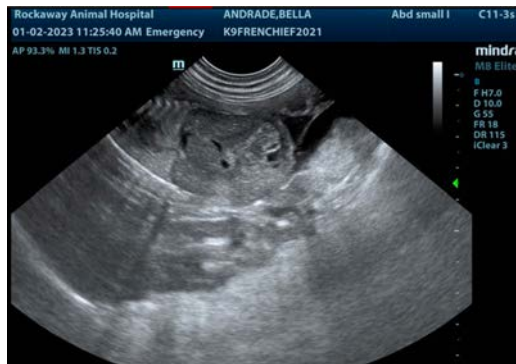

DABVP, Cert. IVUSS

IMAGING PERFORMED BY

Jenn

HOSPITAL NAME

Rockaway AH

The information and recommendations provided are based on the images presented by the referring veterinarian/sonographer. No evaluation can be communicated regarding pathology that was not visible in the image/video clips provided.

REFERRING VET

Dr. Maniar

Thank you for this referral. If the clinical or image interpretation does not parallel your findings or if I can be of any further assistance please contact me.

INVOICE

43853

Eric Lindquist, DMV, DABVP, Cert. IVUSS, CEO of SonoPath.com

info@SonoPath.com

DATE

1/2/23