



**PATIENT**

Kiera Brewer

**SPECIES**

Feline

**BREED**

Ragdoll

**SEX**

Spayed female

**AGE**

15 years

**WEIGHT**

16.9 lbs

**INTERPRETED BY**

Eric Lindquist, DMV  
DABVP, Cert. IVUSS

**IMAGING PERFORMED BY**

Dr. Bogosian

**HOSPITAL NAME**

Animal Emergency Hospital  
Hospital Volusia

**REFERRING VET**

Dr. Bogosian

**INVOICE**

42185

**DATE**

1/17/23

**PRESENTING CLINICAL SIGNS**

History: P referred for ultrasound to check for cancer; not eating or drinking for a few days; history of CKD for 3 years; no vomiting or diarrhea; Liver abnormal and large on rads ALT 181, Creat 2.6, BUN 52

**ULTRASONOGRAPHIC EXAMINATION OF THE ABDOMEN**

The liver in this patient presented multi-focal macronodular changes throughout the liver with mass effects. The largest of which measured 4.0 cm. Slight areas of cavitation and free fluid were noted. Irregular contour was noted to the liver. The gallbladder was not visualized.

**ULTRASONOGRAPHIC FINDINGS**

Diffuse hepatic neoplasia.

**INTERPRETATION OF THE FINDINGS & FURTHER RECOMMENDATIONS**

Full abdominal sonogram is recommended.





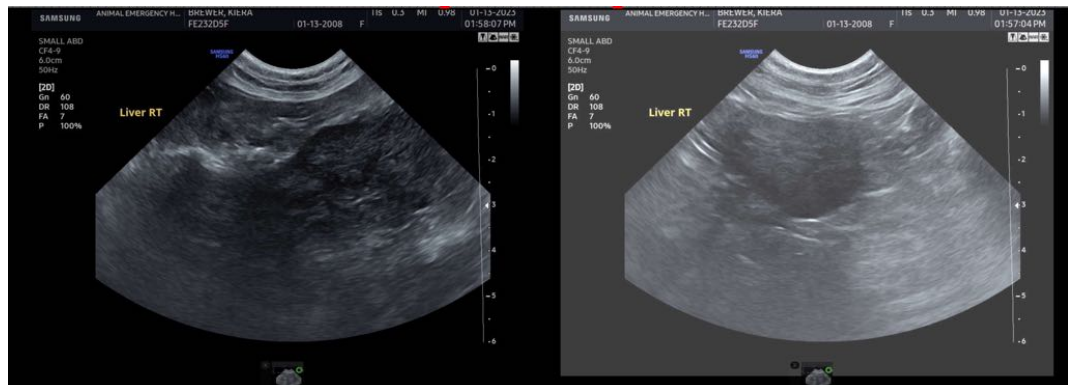

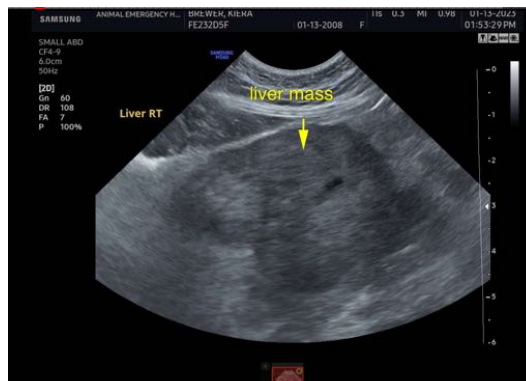

**PATIENT**

Kiera Brewer

The information and recommendations provided are based on the images presented by the referring veterinarian/sonographer. No evaluation can be communicated regarding pathology that was not visible in the image/video clips provided.

**SPECIES**

Feline

Thank you for this referral. If the clinical or image interpretation does not parallel your findings or if I can be of any further assistance please contact me.

**BREED**

Ragdoll

**Eric Lindquist**, DMV, DABVP, Cert. IVUSS, CEO of SonoPath.com  
info@SonoPath.com

**SEX**

Spayed female

**AGE**

15 years

**WEIGHT**

16.9 lbs

**INTERPRETED BY**

Eric Lindquist, DMV  
DABVP, Cert. IVUSS

**IMAGING  
PERFORMED BY**

Dr. Bogosian

**HOSPITAL NAME**

Animal Emergency  
Hospital Volusia

**REFERRING VET**

Dr. Bogosian

**INVOICE**

42185

**DATE**

1/17/23