

PATIENT

Franklin Steinhoff

SPECIES

Feline

BREED

DSH

SEX

Neutered Male

AGE

8

WEIGHT

12.2 pounds

INTERPRETED BY

Eric Lindquist, DMV,
DABVP(CFM), Cert.
IVUSS

IMAGING PERFORMED BY

Dr. Emily Gillette DVM

HOSPITAL NAME

Gillette Veterinary
Services LLC

REFERRING VET

Dr. Emily Gillette DVM

INVOICE

13172

DATE

01/14/26

PRESENTING CLINICAL SIGNS

Routine abdominal scan. Patient had stomatitis surgery last month, did very well. No current concerns.

CBC/Chem/UA - WNL

ULTRASONOGRAPHIC EXAMINATION OF THE ABDOMEN

Urinary System

The **urinary bladder**, trigone, and pelvic urethra presented normal thicknesses and normal tone. The ureters were not visible which is normal. No uroliths or sediment were visualized, and anechoic urine was present. No evidence of inflammatory or neoplastic changes were noted. Ureteral papillae were normal.

The **kidneys** revealed normal size and structure, corticomedullary definition and ratio for this age. The cortices presented largely uniform texture with normal echogenic relationship to liver and spleen. Medullary structure differed distinctly from the cortex and no evidence of pelvic dilation was present. The capsules were acceptably uniform without significant irregularities. The left kidney measured 3.5 cm in length. The right kidney measured 3.5 cm in length.

Adrenal Glands

Both **adrenal glands** were visualized and recognized as having normal shape, size, position and echogenicity for this breed. The phrenic vasculature, glandular echogenicity and detail were unremarkable. Capsule, cortex, and medullary definition were normal for this age patient. The left adrenal gland measured 0.40 cm width. The right adrenal gland measured 0.40 cm width.

Spleen

The **spleen** presented a smooth homogeneous parenchyma hyperechoic to liver and renal cortical parenchyma. The capsule was smooth without noticeable expansion or deviation from within the spleen or adjacent pathology. The splenic vasculature demonstrated normal volume without signs of congestion or thrombosis. No sonographic evidence of acute or chronic inflammatory, neoplastic, or infarctual changes were noted.

Liver

The **liver** presented with diffusely hyperechoic falciform fat consistent with hepatic lipidosis. If liver enzyme elevations are not an issue, it's likely coalescent or subclinical. The gallbladder and common bile duct were unremarkable.

Gastrointestinal

Examination of the **gastrointestinal tract** revealed a stomach and intestine of normal wall thickness, acceptable curvilinear mural detail, and peristaltic activity. Small and large intestine demonstrated normal luminal chyme and stool consistency respectively. No obstructive or overt infiltrative disease was noted. No associated abnormal lymphatic activity was noted. Minor gastric stasis was noted.

Pancreas



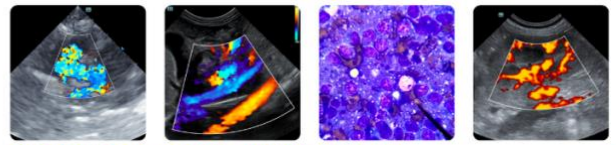

PATIENT

Franklin Steinhoff

SPECIES

Feline

BREED

DSH

SEX

Neutered Male

AGE

8

WEIGHT

12.2 pounds

INTERPRETED BY

Eric Lindquist, DMV,
DABVP(CFM), Cert.
IVUSS

IMAGING PERFORMED BY

Dr. Emily Gillette DVM

HOSPITAL NAME

Gillette Veterinary
Services LLC

REFERRING VET

Dr. Emily Gillette DVM

INVOICE

13172

DATE

01/14/26

The base and limbs of the **pancreas** were observed to be largely isoechoic to surrounding omental fat. Pancreatic duct and capsular contour were acceptably normal and parenchyma respected normal curvilinear patterns. No overt evidence of active inflammatory or neoplastic disease was noted.

ULTRASONOGRAPHIC FINDINGS

- Mild gastric stasis- idiopathic versus low-grade gastritis.
- Hepatic lipidosis pattern.

INTERPRETATION OF THE FINDINGS & FURTHER RECOMMENDATIONS

Monitoring of liver enzymes is indicated. No other evidence of pathology.





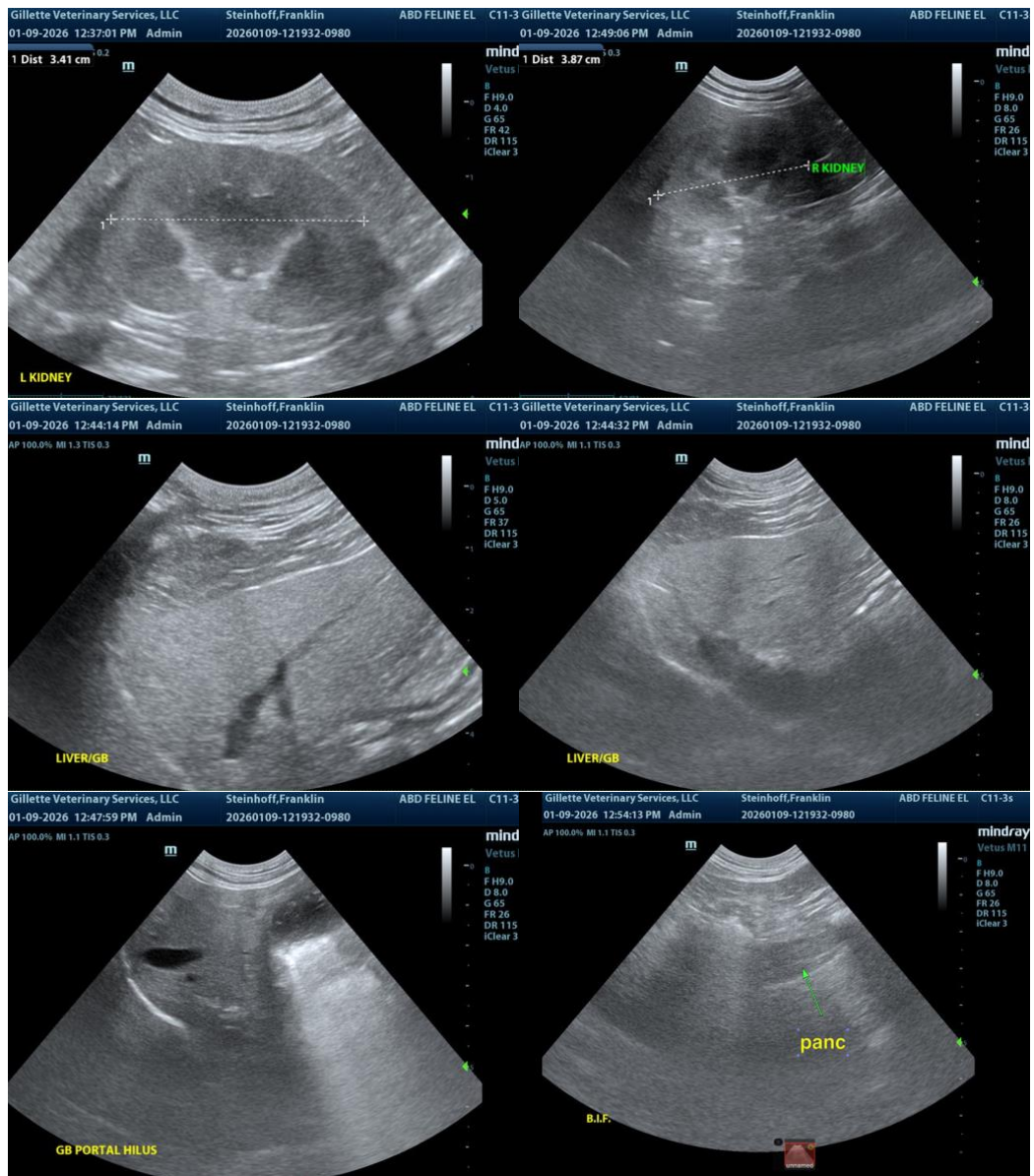

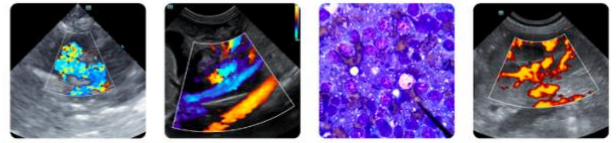

PATIENT

Franklin Steinhoff

SPECIES

Feline

BREED

DSH

SEX

Neutered Male

AGE

8

WEIGHT

12.2 pounds

INTERPRETED BY

Eric Lindquist, DMV,
DABVP(CFM), Cert.
IVUSS

IMAGING PERFORMED BY

Dr. Emily Gillette DVM

HOSPITAL NAME

Gillette Veterinary
Services LLC

REFERRING VET

Dr. Emily Gillette DVM

INVOICE

13172

DATE

01/14/26

The information and recommendations provided are based on the images presented by the referring veterinarian/sonographer. No evaluation can be communicated regarding pathology that was not visible in the image/video clips provided.

Thank you for this referral. If the clinical or image interpretation does not parallel your findings or if I can be of any further assistance, please contact me.

Eric Lindquist, DMV, DABVP(CFM), Cert. IVUSS,

CEO, Owner, Founder -- SonoPath.com

info@SonoPath.com