



**PATIENT**

Addie Todd

**SPECIES**

Canine

**BREED**

Golden Retriever

**SEX**

Female

**AGE**

4 years

**WEIGHT**

27 kg

**INTERPRETED BY**

Eric Lindquist, DMV  
DABVP, Cert. IVUSS

**IMAGING PERFORMED BY**

Dr. Ward

**HOSPITAL NAME**

Kenora VC

**REFERRING VET**

Dr. Ward

**INVOICE**

42069

**DATE**

1/11/23

**PRESENTING CLINICAL SIGNS**

History: FOLLOW UP TO PREV ABDOMINAL SCAN (INVOICE 4259, JAN 5 2023): 2nd attempt to visualize ovaries after normal abdominal scan submitted on jan 5. Healthy intact female, has yet to experience heat cycle. All bloodwork has been WNL.

**ULTRASONOGRAPHIC EXAMINATION OF THE OVARIES**

The left ovary was uniform and measured 1.5 cm. Adjacent uterine horn was unremarkable. The right ovary was also 1.5cm with no evidence of pathology.

**ULTRASONOGRAPHIC FINDINGS**

Normal ovaries.

**INTERPRETATION OF THE FINDINGS & FURTHER RECOMMENDATIONS**

There was no evidence of pathology.

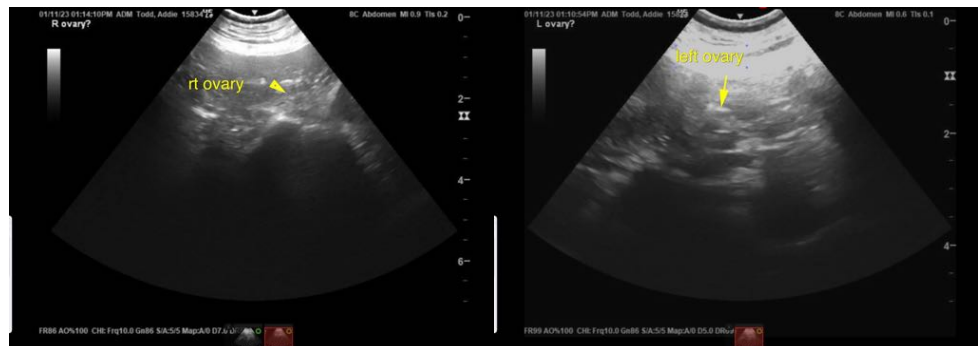

The information and recommendations provided are based on the images presented by the referring veterinarian/sonographer. No evaluation can be communicated regarding pathology that was not visible in the image/video clips provided.

Thank you for this referral. If the clinical or image interpretation does not parallel your findings or if I can be of any further assistance please contact me.

**Eric Lindquist**, DMV, DABVP, Cert. IVUSS, CEO of SonoPath.com  
info@SonoPath.com