SonoPath
Clinical Sonography & Telecytology
EDUCATIONAL TELECONSULTATION SERVICES™

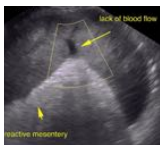
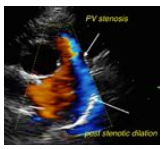
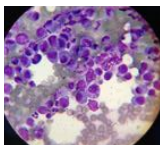
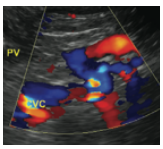

SonoPath.com
1-800-838-4268 info@sonopath.com

PATIENT
Garfield Martz

SPECIES
Feline

BREED
Domestic Longhair

SEX
Neutered male

AGE
10 years

WEIGHT
7 lbs

INTERPRETED BY
Dr Brittany Sinclair, BVSc(hons), DACVECC

IMAGING PERFORMED BY
Adrienne Ligenza

HOSPITAL NAME
Rush Veterinary Urgent Care

REFERRING VET
Dr. Urban

INVOICE
47950

DATE
6/26/23

PRESENTING CLINICAL SIGNS

History: examined on 6/15/23 for lethargy, not E/D, vomiting, weight loss, BW revealed hyperthyroid, slight liver enzyme elevations - started Methimazole - owner reports slightly more active but still not interested in food, no vomiting

ULTRASONOGRAPHIC EXAMINATION OF THE ABDOMEN

Urinary System

The urinary bladder, trigone, and visible pelvic urethra were of normal thickness. The ureters were not visible which is normal. There was normal wall layering with no masses, uroliths or abnormal thickening visualized. Urine was anechoic. No evidence of inflammatory or neoplastic changes were noted.

The kidneys have a smooth capsule and with hazing of corticomedullary definition to the point of inability to determine cortical/medullary ratio. No evidence of pelvic dilation was present. The left kidney measured 3.93 cm and the right kidney measured 4.45 cm.

Adrenal Glands

Both adrenal glands were visualized and recognized as having normal shape, size, position and echogenicity for this breed. The phrenic vasculature, glandular echogenicity and detail were unremarkable. Capsule, cortex, and medullary definition were normal for this age patient. The left adrenal gland measured 0.99 cm in length and 0.41 cm at the cranial pole and 0.34 cm at the caudal pole. The right adrenal gland measured 1.27 cm in length 0.4 cm at the cranial pole and 0.43 cm at the caudal pole.

Spleen

The spleen was normal with a smooth homogeneous parenchyma hyperechoic to liver and renal cortical parenchyma and smooth capsule, with normal splenic vasculature with no signs of congestion or thrombosis. No sonographic evidence of acute or chronic inflammatory, neoplastic, or infarct changes were noted.

Liver

The liver is subjectively normal in size with normal contours and structure. There is appropriate echogenicity and echotexture. No overt structural evidence of inflammatory, infiltrative or regenerative pathology is evident. Vascular and biliary tracts are of normal volume with no evidence of congestion. No pathological hepatic lymphadenopathy observed. Gallbladder is moderately distended with normal wall thickness and anechoic contents. Common bile duct is non-distended and tapers normally

Gastrointestinal

The stomach contains minimal luminal contents. It measures at a normal thickness of with some variability due to the presence of rugal folds. The distinction of the gastric wall layers is adequate and there is no impression of reduced peristaltic activity. No masses or focal lesions were observed.

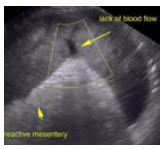

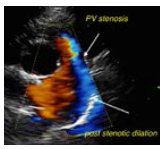

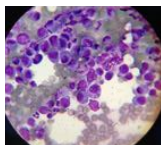
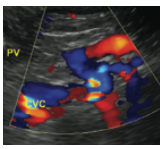

SonoPath.com
1-800-838-4268 info@sonopath.com

PATIENT
Garfield Martz

SPECIES
Feline

BREED
Domestic Longhair

SEX
Neutered male

AGE
10 years

WEIGHT
7 lbs

INTERPRETED BY
Dr Brittany Sinclair, BVSc(hons), DACVECC

IMAGING PERFORMED BY
Adrienne Ligenza

HOSPITAL NAME
Rush Veterinary Urgent Care

REFERRING VET
Dr. Urban

INVOICE
47950

DATE
6/26/23

The visualized areas of duodenum, jejunum and ileum have a relatively uniform diameter with minimal fluid distension. Wall thickness is normal. Bowel loops follow a curvilinear path with distinct wall layering maintaining the typical 1:3 muscularis:mucosa layer ratio. There were no focal lesions consistent with obstruction or a mass effect observed.

Sections of colon are visualized with formed fecal material and gas shadowing distally. There is no observed focal or generalized colon wall thickening or loss of layering.

Pancreas

The base and limbs of the pancreas were observed to be largely isoechoic to surrounding omental fat. Pancreatic duct and capsular contour and parenchyma were normal. No overt evidence of active inflammatory or neoplastic disease was noted.

Lymph Nodes

No clinically significant lymphadenopathy or abnormalities noted.

Free Abdomen

No masses or free fluid were noted.

ULTRASONOGRAPHIC FINDINGS

Primary Findings

1. Normal GI tract
2. Normal pancreas
3. Normal liver
4. Mild degenerative renal changes

INTERPRETATION OF THE FINDINGS & FURTHER RECOMMENDATIONS

There is no ultrasonographically evident cause of reported GI signs in this abdominal study. Pancreas and GI tract are within normal limits. Inappetence may be secondary to continued uncontrolled hyperthyroidism, though this is an uncommon clinical presentation. Elevated liver enzymes are common with uncontrolled hyperthyroidism. Consideration for dietary indiscretion, food sensitivity/allergy or mild inflammatory bowel disease is reasonable. While not sonographically evident, pancreatitis cannot be completely ruled out. Empiric treatment for GI signs including anti-nausea, appetite stimulant and fluid support as clinically indicated is warranted. A diet trial with hydrolyzed protein or select protein diet could be considered if food sensitivity is suspected clinically. If signs are persistent or recurrent, additional diagnostics to be considered include GI panel (TLI/PLI/cobalamin/folate), fecal pathogen panel, thyroid testing, bile acid profile, and thoracic radiographs to rule out occult neoplasia, cardiac disease and esophageal disease as potential causes. Ultimately GI biopsy may be required for more definitive diagnosis if the patient is not responsive to medical treatment.

Renal changes are likely age related degeneration. Continue to correlate clinical significance with semi-annual blood work/urinalysis findings and clinical signs.

SonoPath
Clinical Sonography & Telecytology
EDUCATIONAL TELECONSULTATION SERVICES™

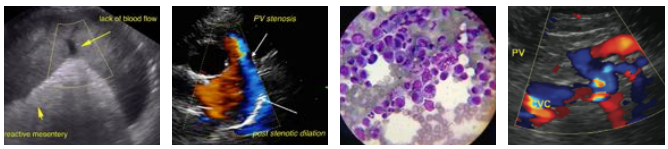

SonoPath.com
1-800-838-4268 info@sonopath.com

PATIENT

Garfield Martz

SPECIES

Feline

BREED

Domestic Longhair

SEX

Neutered male

AGE

10 years

WEIGHT

7 lbs

INTERPRETED BY

Dr Brittany Sinclair, BVSc(hons), DACVECC

IMAGING PERFORMED BY

Adrienne Ligenza

HOSPITAL NAME

Rush Veterinary Urgent Care

REFERRING VET

Dr. Urban

INVOICE

47950

DATE

6/26/23

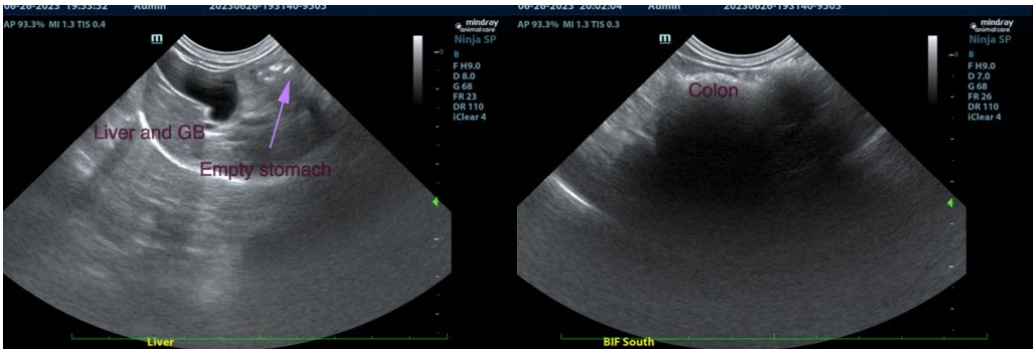

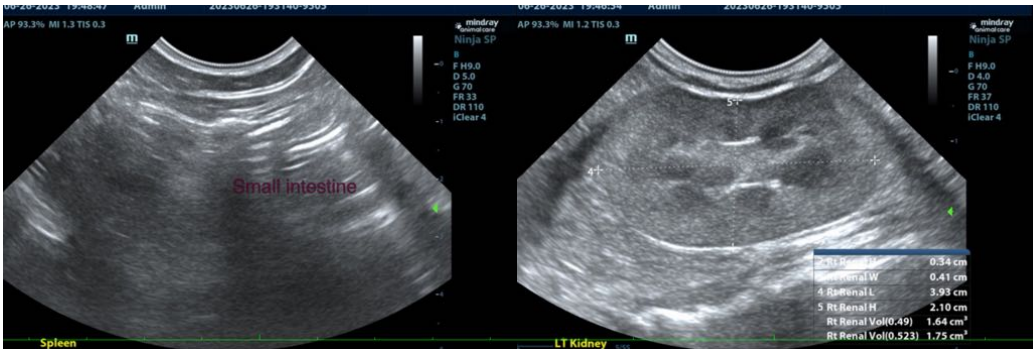

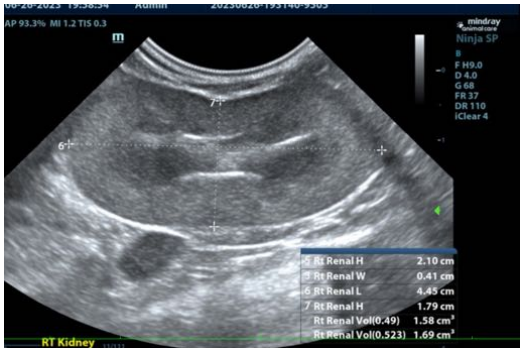

The information and recommendations provided are based on the images presented by the referring veterinarian/sonographer. No evaluation can be communicated regarding pathology that was not visible in the image/video clips provided.

Thank you for this referral. If the clinical or image interpretation does not parallel your findings or if I can be of any further assistance please contact me.

Dr Brittany Sinclair, BVSc(hons), DACVECC
info@SonoPath.com