



PATIENT

Lana Forster

SPECIES

Feline

BREED

DSH

SEX

Spayed Female

AGE

7 Years

WEIGHT

8 lbs

INTERPRETED BY

Dr Brittany Sinclair,
BVSc(hons),
DACVECC

IMAGING PERFORMED BY

Central Jersey Animal
Hospital

HOSPITAL NAME

Central Jersey Animal
Hospital

REFERRING VET

Dr. Samuel Gabriel

INVOICE

72746

DATE

2/5/26

PRESENTING CLINICAL SIGNS

Lethargic not herself for 2 days. Hx of pancreatitis and possible ibd from last year

Abnormal PE/Chem/CBC/UA Results: cbc,chem,t4(3 weeks ago) wnl temp 102.8 f dehydration 7 percent

ULTRASONOGRAPHIC EXAMINATION OF THE ABDOMEN

Urinary System

The urinary bladder, trigone, and visible pelvic urethra were of normal thickness. The ureters were not visible which is normal. There was normal wall layering with no masses, uroliths or abnormal thickening visualized. Urine was anechoic. No evidence of inflammatory or neoplastic changes were noted.

The kidneys were both normal size and structure, with smooth capsule and normal corticomedullary definition and ratio. Medullary structure differed distinctly from that of the cortex. No evidence of pelvic dilation was present. The left kidney is measured and visualized at slightly obliques angles, likely underestimating true length. Left kidney measures 2.95 cm. Right kidney measures 2.55 cm.

Adrenal Glands

The adrenal glands are not visualized.

Spleen

The spleen is enlarged and hypoechoic with a slightly irregular capsule. The parenchyma is diffusely abnormal with multifocal variably sized cystic nodular structures throughout. A perisplenic lymph node is prominent.

Liver

The liver is subjectively normal in size with normal contours and structure. There is age appropriate echogenicity and echotexture. No overt structural evidence of inflammatory, infiltrative or regenerative pathology is evident. Vascular and biliary tracts are of normal volume with no evidence of congestion.

Gall bladder is moderately distended with normal wall thickness and anechoic contents. Common bile duct is non-distended and tapers normally.

Gastrointestinal

The stomach contains a small amount of ingesta. It measures at a normal thickness of with some variability due to the presence of rugal folds. The distinction of the gastric wall layers is adequate. No masses or focal lesions were observed.

The visualized areas of duodenum, jejunum and ileum have a relatively uniform diameter with minimal fluid distension. Wall thickness is normal. Bowel loops follow a curvilinear path with distinct wall layering maintaining the typical 1:3 muscularis:mucosa layer ratio. There were no focal lesions consistent with obstruction or a mass effect observed.

The ileocecal junction was visualized and exhibited normal intact wall layering and is subjectively of normal thickness. Sections of colon are visualized with formed fecal material and gas shadowing distally. There is no observed focal or generalized colon wall thickening or loss of layering.



PATIENT

Pancreas

Lana Forster

The visible pancreas was observed to be largely isoechoic to surrounding omental fat.

SPECIES

Free Abdomen

Feline

A prominent perisplenic lymph node is noted. No free fluid noted.

BREED

ULTRASONOGRAPHIC FINDINGS

DSH

- Splenomegaly with irregular, micronodular echotexture.

SEX

INTERPRETATION OF THE FINDINGS & FURTHER RECOMMENDATIONS

Spayed Female

The splenic changes are significant and are concerning for infiltrative disease, with mast cell or lymphoma being top differentials. Splenic FNA is recommended to further define. No other cause of lethargy is apparent on the abdominal ultrasound.

AGE

7 Years

WEIGHT

8 lbs

INTERPRETED BY

Dr Brittany Sinclair,
BVSc(hons),
DACVECC

IMAGING PERFORMED BY

Central Jersey Animal
Hospital

HOSPITAL NAME

Central Jersey Animal
Hospital

REFERRING VET

Dr. Samuel Gabriel

INVOICE

72746

DATE

2/5/26





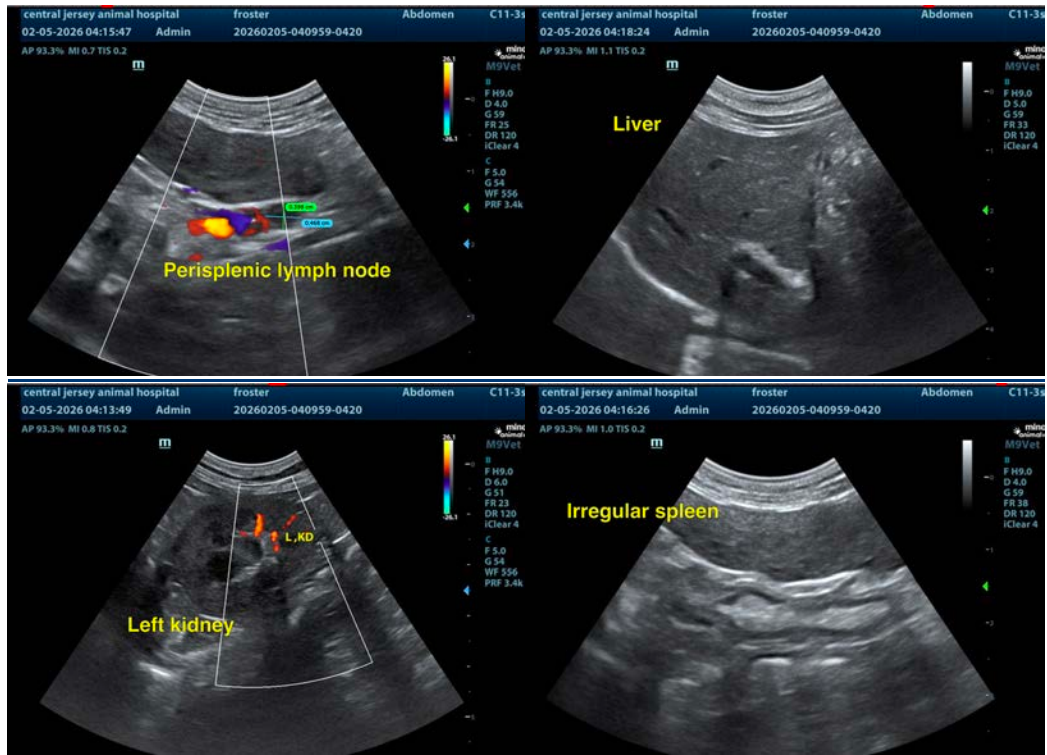

PATIENT

Lana Forster

SPECIES

Feline

BREED

DSH

SEX

Spayed Female

AGE

7 Years

WEIGHT

8 lbs

INTERPRETED BY

Dr Brittany Sinclair,
BVSc(hons),
DACVECC

IMAGING PERFORMED BY

Central Jersey Animal
Hospital

HOSPITAL NAME

Central Jersey Animal
Hospital

REFERRING VET

Dr. Samuel Gabriel

INVOICE

72746

DATE

2/5/26



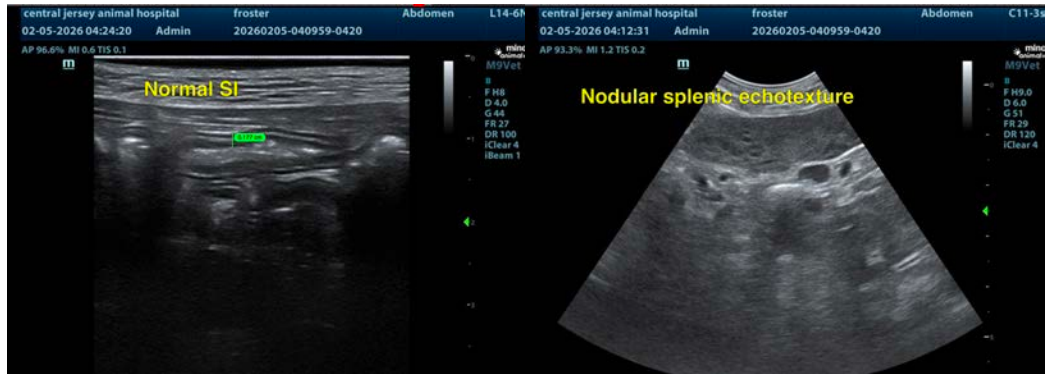

The information and recommendations provided are based on the images presented by the referring veterinarian/sonographer. No evaluation can be communicated regarding pathology that was not visible in the image/video clips provided.

Thank you for this referral. If the clinical or image interpretation does not parallel your findings or if I can be of any further assistance please contact me.

Dr Brittany Sinclair, BVSc(hons), DACVECC

info@SonoPath.com