



## PATIENT

Piper Rossman

## SPECIES

Feline

## BREED

Tonkinese

## SEX

Spayed Female

## AGE

12 Months

## WEIGHT

6.3 Pounds

## INTERPRETED BY

Beth Johnson, DVM  
DACVIM

## IMAGING PERFORMED BY

Loetitia Saint-Jacques, RVT

## HOSPITAL NAME

Mtn. View AH

## REFERRING VET

Dr. Sarah Kalivoda

## INVOICE

17540

## DATE

9/30/22

## PRESENTING CLINICAL SIGNS

History: sedated - ~intermittent chronic vomiting, abdominal pain p. is "runty" compared to sibling, has lost some weight~ Relevant Medical History and Physical Exam findings: ~ vomiting doesn't appear to be associated with any event on exam p. abdomen palp. painful~ 0.4 lbs weight loss LABS 9/26/2022 cbc/chem wnl ua uprot neg, quiet sediment, usg >1.050~ fpl normal Current medications responds to sc fluids, cerenia, bland diet p. will not eat i/d

## ULTRASONOGRAPHIC EXAMINATION OF THE ABDOMEN

### Urinary System

Urinary bladder is adequately distended with anechoic contents. No masses, inflammatory changes, echogenic sediment or cystoliths are observed. The urinary bladder, trigone and visible pelvic urethra are normal in thickness with a smooth mucosal surface.

Left kidney is normal in size (2.88 cm), shape and echogenicity. It has smooth peripheral margination. There is a normal 1:3 cortex to medulla ratio with appropriate corticomedullary distinction. There is no evidence of pyelectasia, mineral or infarcts observed.

Right kidney is normal in size (2.84 cm), shape and echogenicity. It has smooth peripheral margination. There is a normal 1:3 cortex to medulla ratio with appropriate corticomedullary distinction. There is no evidence of pyelectasia, mineral or infarcts observed.

### Adrenal Glands

Left adrenal gland is normal in size (0.28 cm), shape and overall architecture, echogenicity and echotexture. Visible surrounding vasculature appears normal.

Right adrenal gland is normal in size (0.33 cm), shape and overall architecture, echogenicity and echotexture. Visible surrounding vasculature appears normal.

### Spleen

Spleen is subjectively normal in size with a normal smooth capsular contour. Parenchyma is appropriately finely textured and homogenous with normal echogenicity relative to surrounding tissue (hyperechoic to liver). No focal nodules or masses are observed. Splenic vasculature appears normal.

### Liver

Liver is subjectively normal in size with normal smooth curvilinear peripheral contour. Parenchyma is appropriately hypoechoic to the spleen in echogenicity and appropriately mildly coarse and homogenous in echotexture. No focal lesions are observed. Visible vasculature and biliary tree appear normal without distension or congestion.

Gallbladder is non-distended in size. The wall is smooth without visible thickening. Luminal contents are primarily anechoic. There is no evidence of cystic or common bile duct dilation.

### Gastrointestinal

The visible stomach wall is normal in thickness and layering. The lumen of the stomach is empty with no evidence of obstruction, foreign material or infiltrative disease. Pyloric outflow tract appears patent.



## PATIENT

Piper Rossman

The visible small intestine demonstrates areas of thick muscularis layer relative to mucosa (disruption of the normal 1:3 muscularis:mucosa ratio). Small intestinal submucosa is slightly irregular, thick and hyperechoic, without evident loss of layering appreciated. The lumen of the small intestine is empty with no evidence of obstruction or foreign material.

## SPECIES

Feline

The visible colon is normal in wall thickness and layering. Contents are consistent with normal formed feces and gas.

## BREED

**Pancreas**

Tonkinese

Pancreas is prominent (enlarged) in size, hypoechoic to surrounding tissue and has a mildly irregular undulating contour. Parenchyma is coarse with mixed echogenic remodeling noted. Pancreatic duct dilation is noted.

## SEX

Spayed Female

**Free Abdomen**

There is no free fluid. Mild mesenteric and pancreaticoduodenal, as well as medial iliac lymphadenopathy noted.

## AGE

12 Months

## ULTRASONOGRAPHIC FINDINGS

- Inflammatory bowel disease (IBD) pattern – Thick muscularis has been reported with infiltrative bowel disease including both benign inflammatory disease as well as infiltrative neoplasia such as lymphoma. No aggressive lymphadenopathy, loss of layering, etc. is noted to make lymphoma more probable, but lymphoma cannot be definitively ruled out without tissue sampling.

## WEIGHT

6.3 Pounds

## INTERPRETED BY

Beth Johnson, DVM  
DACVIM

- Chronic active pancreatitis
- Diffuse lymphadenopathy, likely normal patient variant given the young age. Otherwise, reactive lymph nodes suspected. Infiltrative neoplasia can't be ruled out but is considered less likely.

## IMAGING PERFORMED BY

Loetitia Saint-Jacques, RVT

## HOSPITAL NAME

Mtn. View AH

## INTERPRETATION OF THE FINDINGS & FURTHER RECOMMENDATIONS

A gastrointestinal malabsorption panel (including cobalamin, folate, TLI and PLI) to Texas A&M GI Laboratory is recommended for further evaluation of GI and pancreatic function.

Ideally, biopsies of the GI tract, being sure to include ileum if possible, are recommended to definitively diagnose and therefore manage the infiltrative bowel disease.

## REFERRING VET

Dr. Sarah Kalivoda

If biopsies cannot be obtained, empirical therapies could include diet change to a hydrolyzed protein diet, empirical deworming with a 5 day course of Panacur, cobalamin supplementation (unless cobalamin level is evaluated and supplementation is not warranted) and prednisolone (if not contraindicated based on patient contraindications, co-morbidities, etc.).

## INVOICE

17540

## DATE

9/30/22



**PATIENT**

Piper Rossman

**SPECIES**

Feline

**BREED**

Tonkinese

**SEX**

Spayed Female

**AGE**

12 Months

**WEIGHT**

6.3 Pounds

**INTERPRETED BY**

Beth Johnson, DVM  
DACVIM

**IMAGING PERFORMED BY**

Loetitia Saint-Jacques, RVT

**HOSPITAL NAME**

Mtn. View AH

**REFERRING VET**

Dr. Sarah Kalivoda

**INVOICE**

17540

**DATE**

9/30/22





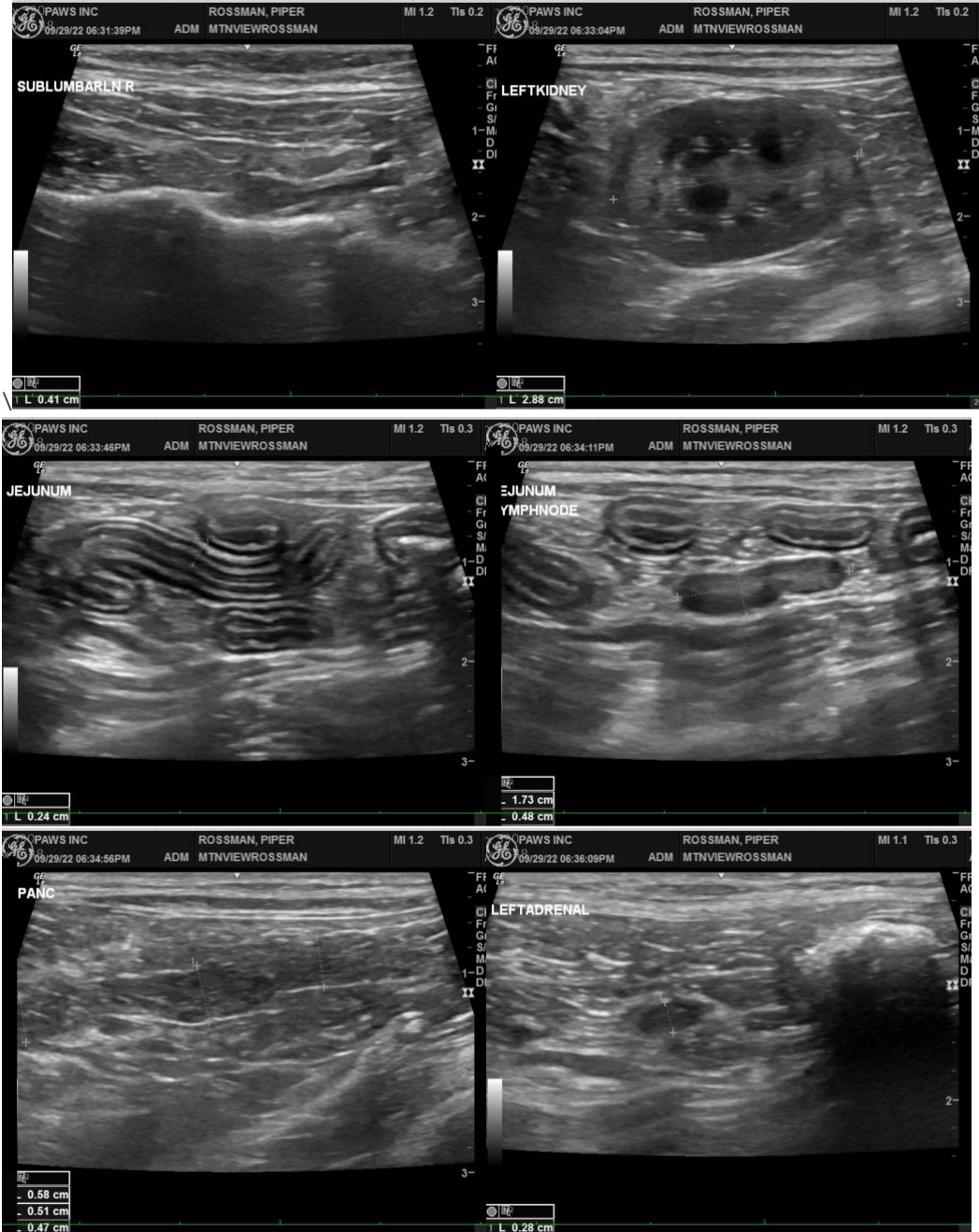

**PATIENT**

Piper Rossman

**SPECIES**

Feline

**BREED**

Tonkinese

**SEX**

Spayed Female

**AGE**

12 Months

**WEIGHT**

6.3 Pounds

**INTERPRETED BY**

Beth Johnson, DVM  
DACVIM

**IMAGING PERFORMED BY**

Loetitia Saint-Jacques, RVT

**HOSPITAL NAME**

Mtn. View AH

**REFERRING VET**

Dr. Sarah Kalivoda

**INVOICE**

17540

**DATE**

9/30/22



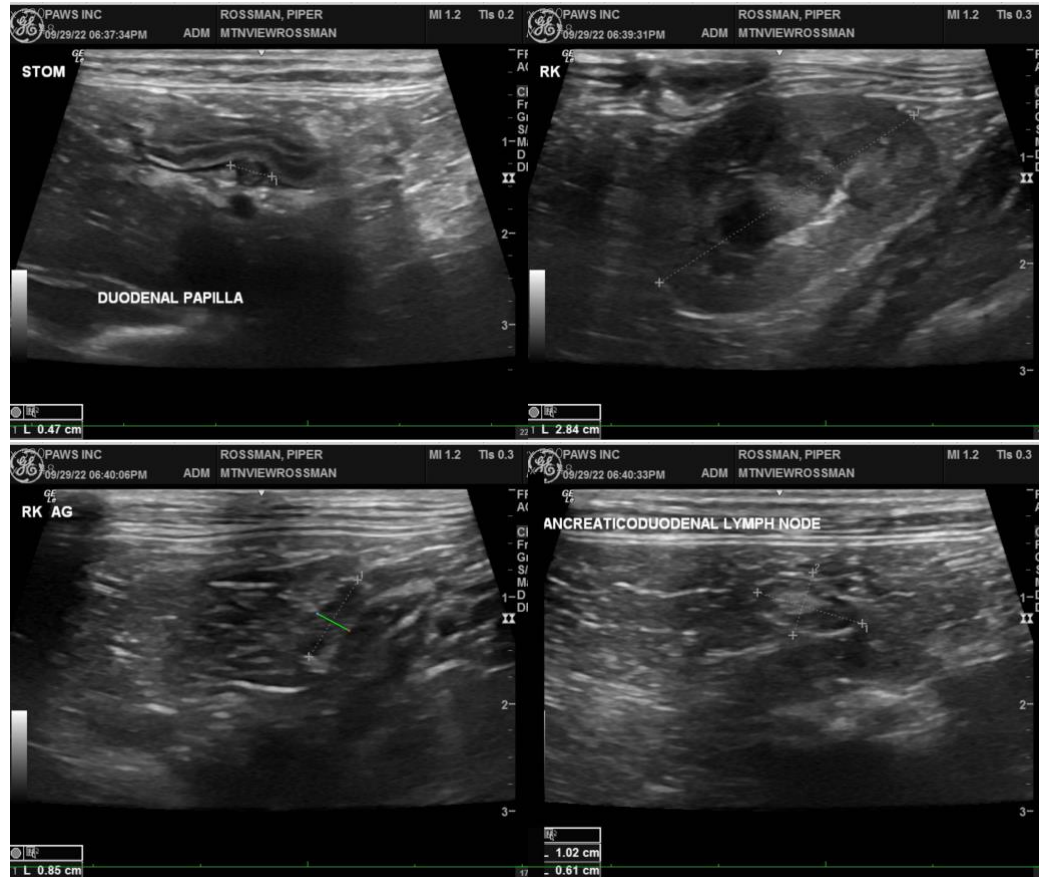

The information and recommendations provided are based on the images presented by the referring veterinarian. No evaluation can be communicated regarding pathology that was not visible in the image/video clips provided.

Thank you for this referral. If the clinical or image interpretation does not parallel your findings or if I can be of any further assistance please contact me.

**Beth Johnson, DVM DACVIM**

Beth.Johnson@SonoPath.com