IMAGING PERFORMED BY
SVS Mobile Imaging MI 734 - 637 - 7711
svsimagingmi@gmail.com

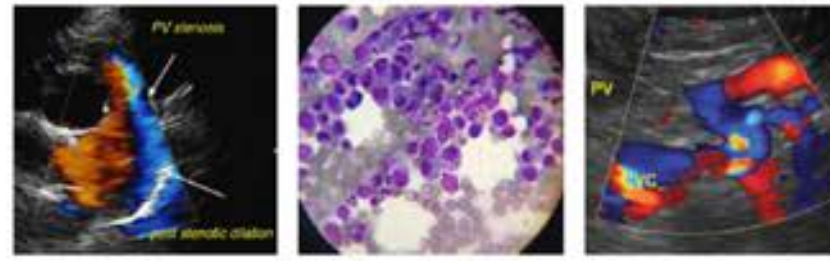

SonoPath
Clinical Sonography & Telecytology
EDUCATIONAL TELECONSULTATION SERVICES™
1-800-838-4268 info@sonopath.com SonoPath.com

PATIENT

Zeus Bogachuk

SPECIES

Canine

BREED

Rottweiler

SEX

Male

AGE

7 Years

WEIGHT

140 Pounds

INTERPRETED BY

Beth Johnson, DVM
DACVIM

IMAGING PERFORMED BY

Amy Mayhew, LVT

HOSPITAL NAME

SVS Imaging MI

REFERRING VET

Wixom Family Pet Practice

INVOICE

40478

DATE

8/16/22

PRESENTING CLINICAL SIGNS

Owner found a mass on the base of the dog's tongue about 2 weeks ago, has noticed him licking a little more, a little slower with eating as well.

Abnormal PE/Chem/CBC/UA Results: Pink, fleshy half dollar size pedunculated mass at dorsal base of tongue; overweight Chest radiographs-3 view: NSF Chem/CBC/T4: NSF IH cytology of tongue mass: a few mesenchymal cells present with some RBC's and cocci bacteria Histopathology pending. Concern for SCC, Fibrosarcoma, amelanotic melanoma v granuloma

ULTRASONOGRAPHIC EXAMINATION OF THE ABDOMEN

Urinary System

The urinary bladder is moderately distended with anechoic contents. No masses, inflammatory changes, echogenic sediment or cystoliths are observed. The urinary bladder, trigone and visible pelvic urethra are normal in thickness with a smooth mucosal surface.

Prostate is symmetrically enlarged (9.0 cm in width) with smooth margins that are well differentiated from surrounding tissue. Normal bilobed shape is maintained. Parenchyma is diffusely hyperechoic. Several small anechoic cysts are noted. No mineral is noted.

The right kidney is normal in size (9.77 cm), shape and echogenicity. It has smooth peripheral margination. There is a normal 1:3 cortex to medulla ratio with appropriate corticomedullary distinction. There is no evidence of pyelectasia, mineral or infarcts observed.

The left kidney is normal in size (8.66 cm), shape and echogenicity. It has smooth peripheral margination. There is a normal 1:3 cortex to medulla ratio with appropriate corticomedullary distinction. There is no evidence of pyelectasia, mineral or infarcts observed.

Adrenal Glands

The right adrenal gland is normal in size (1.19 cm at the cranial pole, 0.98 cm at the caudal pole), shape and contour. Corticomedullary structure is unremarkable. Visible surrounding vasculature appears normal.

The left adrenal gland is normal in size (0.55 cm at the cranial pole, 0.69 cm at the caudal pole), shape and contour. Corticomedullary structure is unremarkable. Visible surrounding vasculature appears normal.

Spleen

Spleen is generally normal in size and shape with a smooth capsular contour. Parenchyma is diffusely nodular in appearance characterized by small discrete hypoechoic nodules. Splenic vasculature appears normal.

Liver

The liver is subjectively normal in size with normal smooth curvilinear peripheral contour. Parenchyma is appropriately hypoechoic to the spleen in echogenicity and appropriately mildly coarse and homogenous in echotexture. No focal lesions are observed. Visible vasculature and biliary tree appear normal without distension or congestion.

The gallbladder is non-distended in size. The wall is smooth without visible thickening. Luminal contents are primarily anechoic. There is no evidence of cystic or common bile duct dilation.

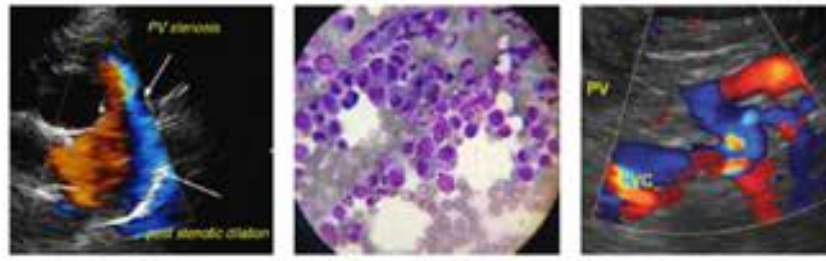

PATIENT
Zeus Bogachuk

SPECIES
Canine

BREED
Rottweiler

SEX
Male

AGE
7 Years

WEIGHT
140 Pounds

INTERPRETED BY
Beth Johnson, DVM
DACVIM

IMAGING PERFORMED BY
Amy Mayhew, LVT

HOSPITAL NAME
SVS Imaging MI

REFERRING VET
Wixom Family Pet Practice

INVOICE
40478

DATE
8/16/22

Gastrointestinal

The visible stomach wall is normal in thickness and layering. The lumen of the stomach is mildly distended with echogenic non-shadowing luminal contents and gas consistent with normal ingesta. There is no evidence of obstruction, foreign material or infiltrative disease. Pyloric outflow tract appears patent.

The visible small intestines are normal in wall thickness and layering (canine duodenum < 0.5 cm and feline duodenum < 0.4 cm; other < 0.3 cm). Small intestinal motility appears adequate (1-3 contractions per min). The lumen of the small intestine is empty with no evidence of obstruction, foreign material or infiltrative disease.

The visible colon is normal in wall thickness (< 0.2 cm) and layering. Contents are consistent with normal formed feces and gas.

Pancreas

The pancreatic parenchyma is appropriately isoechoic to surrounding tissue. Visible capsule is smooth and normal in contour. There is no visible pancreatic duct dilation. There is no evidence of active peripancreatic inflammation.

Free Abdomen

There is no evidence of free peritoneal effusion noted in these images.

There is no apparent lymphadenopathy noted in these images.

No testicular pathology noted in these images.

ULTRASONOGRAPHIC FINDINGS

- **Splenic micronodular hyperplasia pattern –** This nodular change is often associated with benign aging nodular hyperplasia. Infiltrative neoplasia, however, including both early hemangiosarcoma as well as round cell neoplasia cannot be ruled out.

- **Benign Prostatic Hyperplasia with cysts –** Prostatic findings are most consistent with Benign Prostatic Hyperplasia (BPH) and concurrent benign prostatic cysts. Active prostatitis cannot be ruled out. Infiltrative neoplasia cannot be ruled out but is considered less likely.

INTERPRETATION OF THE FINDINGS & FURTHER RECOMMENDATIONS

While the splenic changes trend toward the benign, given this patient’s history, a fine needle aspirate of the spleen is recommended if patient’s coagulation status is appropriate to rule out metastatic disease.

Given the prostatic changes, if not recently evaluated, a urinalysis and, if indicated based on urinalysis results, urine culture are recommended. If protein is present in an otherwise quiet sediment, protein quantification with a urine protein to creatinine ration is recommended.

Otherwise, this patient’s decreased appetite, etc. is likely secondary to the reported oral mass. Therefore, recommendations include waiting on the pending histopathology and proceeding with therapeutic recommendations pending histopath results.

In the meantime, management of any potential pain associated with the mass and/or mass removal, etc. is recommended.

IMAGING PERFORMED BY

SVS Mobile Imaging MI 734 - 637 - 7711

svsimagingmi@gmail.com

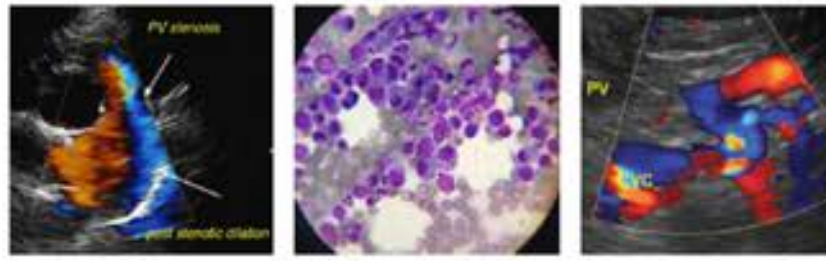

SonoPath

Clinical Sonography & Telecytology

EDUCATIONAL TELECONSULTATION SERVICES™

1-800-838-4268 info@sonopath.com SonoPath.com

PATIENT

Zeus Bogachuk

SPECIES

Canine

BREED

Rottweiler

SEX

Male

AGE

7 Years

WEIGHT

140 Pounds

INTERPRETED BY

Beth Johnson, DVM DACVIM

IMAGING PERFORMED BY

Amy Mayhew, LVT

HOSPITAL NAME

SVS Imaging MI

REFERRING VET

Wixom Family Pet Practice

INVOICE

40478

DATE

8/16/22

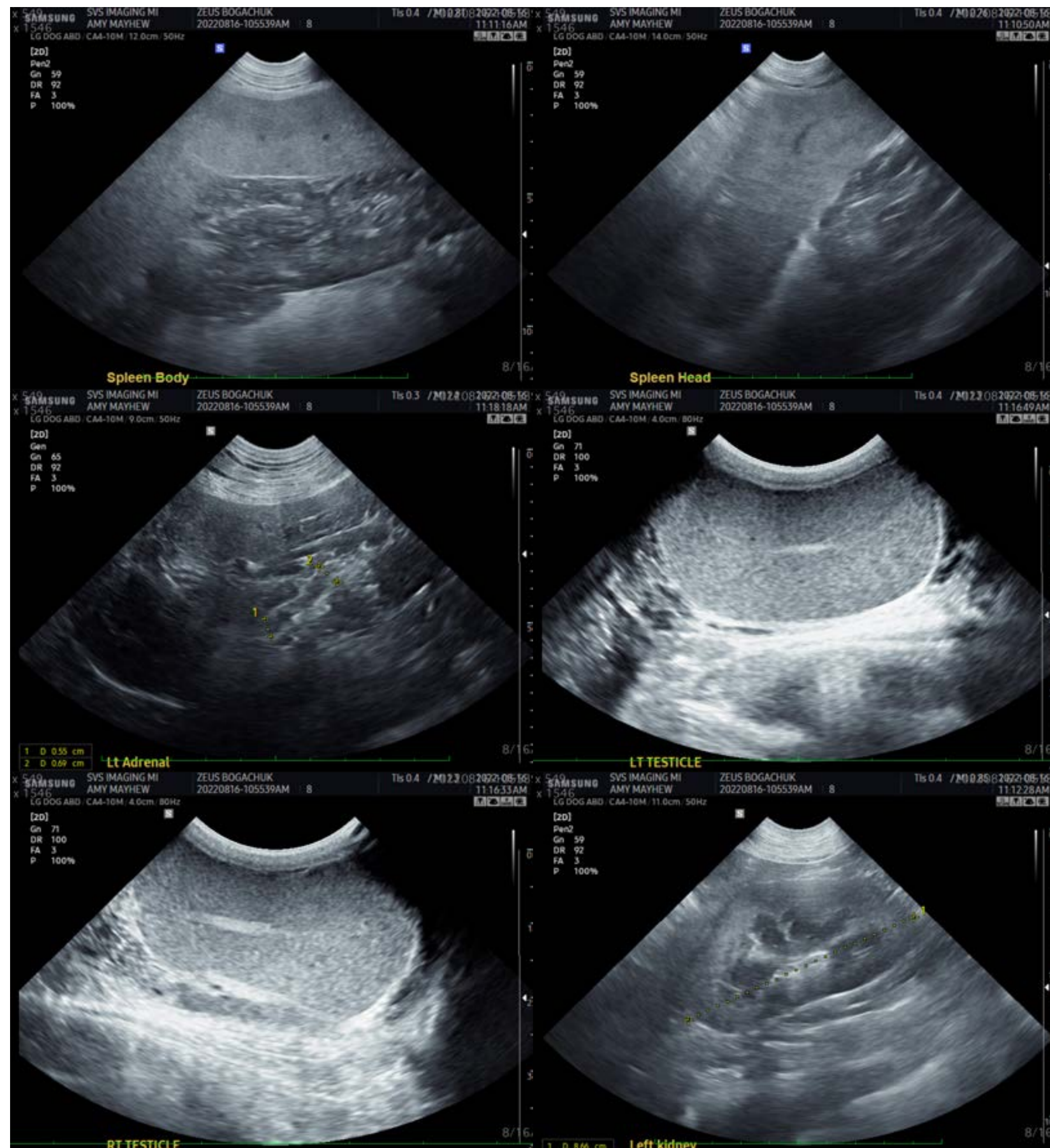

IMAGING PERFORMED BY
SVS Mobile Imaging MI 734 - 637 - 7711
svsimagingmi@gmail.com

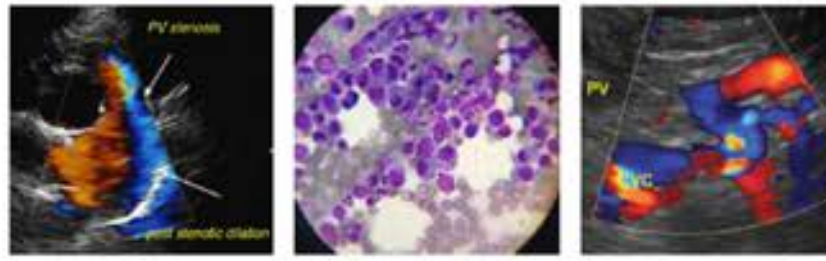

Clinical Sonography & Telecytology
EDUCATIONAL TELECONSULTATION SERVICES™
1-800-838-4268 info@sonopath.com SonoPath.com

PATIENT

Zeus Bogachuk

SPECIES

Canine

BREED

Rottweiler

SEX

Male

AGE

7 Years

WEIGHT

140 Pounds

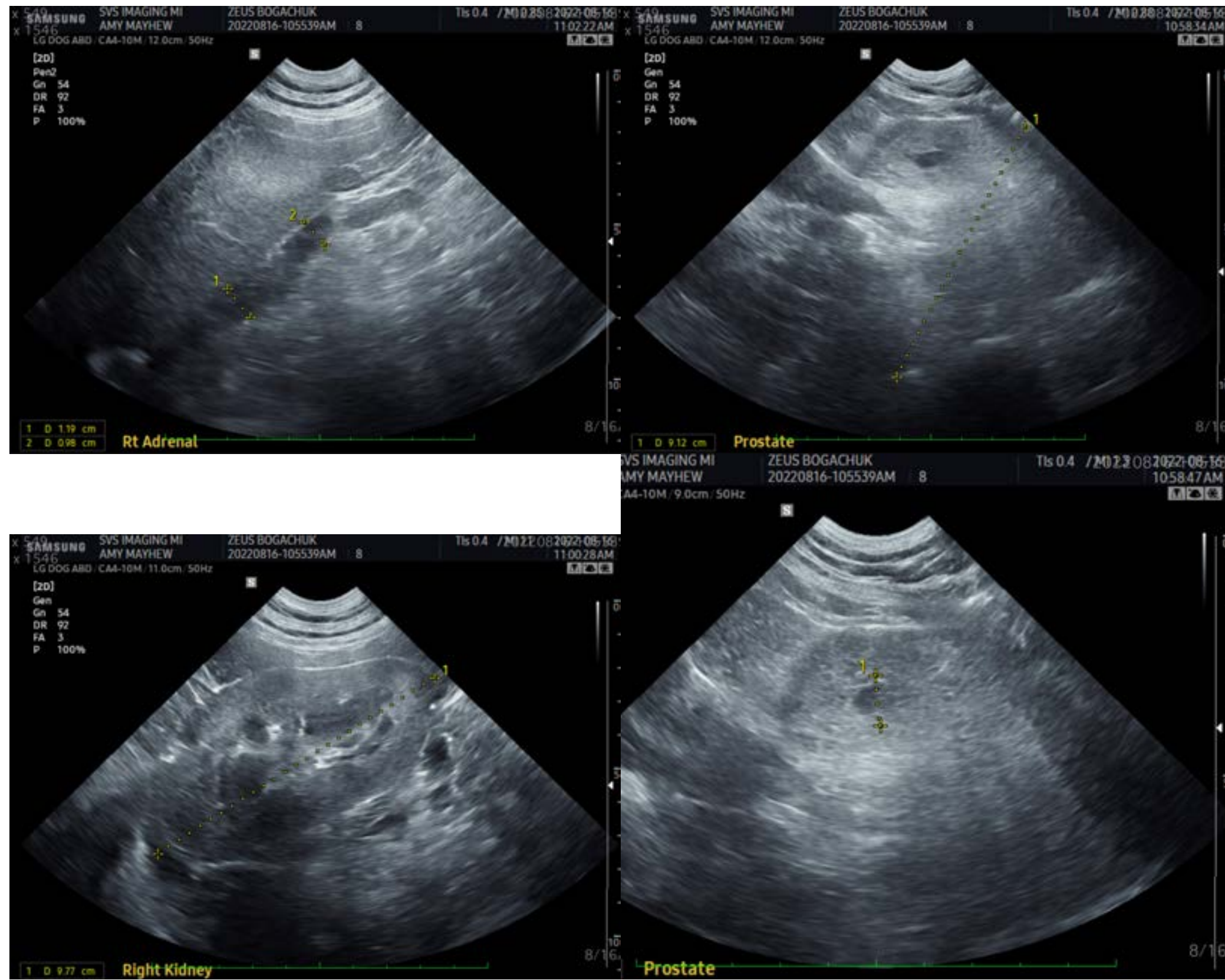

INTERPRETED BY

Beth Johnson, DVM
DACVIM

IMAGING PERFORMED BY

Amy Mayhew, LVT

HOSPITAL NAME

SVS Imaging MI

REFERRING VET

Wixom Family Pet Practice

INVOICE

40478

DATE

8/16/22

The information and recommendations provided are based on the images presented by the referring veterinarian/sonographer. No evaluation can be communicated regarding pathology that was not visible in the image/video clips provided.

Thank you for this referral. If the clinical or image interpretation does not parallel your findings or if I can be of any further assistance please contact me.

Beth Johnson, DVM, DACVIM
Beth.Johnson@sonopath.com