
SonoPath www.animalsoundsnw.com info@animalsoundsnw.com 541.357.9423

PATIENT

Charlie Swanson

SPECIES

Canine

BREED

Bichon Frise x

SEX

Neutered Male

AGE

9 Years

WEIGHT

23.8 lbs

INTERPRETED BY

Beth Johnson, DVM DACVIM

IMAGING PERFORMED BY

Sara Hansen

HOSPITAL NAME

West Salem Animal Clinic

REFERRING VET

Dr. Sirianni

INVOICE

72417

DATE

12/9/25

PRESENTING CLINICAL SIGNS

Clinical Exam Findings: 1. Lenticular sclerosis 2. Mild dental disease 3. IVDD - stable 4. Adrenal gland mass r/o: pheochromocytoma vs. other ABNORMAL Labwork Values see previous Current Medications none Radiographic Findings see previous Notes to Specialist (if any) recheck to see if adrenal mass has grown, no new labs or radiographs to report

ULTRASONOGRAPHIC EXAMINATION OF THE ABDOMEN

Urinary System

The urinary bladder is adequately distended with anechoic contents. No masses, inflammatory changes, echogenic sediment or cystoliths are observed. The urinary bladder, trigone and visible pelvic urethra are normal in thickness with a smooth mucosal surface.

Prostate is normal in size, echotexture and echogenicity for a neutered male.

Kidneys are overall normal in size and shape with smooth peripheral margination. A normal 1:3 cortex to medulla ratio is maintained. The medulla and cortices are uniform in texture with some mild increased cortical echogenicity and mild loss of corticomedullary distinction, expected in this age patient. There is no evidence of mineral or infarcts observed. Left kidney measures 5.34 cm with trace pyelectasia noted. Right kidney measures 5.88 cm.

Adrenal Glands

The right adrenal gland is enlarged (1.8 cm at the cranial pole and 0.82 cm at the caudal pole) with mild heterogenous parenchymal changes. Swollen capsular expansion is noted diffusely without evident capsular escape or vascular invasion.

The left adrenal gland is normal in size (0.49 cm at cranial pole and 0.65 cm at caudal pole), shape and overall architecture, echogenicity and echotexture. Visible surrounding vasculature appears normal.

Spleen

The spleen is subjectively normal in size with a normal smooth capsular contour. Parenchyma is appropriately finely textured and homogenous with normal echogenicity relative to surrounding tissue (hyperechoic to liver). An approximately 0.40 cm x 0.70 cm hypo- to anechoic non-capsule disrupting density is noted in the mid spleen. Splenic vasculature appears normal.

Liver

Liver is subjectively enlarged with mildly irregular margins. Parenchyma is mildly heterogenous characterized by multiple poorly defined hypoechoic nodules within otherwise hyperechoic liver parenchyma. Visible vasculature and biliary tree appear normal without distension or congestion

Gallbladder is moderately distended with anechoic bile as well as suspended and gravity dependent echogenic debris. The wall is smooth without visible thickening. There is no evidence of cystic or CBD dilation. There is no evidence of effusion or inflammation.

Gastrointestinal

The visible stomach wall is normal in thickness and layering. The lumen of the stomach is mildly distended with very echogenic reverberation artifact from intraluminal gas. There is no evidence of obstruction, foreign material, or infiltrative disease; however, visualization is partially inhibited by gas.

PATIENT

Charlie Swanson

SPECIES

Canine

BREED

Bichon Frise x

SEX

Neutered Male

AGE

9 Years

WEIGHT

23.8 lbs

INTERPRETED BY

Beth Johnson, DVM DACVIM

IMAGING PERFORMED BY

Sara Hansen

HOSPITAL NAME

West Salem Animal Clinic

REFERRING VET

Dr. Sirianni

INVOICE

72417

DATE

12/9/25

The visible small intestines are normal in wall thickness and layering. Small intestinal motility appears adequate (1-3 contractions per min). The lumen of the small intestine is empty with no evidence of obstruction, foreign material or infiltrative disease.

The visible colon is normal in wall thickness (< 0.2 cm) and layering. Contents are consistent with normal formed feces and gas.

Pancreas

The pancreas that is observed appears appropriately isoechoic to surrounding omental fat. Visible capsule is smooth and normal in contour. Visible pancreatic parenchyma is homogenous and unremarkable. There is no visible pancreatic duct dilation. There is no evidence of active peripancreatic inflammation.

Free Abdomen

There is no visible free peritoneal effusion noted in these images.

There is no apparent pathologic lymphadenopathy noted in these images.

ULTRASONOGRAPHIC FINDINGS

- The right adrenal gland measures approximately the same size but is subjectively potentially mildly rounder and plumper in appearance than on previous studies. Differentials are unchanged.
- Otherwise, this a largely static, unchanged ultrasound with the subtle hepatobiliary, spleen, and kidney changes unchanged from prior study.

INTERPRETATION OF THE FINDINGS & FURTHER RECOMMENDATIONS

Recommendations are unchanged and are largely dependent on patient's clinical history, laboratory changes, what diagnostics have previously been done, etc.

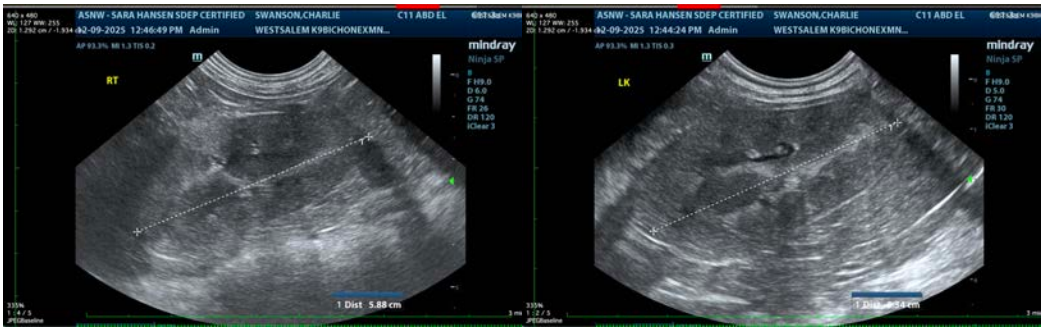

Animal Sounds NW
FUELED BY SONOPATH VETERINARY ULTRASOUND

SonoPath www.animalsoundsnw.com info@animalsoundsnw.com 541.357.9423

Clinical Sonography & Telecytology
Educational Teleconsultation Services™

PATIENT

Charlie Swanson

SPECIES

Canine

BREED

Bichon Frise x

SEX

Neutered Male

AGE

9 Years

WEIGHT

23.8 lbs

INTERPRETED BY

Beth Johnson, DVM DACVIM

IMAGING PERFORMED BY

Sara Hansen

HOSPITAL NAME

West Salem Animal Clinic

REFERRING VET

Dr. Sirianni

INVOICE

72417

DATE

12/9/25

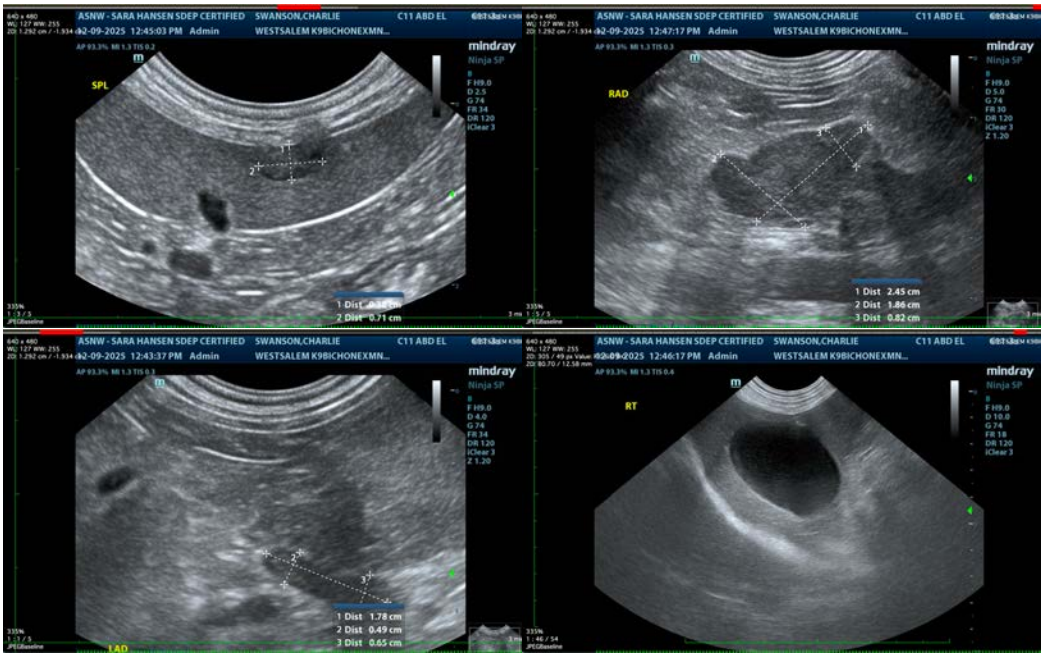

The information and recommendations provided are based on the images presented by the referring veterinarian/sonographer. No evaluation can be communicated regarding pathology that was not visible in the image/video clips provided.

Thank you for this referral. If the clinical or image interpretation does not parallel your findings or if I can be of any further assistance please contact me.

Beth Johnson, DVM, DACVIM
info@sonopath.com