IMAGING PERFORMED BY

IntraPet.com

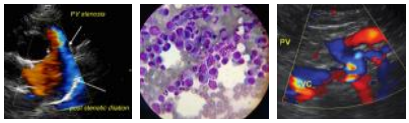

SonoPath

Clinical Sonography & Telecytology

EDUCATIONAL TELECONSULTATION SERVICES™

1-800-838-4268 info@sonopath.com SonoPath.com

DATE
10/17/22

PATIENT
Max Pongsudhiraks

SPECIES
Canine

BREED
Pitbull

SEX
Intact Male

AGE
2022

WEIGHT
N/A

INTERPRETED BY
Beth Johnson, DVM DACVIM

HOSPITAL NAME
Glen Burnie AH

REFERRING VET
Dr. Shah

INVOICE
17792

PRESENTING CLINICAL SIGNS

History: Cryptorchid.

Current Medications: None provided.
Lab Results: None provided.
Date of Previous IntraPet Ultrasound: No previous.
Sedation: Not required to complete full diagnostic ultrasound.
Stat Report: Not requested.
Imaging Performed By: Andi Parkinson, RDMS.

LIMITED ULTRASONOGRAPHIC EXAMINATION

Left kidney is normal is size (5.67 cm), shape and echogenicity. It has smooth peripheral margination. There is a normal 1:3 cortex to medulla ratio with appropriate corticomedullary distinction. There is no evidence of pyelectasia, mineral or infarcts observed.

Right (or left) kidney is normal is size (5.14 cm), shape and echogenicity. It has smooth peripheral margination. There is a normal 1:3 cortex to medulla ratio with appropriate corticomedullary distinction. There is no evidence of pyelectasia, mineral or infarcts observed.

The right testicle is visible within the scrotum without evident pathology. The left testicle is visualized within the abdomen, just cranial to the urinary bladder.

ULTRASONOGRAPHIC FINDINGS

- An intraabdominal left testicle

INTERPRETATION OF THE FINDINGS & FURTHER RECOMMENDATIONS

Proceed with neuter as planned.

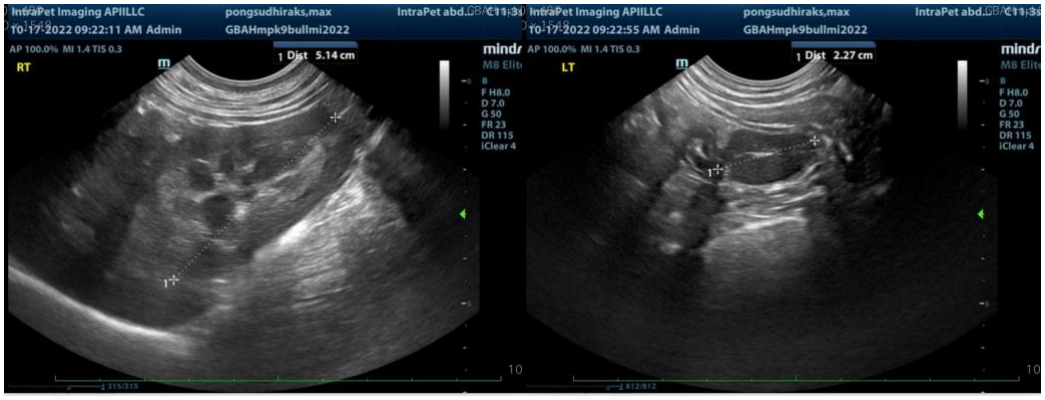

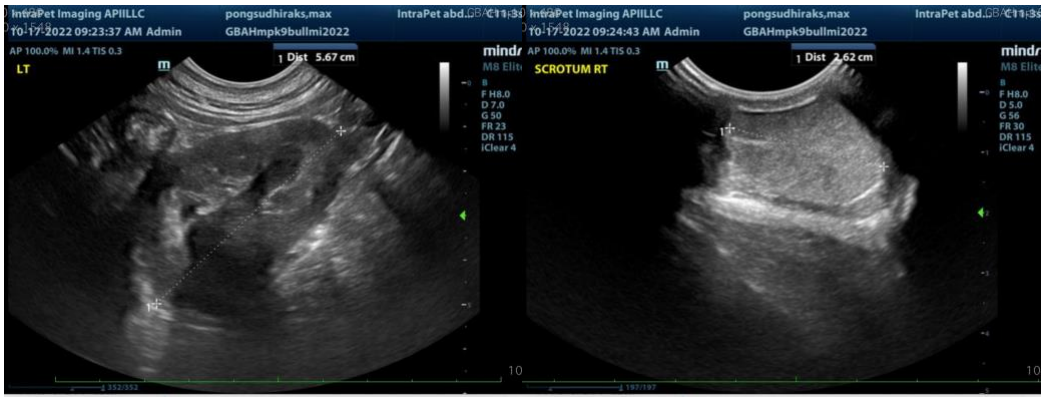

The information and recommendations provided are based on the images presented by the referring veterinarian. No evaluation can be communicated regarding pathology that was not visible in the image/video clips provided.

Thank you for this referral. If the clinical or image interpretation does not parallel your findings or if I can be of any further assistance please contact me.

Beth Johnson, DVM DACVIM
Beth.Johnson@SonoPath.com