



**PATIENT**

Louie Labella

**SPECIES**

Canine

**BREED**

Great Pyrenees

**SEX**

Male, neutered

**AGE**

10/5/2019

**WEIGHT**

47 kg.

**INTERPRETED BY**

Andrea Nicastro, DVM,  
Diplomate ACVIM  
(*Small Animal Internal  
Medicine*)

**IMAGING  
PERFORMED BY**

Andrea Nicastro, DVM,  
Diplomate ACVIM  
(*Small Animal Internal  
Medicine*)

**HOSPITAL NAME**

VCA Palmetto

**REFERRING VET**

Dr. Ghiorzi

**INVOICE**

13602

**DATE**

3/11/26

**PRESENTING CLINICAL SIGNS**

- cranial abdominal pain;
- hematochezia (recurrent), followed by hyporrhexia and lethargy;
- intermittent diarrhea.

**ULTRASONOGRAPHIC EXAMINATION OF THE ABDOMEN**

**Urinary System**

The urinary bladder wall is normal in thickness and the mucosal surface is smooth. The bladder is moderately distended. Luminal contents are anechoic. No cystic calculi are observed. The region of the trigone and the proximal urethra, visible to a depth of 4.0 cm, are normal.

The prostate is normal in size (0.90 cm in width) and shape. Parenchyma is homogenous. The prostatic urethra appears normal without evidence of dilation or obstruction.

The left kidney is normal in size (7.90 cm in length) with a normal shape, architecture and smooth peripheral margins. There is a normal 1:3 cortex to medulla ratio with minimal loss of corticomedullary distinction. There is no evidence of pyelectasia, nephroliths, infarcts or hydroureter. Renal vasculature is normal.

The right kidney is normal in size (7.75 cm in length) with a normal shape, architecture and smooth peripheral margins. There is a normal 1:3 cortex to medulla ratio with minimal loss of corticomedullary distinction. There is no evidence of pyelectasia, nephroliths, infarcts or hydroureter. Renal vasculature is normal.

**Adrenal Glands**

The left adrenal gland is normal in size (0.61 cm at cranial pole) (0.60 cm at caudal pole) with a normal shape and homogenous parenchyma. The glandular echogenicity and detail are unremarkable. Capsule, cortex, and medullary definition are normal. The phrenicoabdominal vein and surrounding vasculature are normal.

The right adrenal gland is normal in size (1.20 cm at cranial pole) (0.62 cm at caudal pole) with a normal shape and homogenous parenchyma. The glandular echogenicity and detail are unremarkable. Capsule, cortex, and medullary definition are normal. The phrenicoabdominal vein and surrounding vasculature are normal.

**Spleen**

The spleen is normal in size (2.16 cm in width at the level of the hilus) with a normal capsular contour. There is appropriate echogenicity and echotexture. No focal lesions are observed. Splenic vasculature is normal.

**Liver**

The liver is subjectively normal in size with normal contours and structure. There is appropriate echogenicity and echotexture. No overt structural evidence of inflammatory, infiltrative, or regenerative pathology is evident. Vascular and biliary tracts are of normal volume with no evidence of congestion. The portal vein to caudal vena cava ratio is approximately 1:1.

The gallbladder is of normal contours and contains some dependent echogenic debris. The wall is normal in thickness. No choleliths are observed. The cystic and common bile ducts are normal.

**Gastrointestinal**



**PATIENT**

Louie Labella

**SPECIES**

Canine

**BREED**

Great Pyrenees

**SEX**

Male, neutered

**AGE**

10/5/2019

**WEIGHT**

47 kg.

**INTERPRETED BY**

Andrea Nicastro, DVM,  
Diplomate ACVIM  
(*Small Animal Internal  
Medicine*)

**IMAGING  
PERFORMED BY**

Andrea Nicastro, DVM,  
Diplomate ACVIM  
(*Small Animal Internal  
Medicine*)

**HOSPITAL NAME**

VCA Palmetto

**REFERRING VET**

Dr. Ghiorzi

**INVOICE**

13602

**DATE**

3/11/26

The gastric lumen is mildly gas distended. The gastric wall and pylorus are normal in thickness with a normal layering pattern. The pyloric outflow tract is patent. The small intestinal lumen is not dilated. The small intestinal wall is normal in thickness with a normal layering pattern and appropriate mural detail. Discreet masses are not identified. The ileocecolic junction and colonic wall are normal. The colonic lumen contains shadowing fecal material. There is no obvious evidence of an obstructive pattern.

***Pancreas***

The region of the pancreas is isoechoic relative to surrounding omental fat. No obvious parenchymal abnormalities are observed. There is no evidence of regional inflammation or effusion.

***Lymph nodes***

The abdominal lymph nodes are normal/not visible.

***Free Abdomen***

The peritoneal cavity is normal. There is no evidence of inflammation or effusion.

***Other***

A brief echocardiogram reveals no evidence of pericardial effusion or obvious right atrial/auricular mass.

**ULTRASONOGRAPHIC FINDINGS**

- Structurally unremarkable abdomen.

\*An obvious cause for the patient's clinical signs is not definitively identified in this study. Considerations include infectious/parasitic disease, food allergy/intolerance, inflammatory bowel disease, emerging neoplasia, colonic poly, other.

**INTERPRETATION OF THE FINDINGS & FURTHER RECOMMENDATIONS**

1. A fecal PCR infectious disease panel is recommended (if not already performed).
2. Also consider prophylactic deworming with Fenbendazole.
3. A GI panel including serum cobalamin, folate, TLI and resting cortisol should also be considered.
4. A 3-4 week limited antigen or hydrolyzed protein diet trial should also be considered to assess for food allergies.
5. Ultimately, endoscopic or surgical GI biopsies may be necessary to get a definitive diagnosis.



**PATIENT**

Louie Labella

**SPECIES**

Canine

**BREED**

Great Pyrenees

**SEX**

Male, neutered

**AGE**

10/5/2019

**WEIGHT**

47 kg.

**INTERPRETED BY**

Andrea Nicastro, DVM,  
 Diplomate ACVIM  
 (Small Animal Internal  
 Medicine)

**IMAGING PERFORMED BY**

Andrea Nicastro, DVM,  
 Diplomate ACVIM  
 (Small Animal Internal  
 Medicine)

**HOSPITAL NAME**

VCA Palmetto

**REFERRING VET**

Dr. Ghiorzi

**INVOICE**

13602

**DATE**

3/11/26





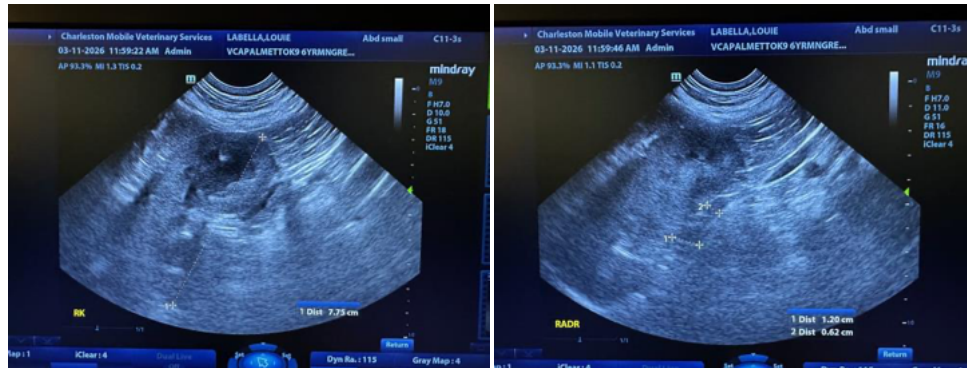

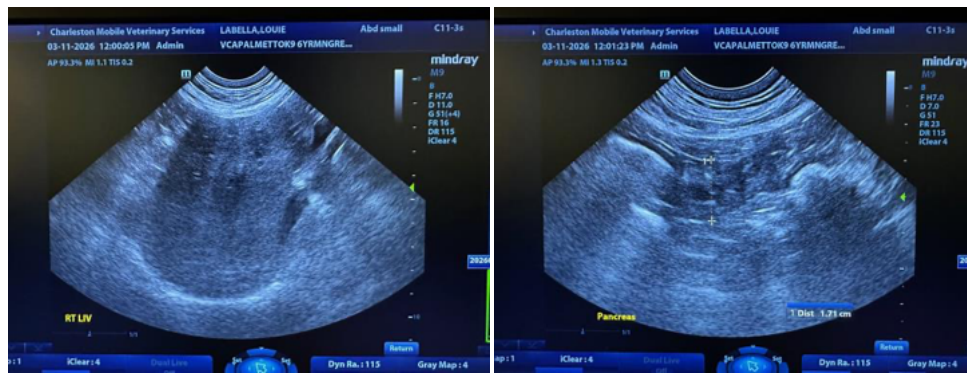

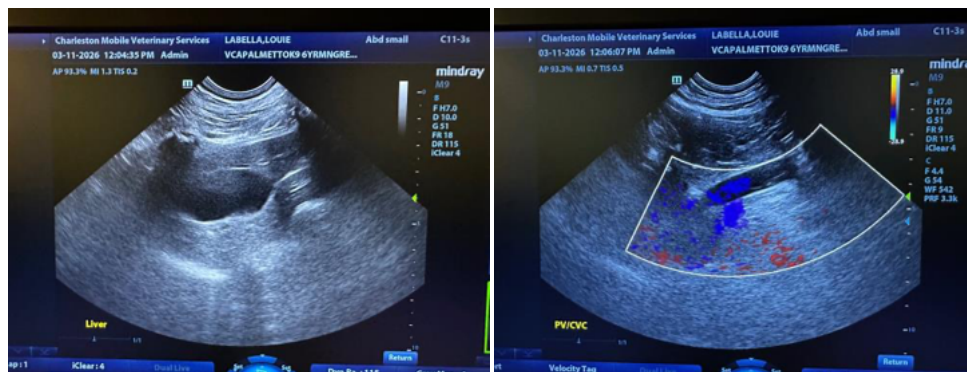

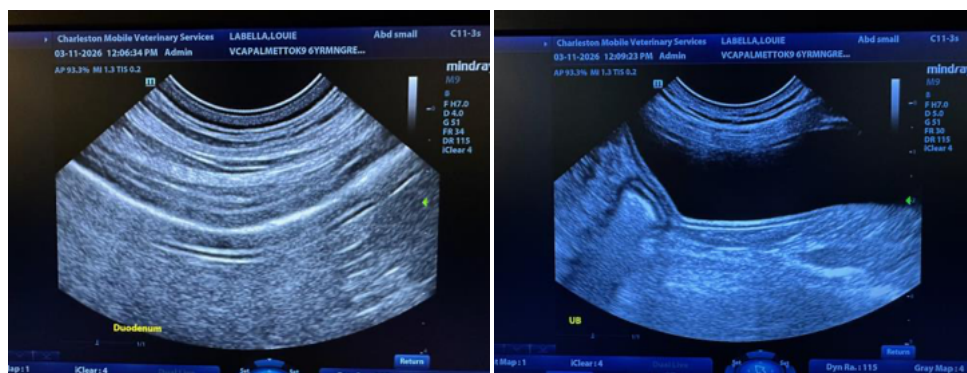

**PATIENT**

Louie Labella

**SPECIES**

Canine

**BREED**

Great Pyrenees

**SEX**

Male, neutered

**AGE**

10/5/2019

**WEIGHT**

47 kg.

**INTERPRETED BY**

Andrea Nicastro, DVM,  
 Diplomate ACVIM  
 (Small Animal Internal  
 Medicine)

**IMAGING  
 PERFORMED BY**

Andrea Nicastro, DVM,  
 Diplomate ACVIM  
 (Small Animal Internal  
 Medicine)

**HOSPITAL NAME**

VCA Palmetto

**REFERRING VET**

Dr. Ghiorzi

**INVOICE**

13602

**DATE**

3/11/26





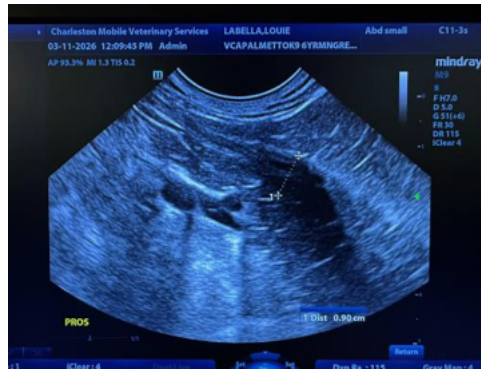

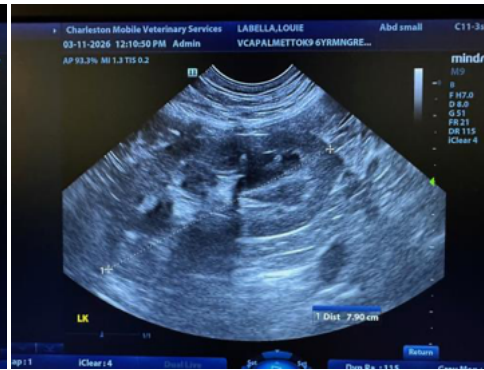

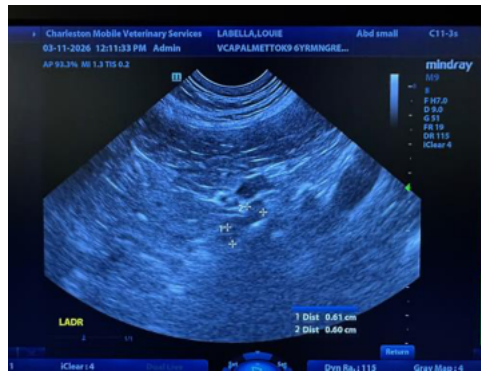

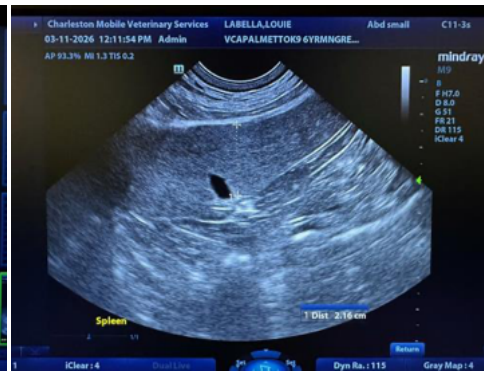

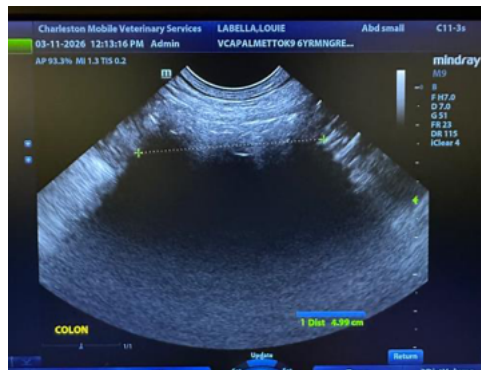

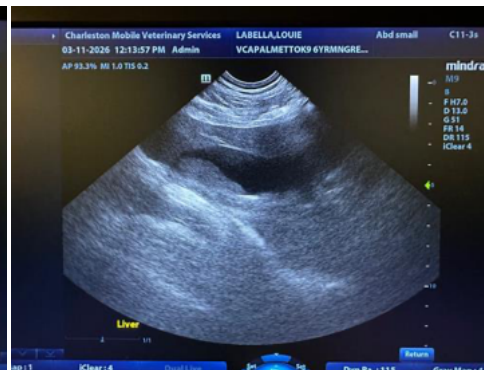

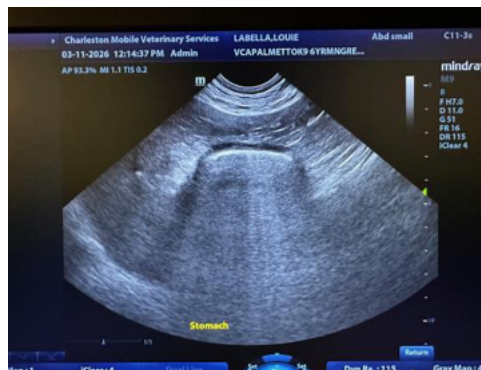

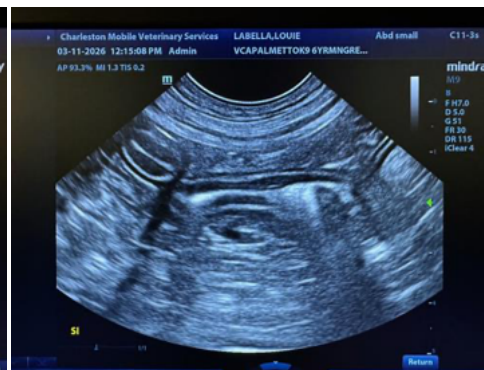

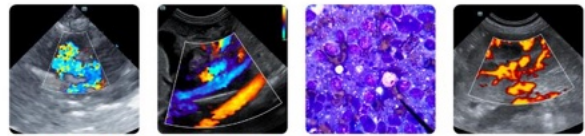

**PATIENT**

Louie Labella

**SPECIES**

Canine

**BREED**

Great Pyrenees

**SEX**

Male, neutered

**AGE**

10/5/2019

**WEIGHT**

47 kg.

**INTERPRETED BY**

Andrea Nicastro, DVM,  
Diplomate ACVIM  
*(Small Animal Internal  
Medicine)*

**IMAGING  
PERFORMED BY**

Andrea Nicastro, DVM,  
Diplomate ACVIM  
*(Small Animal Internal  
Medicine)*

**HOSPITAL NAME**

VCA Palmetto

**REFERRING VET**

Dr. Ghorzi

**INVOICE**

13602

**DATE**

3/11/26

The information and recommendations provided are based on the images presented by the referring veterinarian/sonographer. No evaluation can be communicated regarding pathology that was not visible in the image/video clips provided.

Thank you for this referral. If the clinical or image interpretation does not parallel your findings or if I can be of any further assistance please contact me.

Andrea Nicastro, MPH, DVM, Diplomate DACVIM (Small Animal Internal Medicine)  
[info@SonoPath.com](mailto:info@SonoPath.com)