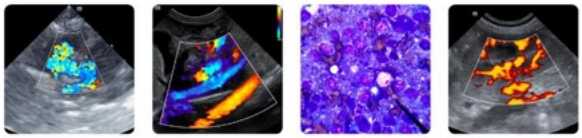

PATIENT

Remi Barrett

SPECIES

Canine

BREED

Maltese

SEX

Male, neutered

AGE

12/17/21

WEIGHT

9.2 lbs.

INTERPRETED BY

Andrea Nicastro, DVM, Diplomate ACVIM (*Small Animal Internal Medicine*)

IMAGING PERFORMED BY

Andrea Nicastro, DVM, Diplomate ACVIM (*Small Animal Internal Medicine*)

HOSPITAL NAME

Trinity Island Vet

REFERRING VET

Dr. Oldham

INVOICE

13446

DATE

2/3/26

PRESENTING CLINICAL SIGNS

Pt had elevated ALT at 289 and pre bile acids 2.0, post bile acids 64.0. Pt is asymptomatic except for ocular discharge.

ULTRASONOGRAPHIC EXAMINATION OF THE ABDOMEN

Urinary System

The urinary bladder wall is normal in thickness and the mucosal surface in the region of the apex is slightly irregular. The bladder is moderately distended. Luminal contents are anechoic. No cystic calculi are observed. The region of the trigone and the proximal urethra, visible to a depth of 2 cm, are normal.

The prostate is normal in size (0.81 cm in width) and shape. Parenchyma is homogenous. The prostatic urethra appears normal without evidence of dilation or obstruction.

The left kidney is normal in size (2.90 cm in length) with a normal shape, architecture and smooth peripheral margins. There is a normal 1:3 cortex to medulla ratio with normal corticomedullary distinction. There is no evidence of pyelectasia, nephroliths, infarcts or hydroureter. Renal vasculature is normal.

The right kidney is normal in size (3.51 cm in length) with a normal shape, architecture and smooth peripheral margins. There is a normal 1:3 cortex to medulla ratio with normal corticomedullary distinction. There is no evidence of pyelectasia, nephroliths, infarcts or hydroureter. Renal vasculature is normal.

Adrenal Glands

The left adrenal gland is normal in size (0.41 cm at cranial pole) (0.50 cm at caudal pole) with a normal shape and homogenous parenchyma. The glandular echogenicity and detail are unremarkable. Capsule, cortex, and medullary definition are normal. The phrenicoabdominal vein and surrounding vasculature are normal.

The right adrenal gland is normal in size (0.39 cm at cranial pole) (0.32 cm at caudal pole) with a normal shape and homogenous parenchyma. The glandular echogenicity and detail are unremarkable. Capsule, cortex, and medullary definition are normal. The phrenicoabdominal vein and surrounding vasculature are normal.

Spleen

The spleen is normal in size (0.94 cm in width at the level of the hilus) with a normal capsular contour. There is appropriate echogenicity and echotexture. No focal lesions are observed. Splenic vasculature is normal.

Liver

The liver is subjectively normal in size with normal contours and structure. There is appropriate echogenicity and echotexture. No overt structural evidence of inflammatory, infiltrative, or regenerative pathology is evident. Vascular and biliary tracts are of normal volume with no evidence of congestion. The portal vein to caudal vena cava ratio is approximately 1:1.

The gall bladder lumen is moderately distended. The wall is thin and smooth. Luminal contents are anechoic. The cystic and common bile ducts are normal/not seen.

Gastrointestinal

The gastric lumen is mildly distended with ingesta. The gastric wall and pylorus are normal in thickness with a normal layering pattern. The pyloric outflow tract is patent. The small intestinal lumen is not

PATIENT

Remi Barrett

SPECIES

Canine

BREED

Maltese

SEX

Male, neutered

AGE

12/17/21

WEIGHT

9.2 lbs.

INTERPRETED BY

Andrea Nicastro, DVM, Diplomate ACVIM (*Small Animal Internal Medicine*)

IMAGING PERFORMED BY

Andrea Nicastro, DVM, Diplomate ACVIM (*Small Animal Internal Medicine*)

HOSPITAL NAME

Trinity Island Vet

REFERRING VET

Dr. Oldham

INVOICE

13446

DATE

2/3/26

dilated. The small intestinal wall is normal in thickness with a normal layering pattern and appropriate mural detail. Discreet masses are not identified. The ileocecocolic junction and colonic wall are normal. There is no evidence of an obstructive pattern.

Pancreas

The region of the pancreas is isoechoic relative to surrounding omental fat. No obvious parenchymal abnormalities are observed. There is no evidence of regional inflammation or effusion.

Lymph nodes

The abdominal lymph nodes are normal/not visible.

Free Abdomen

The peritoneal cavity is normal. There is no evidence of inflammation or effusion.

Other

A brief echocardiogram reveals no evidence of pericardial effusion or obvious right atrial/auricular mass.

ULTRASONOGRAPHIC FINDINGS

- If the patient was fasted for this study, the presence of ingesta within the gastric lumen could suggest delayed gastric emptying.

*There is no obvious evidence of an extrahepatic portosystemic shunt on today's study. Possible causes for the elevated ALT and post-prandial bile acids include microvascular dysplasia/portal hypoplasia, an inflammatory hepatopathy (i.e., bacterial cholangiohepatitis, chronic hepatitis), hepatotoxicosis (i.e., copper) and/or other hepatopathy).

INTERPRETATION OF THE FINDINGS & FURTHER RECOMMENDATIONS

1. Serial monitoring (i.e., every 3-4 months) of the patient's liver values is recommended. If liver values continue to increase, a repeat abdominal ultrasound +/- hepatic tissue sampling may be warranted.
2. A hepatic antioxidant (i.e., Denamarin) can be considered if the ALT remains persistently elevated.
3. If the patient is to undergo anesthesia for any reason, benzodiazepines should be avoided and opioids used judiciously.

Charleston Mobile Veterinary Services
IN PARTNERSHIP WITH SONOPATH VETERINARY ULTRASOUND

SonoPath FOSTERING THE ART OF VETERINARY MEDICINE™
www.charlestonmobile.net
info@charlestonmobile.net
800.403.5408

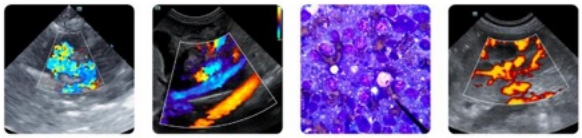

Clinical Sonography & Telecytology
Educational Teleconsultation Services™

PATIENT

Remi Barrett

SPECIES

Canine

BREED

Maltese

SEX

Male, neutered

AGE

12/17/21

WEIGHT

9.2 lbs.

INTERPRETED BY

Andrea Nicastro, DVM, Diplomate ACVIM (*Small Animal Internal Medicine*)

IMAGING PERFORMED BY

Andrea Nicastro, DVM, Diplomate ACVIM (*Small Animal Internal Medicine*)

HOSPITAL NAME

Trinity Island Vet

REFERRING VET

Dr. Oldham

INVOICE

13446

DATE
2/3/26

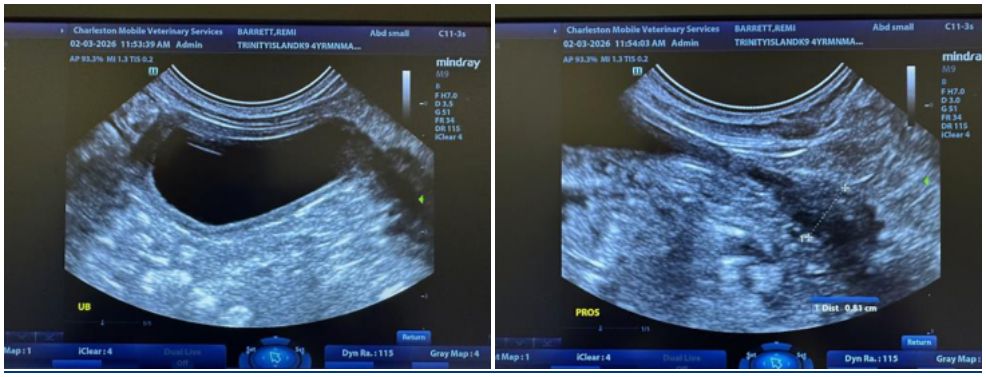

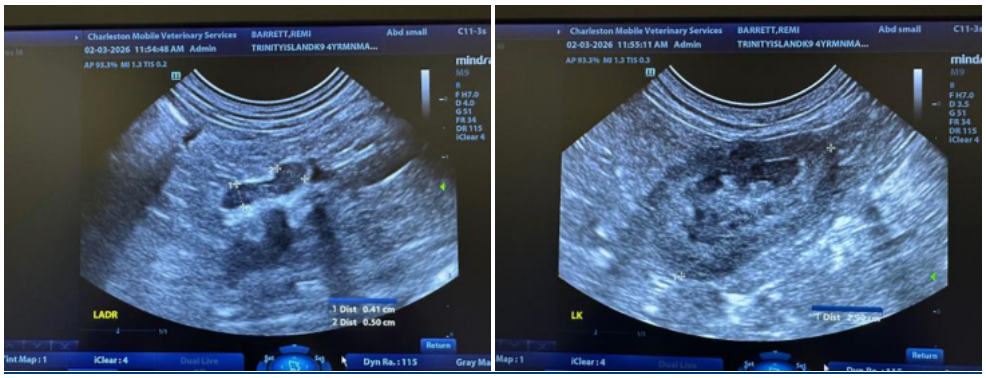

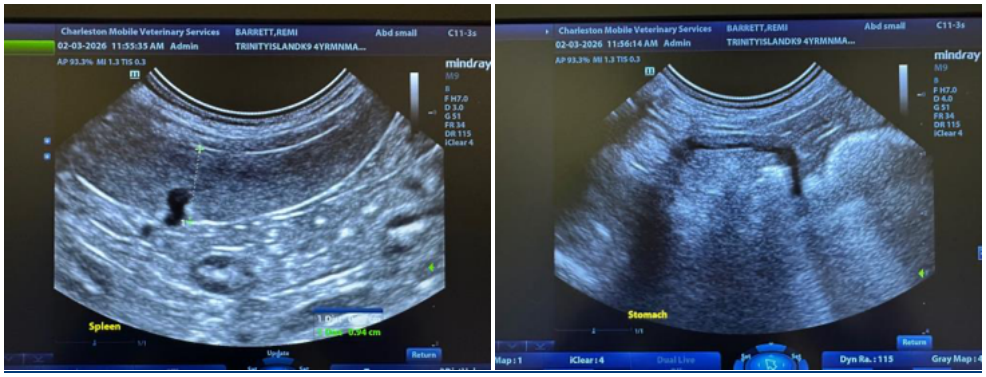

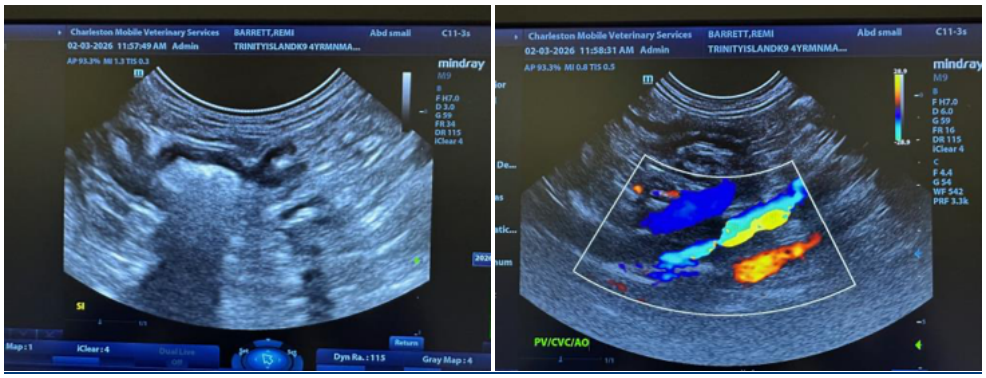

Charleston Mobile Veterinary Services
IN PARTNERSHIP WITH SONOPATH VETERINARY ULTRASOUND

SonoPath FOSTERING THE ART OF VETERINARY MEDICINE™
www.charlestonmobile.net
info@charlestonmobile.net
800.403.5408

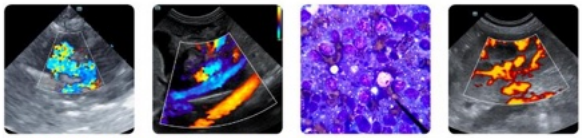

Clinical Sonography & Telecytology
Educational Teleconsultation Services™

PATIENT

Remi Barrett

SPECIES

Canine

BREED

Maltese

SEX

Male, neutered

AGE

12/17/21

WEIGHT

9.2 lbs.

INTERPRETED BY

Andrea Nicastro, DVM, Diplomate ACVIM (*Small Animal Internal Medicine*)

IMAGING PERFORMED BY

Andrea Nicastro, DVM, Diplomate ACVIM (*Small Animal Internal Medicine*)

HOSPITAL NAME

Trinity Island Vet

REFERRING VET

Dr. Oldham

INVOICE

13446

DATE
2/3/26

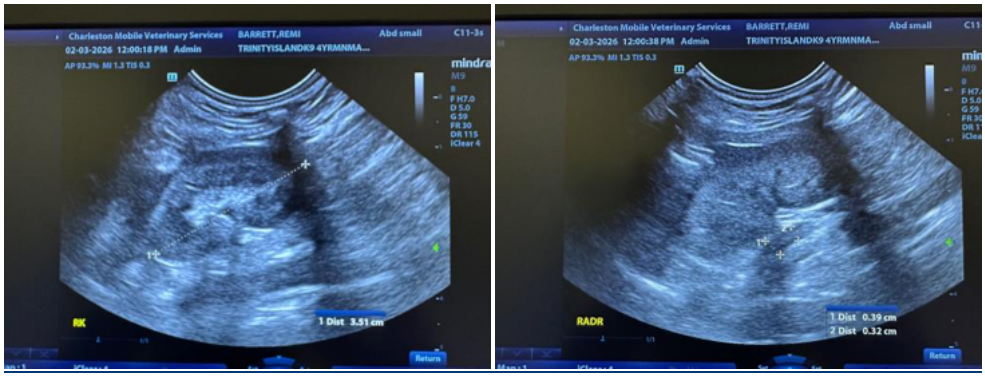

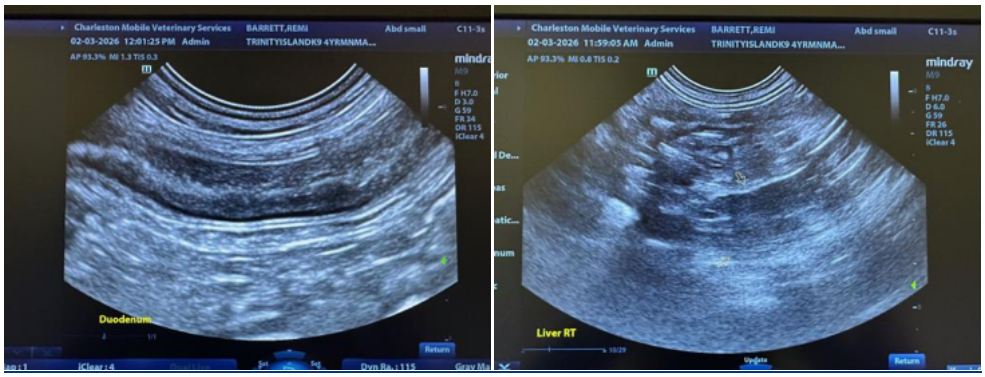

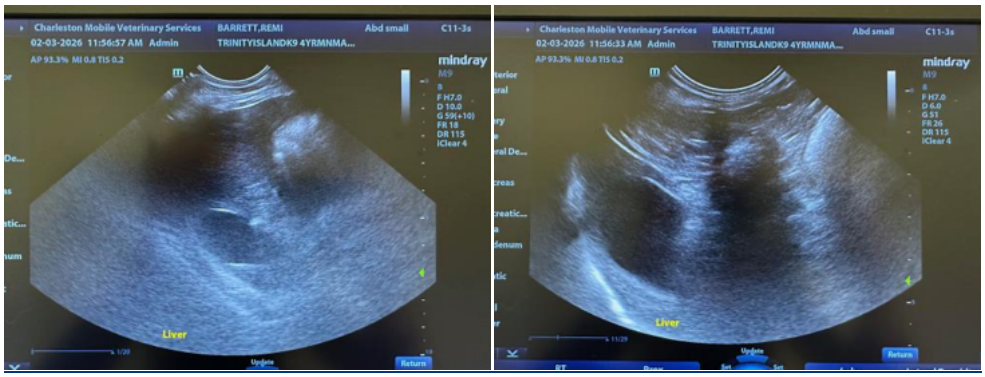

The information and recommendations provided are based on the images presented by the referring veterinarian/sonographer. No evaluation can be communicated regarding pathology that was not visible in the image/video clips provided.

Thank you for this referral. If the clinical or image interpretation does not parallel your findings or if I can be of any further assistance please contact me.

Andrea Nicastro, MPH, DVM, Diplomate DACVIM (Small Animal Internal Medicine)
info@SonoPath.com