

PATIENT

Casey McGrath

SPECIES

Canine

BREED

Golden Retriever

SEX

Spayed Female

AGE

3 years

WEIGHT

90 lbs

INTERPRETED BY

Andrea Nicastro, DVM,
Diplomate ACVIM
(*Small Animal Internal
Medicine*)

**IMAGING
PERFORMED BY**

Dr. Scott

HOSPITAL NAME

HoHoKus

REFERRING VET

Dr. Eisenberg

INVOICE

11606kk

DATE

8/9/21

PRESENTING CLINICAL SIGNS

History: Mass removal R lateral abdomen- undifferentiated aggressive tumor. Stains pending. Here for met check.

Abnormal PE/Chem/CBC/UA Results: Chest rads WNL

ULTRASONOGRAPHIC EXAMINATION OF THE ABDOMEN

Urinary System

The urinary bladder and visible portion of the pelvic urethra are normal for the degree of luminal distension. The urine is anechoic with no evidence of debris. Cystic calculi and discrete masses are not observed. The region of the trigone and the visible portion of the proximal urethra are normal.

The left kidney is normal in size (6.35 cm in length); normal shape and architecture with smooth peripheral margins. There is a normal 1:3 cortex to medulla ratio with normal corticomedullary distinction. There is no evidence of pyelectasia, nephroliths, infarcts or hydroureter.

The right kidney is normal in size (6.71 cm in length); normal shape and architecture with smooth peripheral margins. There is a normal 1:3 cortex to medulla ratio with normal corticomedullary distinction. There is no evidence of pyelectasia, nephroliths, infarcts or hydroureter.

Adrenal Glands

The left adrenal gland is normal in size (0.51 cm at cranial pole) (0.57 cm at caudal pole); normal shape; homogenous parenchyma. The phrenic vasculature, glandular echogenicity and detail are unremarkable. Capsule, cortex, and medullary definition are normal.

The caudal pole of the right adrenal gland is visualized and is normal in size (0.72 cm in width) with a normal shape, glandular echogenicity, and detail. Surrounding vasculature appears normal.

Spleen

The spleen is normal in size (1.76 cm in width at the level of the hilus) with a normal capsular contour. There is appropriate echogenicity and echotexture. No focal lesions are observed. Splenic vasculature is normal.

Liver

The liver is subjectively normal in size with normal contours and structure. There is appropriate echogenicity and echotexture. No overt structural evidence of inflammatory, infiltrative or regenerative pathology is evident. Vascular and biliary tracts are of normal volume with no evidence of congestion. No pathological hepatic lymphadenopathy observed. The gallbladder lumen is moderately distended. The wall is thin and smooth. Luminal contents are anechoic. The cystic and common bile ducts are normal.

Gastrointestinal

The stomach and intestine are free of stasis and exhibit normal peristaltic activity. The gastric lumen is not distended. The gastric wall and pylorus are normal in thickness with a normal layering pattern. The small intestinal lumen is not dilated. The small intestinal wall thickness is normal with a normal layering pattern and appropriate mural detail. Discreet masses are not identified. The colonic wall is normal. No obstructive or overt infiltrative disease is noted.



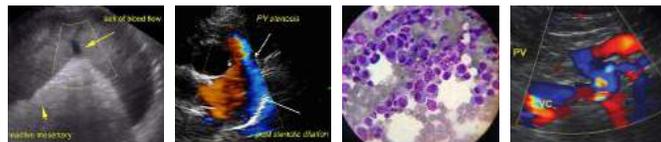

PATIENT

Pancreas

Casey McGrath

The region of the pancreas is isoechoic relative to surrounding omental fat. No obvious parenchymal abnormalities are observed. There is no evidence of regional inflammation or effusion.

SPECIES

Free Abdomen

Canine

The peritoneal cavity is normal. There is no evidence of inflammation or effusion. The abdominal lymph nodes are normal/not visible.

BREED

Golden Retriever

ULTRASONOGRAPHIC FINDINGS

- Unremarkable abdomen. There is no evidence of metastatic disease.

INTERPRETATION OF THE FINDINGS & FURTHER RECOMMENDATIONS

1. Three-view thoracic radiographs are recommended to assess for pulmonary metastases.

SEX

Spayed Female

AGE

3 years

WEIGHT

90 lbs

INTERPRETED BY

Andrea Nicastro, DVM,
Diplomate ACVIM
(Small Animal Internal
Medicine)

IMAGING PERFORMED BY

Dr. Scott

HOSPITAL NAME

HoHoKus

REFERRING VET

Dr. Eisenberg

INVOICE

11606kk

DATE

8/9/21





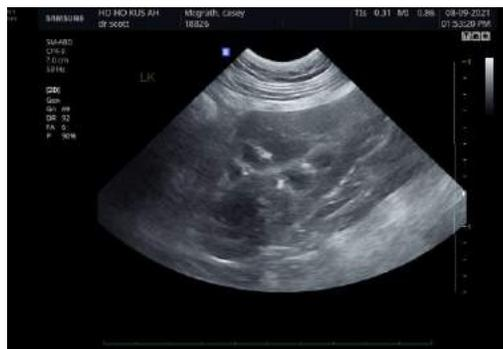

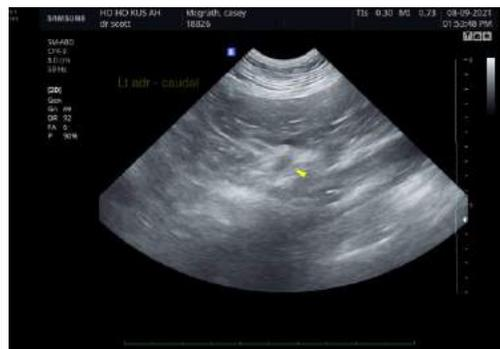

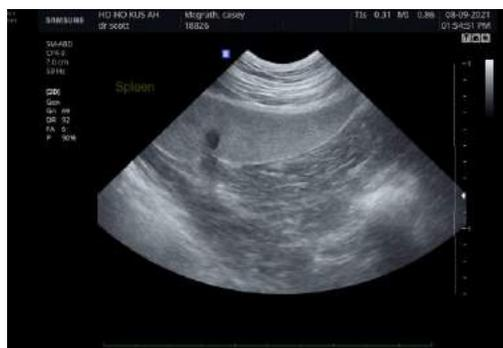

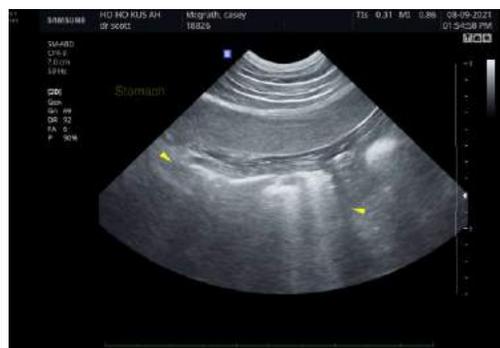

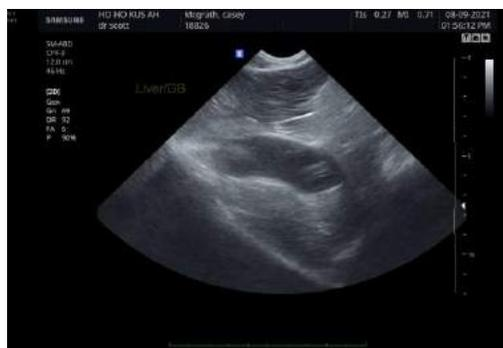

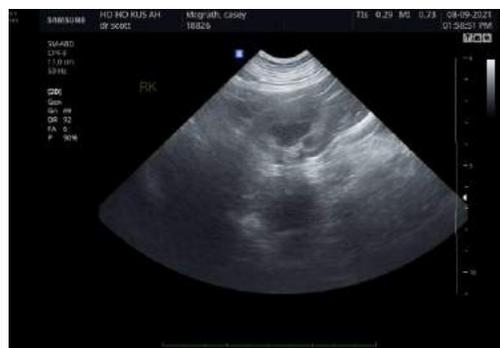

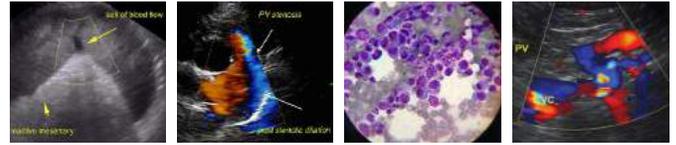

PATIENT

Casey McGrath

SPECIES

Canine

BREED

Golden Retriever

SEX

Spayed Female

AGE

3 years

WEIGHT

90 lbs

INTERPRETED BY

Andrea Nicastro, DVM,
Diplomate ACVIM
(*Small Animal Internal
Medicine*)

**IMAGING
PERFORMED BY**

Dr. Scott

HOSPITAL NAME

HoHoKus

REFERRING VET

Dr. Eisenberg

INVOICE

11606kk

DATE

8/9/21



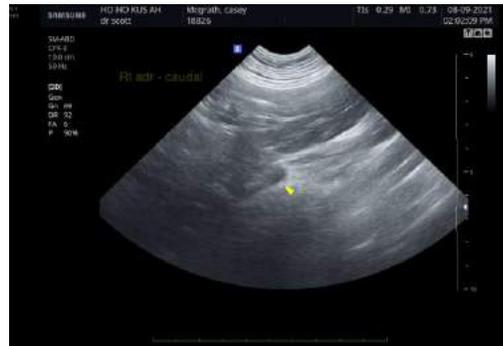

The information and recommendations provided are based on the images presented by the referring veterinarian. No evaluation can be communicated regarding pathology that was not visible in the image/video clips provided.

Thank you for this referral. If the clinical or image interpretation does not parallel your findings or if I can be of any further assistance, please contact me.

Andrea Nicastro, DVM, Diplomate ACVIM (*Small Animal Internal Medicine*)
Andrea.nicastro@sonopath.com