

**DATE PRESENTING CLINICAL SIGNS**

6/20/2022 Diagnosed with heart-based tumor. Owner now curious if growing

PATIENT

Raven Dvorak

Current Medications: None.
 Date of Previous IntraPet Ultrasound: 5/16/22. See attached.
 Sedation: Not required to complete full diagnostic ultrasound.
 Stat Report: Declined.
 Imaging Performed By: Stephanie Pearce RDCS, RVT.

SPECIES

Canine

BREED

Chow Mix

SEX

Spayed Female

AGE

3/14/2009

WEIGHT

70 lbs

INTERPRETED BY

Andrea Nicastro, DMV,
 Diplomate DACVIM
 (Small Animal
 Internal Medicine)

HOSPITAL NAME

Alexander Animal
 Hospital

REFERRING VET

Dr. Alexander

INVOICE

11136

LIMITED ULTRASONOGRAPHIC EXAMINATION OF THE HEART

A brief echocardiogram reveals a 3.73 x 2.69 cm, irregular, heterogenous mass at the heart base. In the long axis view, the mass lies between the aorta and the left atrium. There is no obvious evidence of pericardial effusion. Chamber sizes are subjectively normal.

ULTRASONOGRAPHIC FINDINGS**Findings**

Heart-based mass. The mass is similar in size compared to the previous sonogram. Neoplasia (i.e., chemodectoma, lymphoma, hemangiosarcoma, ectopic thyroid tumor) is considered likely with a lower possibility of a benign process.

INTERPRETATION OF THE FINDINGS & FURTHER RECOMMENDATIONS

If additional evaluation is desired, consider three-view thoracic radiographs and abdominal ultrasound to look for evidence of neoplasia in the lungs and abdomen, respectively.



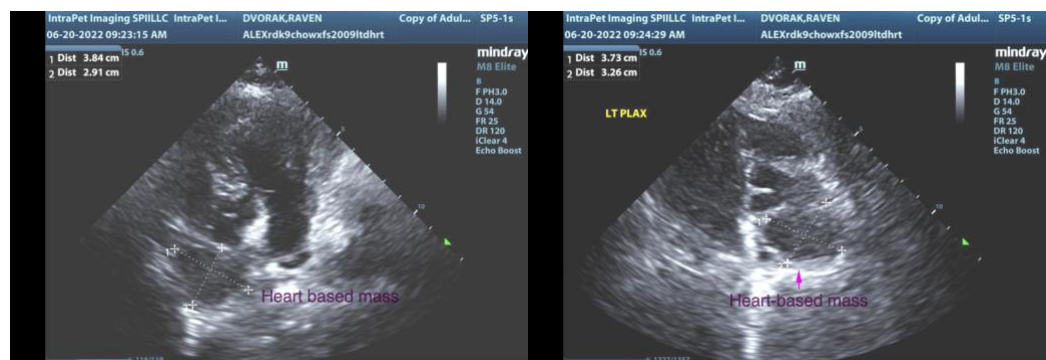

The information and recommendations provided are based on the images presented by the referring veterinarian/sonographer. No evaluation can be communicated regarding pathology that was not visible in the image/video clips provided.

Thank you for this referral. If the clinical or image interpretation does not parallel your findings or if I can be of any further assistance, please contact me.

Andrea Nicastro, DVM, Diplomate DACVIM (Small Animal Internal Medicine)
 info@SonoPath.com

