



PATIENT

Hugh Brock

SPECIES

Canine

BREED

Cavalier

SEX

Neutered Male

AGE

10/1/2014

WEIGHT

19 lbs

INTERPRETED BY

Andrea Nicastro,
DVM, Diplomate ACVIM
(Small Animal Internal
Medicine)

IMAGING PERFORMED BY

Andrea Nicastro,
DVM, Diplomate ACVIM
(Small Animal Internal
Medicine)

HOSPITAL NAME

Olde Towne VC

REFERRING VET

Dr. Kelli Klein

INVOICE

10871

DATE

5/6/22

PRESENTING CLINICAL SIGNS

Clinical Exam Findings: 4-6 week history of not acting right. Seems clingy. Chewing at back end and other dog in house sniffing back end. Lost 2lbs, gained 1/2lb, then lost another 3/4lb. Stool has always been pale in color and smaller in size compared to other dog.
Exam is normal aside from one impacted anal gland.

Abnormal labwork values: Baseline cortisol 1.5. TLI 2.2. Cobalamin <150
Current Medications: 600mcg B12 SQ weekly (first injection was last week)

ULTRASONOGRAPHIC EXAMINATION OF THE ABDOMEN

Urinary System

The urinary bladder, trigone, and pelvic urethra are normal in thickness and the mucosal surface is smooth. The bladder lumen is moderately distended with anechoic urine. No masses, inflammatory changes or calculi are observed. Ureteral papillae and visualized portion of the proximal urethra, visible to a depth of 2 cm, are normal.

The prostate is normal in size (0.78 cm in width) and shape. Parenchyma is homogenous. The prostatic urethra appears normal without evidence of dilation or obstruction.

The left kidney is normal size (4.90 cm in length); normal shape and architecture with smooth peripheral margins. There is a normal 1:3 cortex to medulla ratio with normal corticomedullary distinction. There is no evidence of pyelectasia, nephroliths, infarcts or hydronephrosis. Renal vasculature is normal.

The right kidney is normal size (5.40 cm in length); normal shape and architecture with smooth peripheral margins. There is a normal 1:3 cortex to medulla ratio with normal corticomedullary distinction. There is no evidence of pyelectasia, nephroliths, infarcts or hydronephrosis. Renal vasculature is normal.

Adrenal Glands

The left adrenal gland is normal size (0.38 cm at cranial pole) (0.44 cm at caudal pole) (1.79 cm in length); normal shape; homogenous parenchyma. The glandular echogenicity and detail are unremarkable. Capsule, cortex, and medullary definition are normal. The phrenicoabdominal vein and surrounding vasculature are normal.

The right adrenal gland is normal size (0.51 cm at cranial pole) (0.34 cm at caudal pole) (1.35 cm in length); normal shape; homogenous parenchyma. The glandular echogenicity and detail are unremarkable. Capsule, cortex, and medullary definition are normal. The phrenicoabdominal vein and surrounding vasculature are normal.

Spleen

The spleen is normal in size (1.13 cm in width at the level of the hilus) with a normal capsular contour. There is appropriate echogenicity and echotexture. No focal lesions are observed. Splenic vasculature is normal.

Liver



PATIENT

Hugh Brock

SPECIES

Canine

BREED

Cavalier

SEX

Neutered Male

AGE

10/1/2014

WEIGHT

19 lbs

INTERPRETED BY

Andrea Nicastro,
DVM, Diplomate ACVIM
(Small Animal Internal
Medicine)

**IMAGING
PERFORMED BY**

Andrea Nicastro,
DVM, Diplomate ACVIM
(Small Animal Internal
Medicine)

HOSPITAL NAME

Olde Towne VC

REFERRING VET

Dr. Kelli Klein

INVOICE

10871

DATE

5/6/22

The liver is subjectively normal in size with normal contours and structure. There is appropriate echogenicity and echotexture. No overt structural evidence of inflammatory, infiltrative, or regenerative pathology is evident. Vascular and biliary tracts are of normal volume with no evidence of congestion. No pathological hepatic lymphadenopathy observed.

The gall bladder lumen is moderately distended. The wall is thin and smooth. Luminal contents are anechoic. The cystic and common bile ducts are normal/not seen.

Gastrointestinal

The stomach and intestine are free of stasis and exhibit normal peristaltic activity. The gastric lumen is not distended. The gastric wall and pylorus are normal in thickness with a normal layering pattern. The pyloric outflow tract is patent. The small intestinal lumen is not dilated. The small intestinal wall thickness is normal with a normal layering pattern and appropriate mural detail. Discreet masses are not identified. The colonic wall is normal. The lumen of the descending colon contains shadowing fecal material. There is no evidence of an obstructive pattern.

Pancreas

The region of the pancreas is isoechoic relative to surrounding omental fat. No obvious parenchymal abnormalities are observed. There is no evidence of regional inflammation or effusion.

Free Abdomen

The peritoneal cavity is normal. There is no evidence of inflammation or effusion. The abdominal lymph nodes are normal/not visible.

Other

A brief echocardiogram reveals no evidence of pericardial effusion or obvious right atrial/auricular mass.

ULTRASONOGRAPHIC FINDINGS

Primary Findings

- Unremarkable abdomen

INTERPRETATION OF THE FINDINGS & FURTHER RECOMMENDATIONS

Treatment for exocrine pancreatic insufficiency is recommended, including the following:

1. Pancreatic enzymes
2. Empirical treatment for small intestinal bacterial overgrowth (i.e., 4-week course of tylosin)
3. Prescription diet such as Purina EN

Given the results of the resting cortisol level, consider a full ACHT stimulation test or a repeat resting cortisol level once the exocrine pancreatic insufficiency is well-controlled.

If GI signs persist despite appropriate treatment, a more advance GI work-up (i.e., GI biopsies) may be warranted.



PATIENT

Hugh Brock

SPECIES

Canine

BREED

Cavalier

SEX

Neutered Male

AGE

10/1/2014

WEIGHT

19 lbs

INTERPRETED BY

Andrea Nicastro,
DVM, Diplomate ACVIM
(Small Animal Internal
Medicine)

**IMAGING
PERFORMED BY**

Andrea Nicastro,
DVM, Diplomate ACVIM
(Small Animal Internal
Medicine)

HOSPITAL NAME

Olde Towne VC

REFERRING VET

Dr. Kelli Klein

INVOICE

10871

DATE

5/6/22





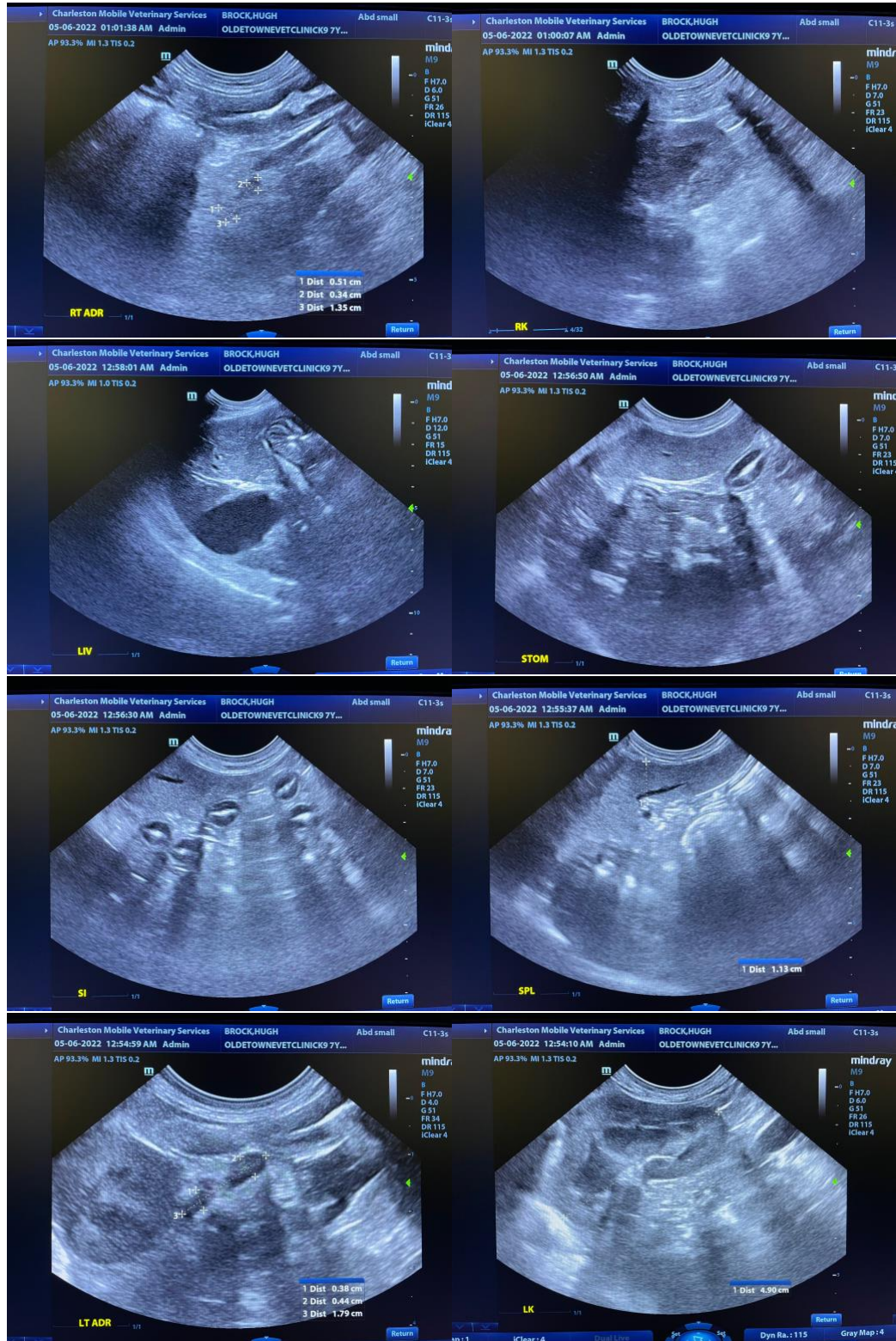

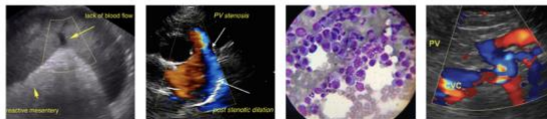

PATIENT

Hugh Brock

SPECIES

Canine

BREED

Cavalier

SEX

Neutered Male

AGE

10/1/2014

WEIGHT

19 lbs

INTERPRETED BY

Andrea Nicastro,
DVM, Diplomate ACVIM
(Small Animal Internal
Medicine)

**IMAGING
PERFORMED BY**

Andrea Nicastro,
DVM, Diplomate ACVIM
(Small Animal Internal
Medicine)

HOSPITAL NAME

Olde Towne VC

REFERRING VET

Dr. Kelli Klein

INVOICE

10871

DATE

5/6/22



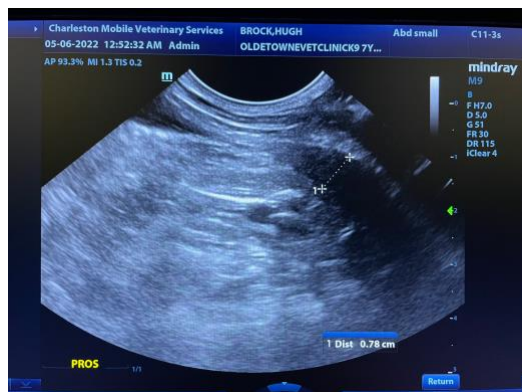

The information and recommendations provided are based on the images presented by the referring veterinarian/sonographer. No evaluation can be communicated regarding pathology that was not visible in the image/video clips provided.

Thank you for this referral. If the clinical or image interpretation does not parallel your findings or if I can be of any further assistance, please contact me.

Andrea Nicastro, DVM, Diplomate DACVIM (Small Animal Internal Medicine)
info@SonoPath.com