

PATIENT PRESENTING CLINICAL SIGNS

PATIENT Dylan Meaney
SPECIES Canine
BREED Cairn Terrier
SEX Neutered Male
AGE 9/10/10
WEIGHT 22 Lbs

Normal PE
 Having episodes of turning and "looking" and biting near rear end
 Has had MRI, AUS, BW, testosterone assay, and all is normal
 Treated by neuro with 6 weeks of cefpo (for possible disco) and prednisone for two weeks with improvement but about 3 weeks after stopping meds symptoms have started to return
 Normal labs.

No medications - has been on prednisone, gabapentin, NSAID (not at the same time as pred), cefpo

ULTRASONOGRAPHIC EXAMINATION OF THE ABDOMEN

Urinary System

The urinary bladder and visible portion of the pelvic urethra are normal for the degree of luminal distension. The urine is anechoic with no evidence of debris. Cystic calculi and discrete masses are not observed. The region of the trigone and the proximal urethra, visible to a depth of 2-3 cm, are normal.

The prostate is normal in size (0.83 cm in width) and shape. Parenchyma is homogenous. The prostatic urethra appears normal without evidence of dilation or obstruction.

The left kidney is normal in size (4.81 cm) with a normal shape, smooth peripheral margins and normal internal architecture. There is minimal loss of corticomedullary distinction. Several hyperechoic shadowing diverticular foci are observed. There is no evidence of pyelectasia, infarcts or hydronephrosis. Renal vasculature is normal.

The left kidney is normal in size (4.86 cm) with a normal shape, smooth peripheral margins and normal internal architecture. There is minimal loss of corticomedullary distinction. Several hyperechoic shadowing diverticular foci are observed. There is no evidence of pyelectasia, infarcts or hydronephrosis. Renal vasculature is normal.

Adrenal Glands

The left adrenal gland is normal size (0.38 cm at cranial pole) (0.50 cm at caudal pole); normal shape; homogenous parenchyma. The glandular echogenicity and detail are unremarkable. Capsule, cortex, and medullary definition are normal. The phrenicoabdominal vein and surrounding vasculature are normal.

The right adrenal gland is normal size (0.76 cm at cranial pole) (0.45 cm at caudal pole) (1.88 cm in length); normal shape; homogenous parenchyma. The glandular echogenicity and detail are unremarkable. Capsule, cortex, and medullary definition are normal. The phrenicoabdominal vein and surrounding vasculature are normal.

Spleen

The spleen is normal in size (0.78 cm) with a normal capsular contour. There is appropriate echogenicity and echotexture. No focal lesions are observed. Splenic vasculature is normal.

Liver

The liver is subjectively normal in size with normal contours and structure. There is appropriate echogenicity and echotexture. No overt structural evidence of inflammatory, infiltrative or

INTERPRETED BY

Andrea Nicastro, DVM,
 Diplomate ACVIM
 (Small Animal Internal
 Medicine)

IMAGING PERFORMED BY

Andrea Nicastro, DVM,
 Diplomate ACVIM
 (Small Animal Internal
 Medicine)

HOSPITAL NAME

Olde Towne Vet Clinic

REFERRING VET

Dr. Kelli Klein

INVOICE

37101

DATE

4/25/22



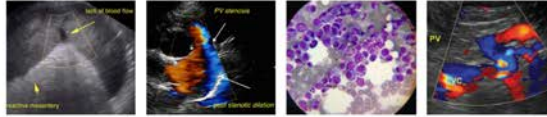

PATIENT

Dylan Meaney

SPECIES

Canine

BREED

Cairn Terrier

SEX

Neutered Male

AGE

9/10/10

WEIGHT

22 Lbs

INTERPRETED BY

Andrea Nicastro, DVM,
Diplomate ACVIM
(Small Animal Internal
Medicine)

**IMAGING
PERFORMED BY**

Andrea Nicastro, DVM,
Diplomate ACVIM
(Small Animal Internal
Medicine)

HOSPITAL NAME

Olde Towne Vet Clinic

REFERRING VET

Dr. Kelli Klein

INVOICE

37101

DATE

4/25/22

regenerative pathology is evident. Vascular and biliary tracts are of normal volume with no evidence of congestion. No pathological hepatic lymphadenopathy observed.

The gall bladder is of normal contours and contains some dependent echogenic debris. The wall is normal in thickness. No choleliths are observed. The cystic and common bile ducts are normal.

Gastrointestinal

The gastric lumen is mildly distended with ingesta. The gastric wall and pylorus are normal in thickness with a normal layering pattern. The pyloric outflow tract is patent. The small intestinal lumen is segmentally dilated with gas and chyme. The small intestinal wall thickness is normal with a normal layering pattern and appropriate mural detail. Discreet masses are not identified. The colonic wall is normal. No obstructive or overt infiltrative disease is noted.

Pancreas

The right limb of the pancreas is visible with normal curvilinear peripheral contours. The parenchyma is largely hyperechoic relative to surrounding omental fat and slightly mottled in appearance. The pancreatic duct is visible but not overtly dilated. There is no evidence of peripancreatic inflammation or effusion.

Free Abdomen

The peritoneal cavity is normal. There is no evidence of inflammation or effusion. The abdominal lymph nodes are normal/not visible.

Other

A brief echocardiogram reveals no evidence of pericardial effusion or obvious right atrial/auricular mass.

ULTRASONOGRAPHIC FINDINGS

- The pancreatic changes are most consistent with age-related parenchymal remodeling, potentially secondary to a prior inflammatory episode, early fibrosis or chronic pancreatitis.
- Minor age related renal changes with dystrophic mineralization

*An obvious cause for the patient's clinical signs is not identified in this study. Considerations include orthopedic/neurologic pain/disease, distal colonic lesion (i.e., polyp, small tumor), other.

INTERPRETATION OF THE FINDINGS & FURTHER RECOMMENDATIONS

- Consider a colonoscopy with colonic biopsies as further assessment for the patient's clinical signs.
- Pain medications (i.e., Gabapentin) can be considered in the interim.



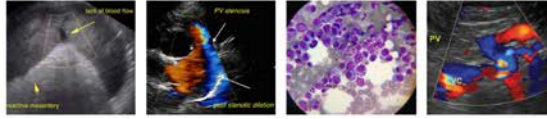

PATIENT

Dylan Meaney

SPECIES

Canine

BREED

Cairn Terrier

SEX

Neutered Male

AGE

9/10/10

WEIGHT

22 Lbs



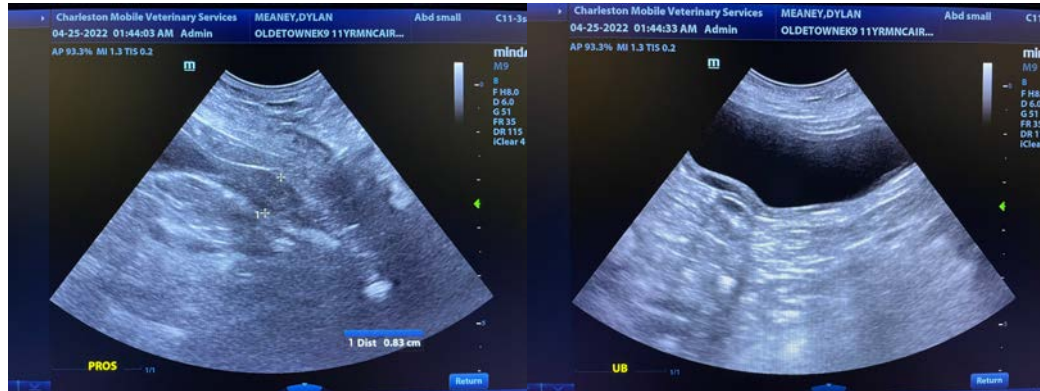

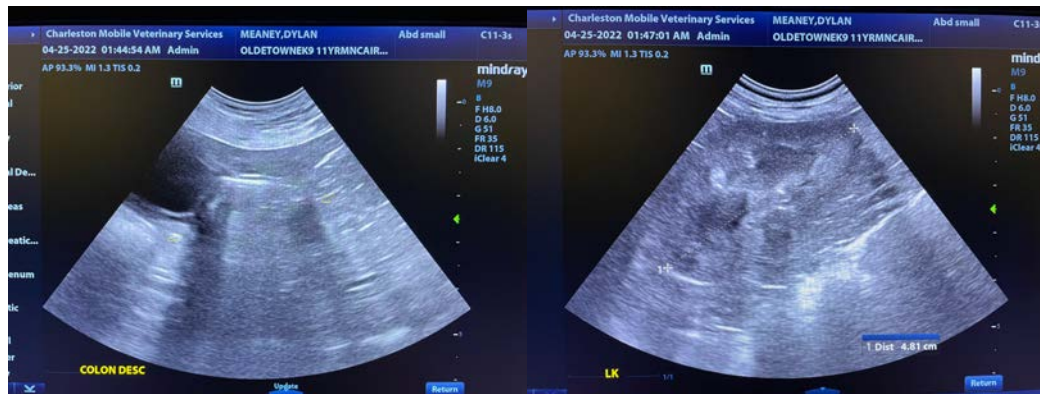

INTERPRETED BY

Andrea Nicastro, DVM,
Diplomate ACVIM
(Small Animal Internal
Medicine)

IMAGING PERFORMED BY

Andrea Nicastro, DVM,
Diplomate ACVIM
(Small Animal Internal
Medicine)

HOSPITAL NAME

Olde Towne Vet Clinic

REFERRING VET

Dr. Kelli Klein

INVOICE

37101

DATE

4/25/22





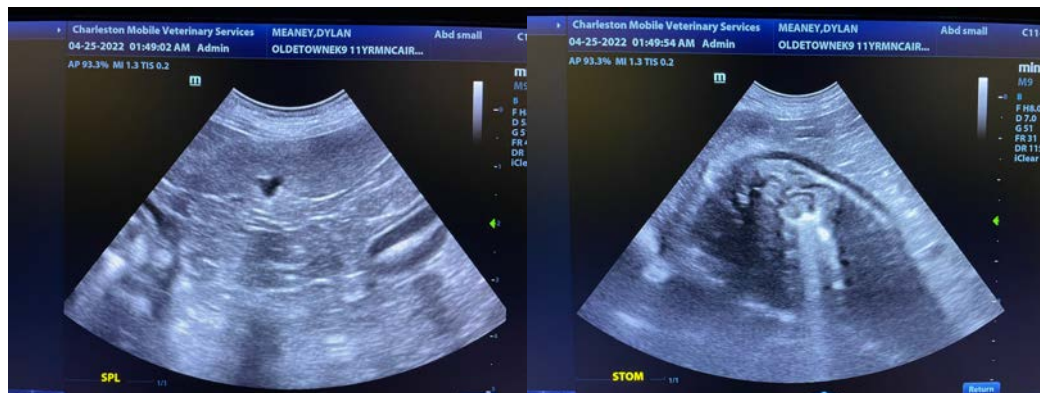

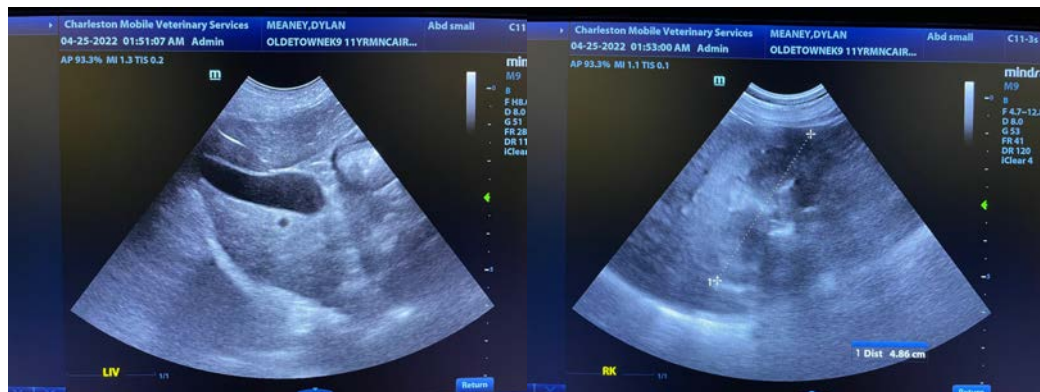

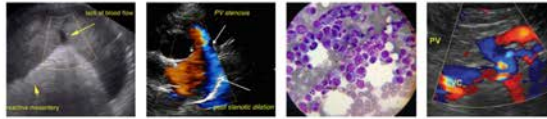

PATIENT

Dylan Meaney

SPECIES

Canine

BREED

Cairn Terrier

SEX

Neutered Male

AGE

9/10/10

WEIGHT

22 Lbs



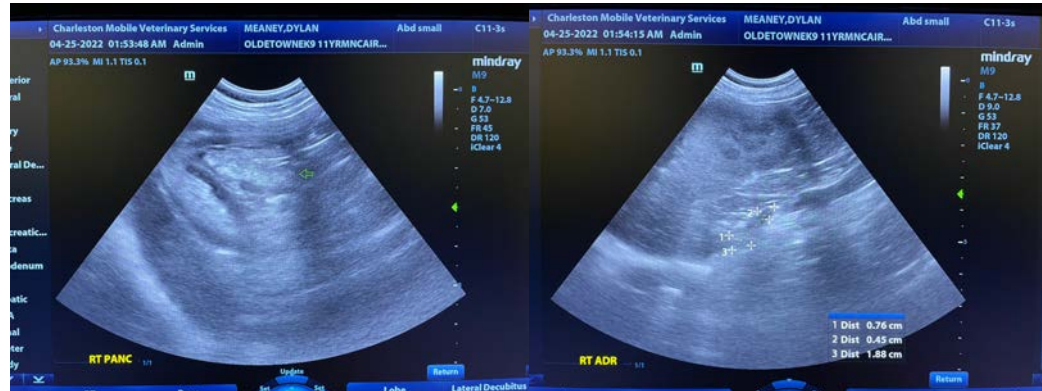

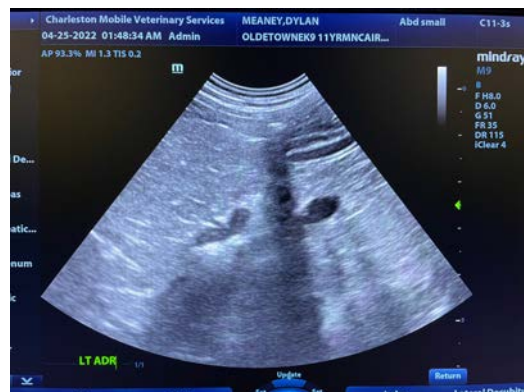

INTERPRETED BY

Andrea Nicastro, DVM,
Diplomate ACVIM
(Small Animal Internal
Medicine)

IMAGING PERFORMED BY

Andrea Nicastro, DVM,
Diplomate ACVIM
(Small Animal Internal
Medicine)

HOSPITAL NAME

Olde Towne Vet Clinic

REFERRING VET

Dr. Kelli Klein

INVOICE

37101

DATE

4/25/22

The information and recommendations provided are based on the images presented by the referring veterinarian/sonographer. No evaluation can be communicated regarding pathology that was not visible in the image/video clips provided.

Thank you for this referral. If the clinical or image interpretation does not parallel your findings or if I can be of any further assistance please contact me.

Andrea Nicastro, DVM, Diplomate DACVIM (Small Animal Internal Medicine)
info@SonoPath.com