



PATIENT

Krissy Miller

SPECIES

Canine

BREED

Golden Retriever

SEX

Spayed female

AGE

9 years

WEIGHT

58.9 lbs

INTERPRETED BY

Dr. Alicia Angosto
Guerrero

IMAGING PERFORMED BY

Nikki Wright

HOSPITAL NAME

Bush AH

REFERRING VET

Dr. Wright

INVOICE

69178

DATE

11/26/25

PRESENTING CLINICAL SIGNS

History: Healthy pet. pre-op AUS (screening).
Abnormal PE/Chem/CBC/UA Results: CBC/Chem/T4 - WNL

ULTRASONOGRAPHIC EXAMINATION OF THE ABDOMEN

Urinary System

The bladder lumen is poorly distended, and the urinary bladder wall appears thin and smooth. The urine is anechoic. Normal appearance of the proximal urethra and vesicoureteral junction. There are no calculi and no evidence of inflammatory or neoplastic changes.

The left kidney is normal in shape and size: 6.18x2.41 cm, and the thickness of the cortex is 0.44 cm, in the sagittal plane. The cortical is isoechoic compared to liver parenchyma. The corticomedullary ratio is normal and the corticomedullary definition is preserved. There is no evidence of pyelectasia, nephroliths or hydronephrosis.

The right kidney is normal in shape and size: 6.59x3.20 cm, and the thickness of the cortex is 0.53 cm, in the sagittal plane. The cortical is isoechoic compared to liver parenchyma. The corticomedullary ratio is normal and the corticomedullary definition is preserved. There is no evidence of pyelectasia, nephroliths or hydronephrosis.

Adrenal Glands

The left adrenal gland was only partially visualized, with the cranial pole measuring 0.62 cm. The right adrenal gland measures 0.63 cm at the cranial pole and 0.53 cm at the caudal pole.

Spleen

Splenic thickness is 2.05 cm. The parenchyma demonstrates normal echogenicity and fine homogeneous echotexture without focal parenchymal abnormalities. The splenic capsule is smooth and regular.

Liver

The liver is subjectively normal in size, with sharp edges and a regular contour. The liver parenchyma looks uniform and isoechoic compared to the falciform fat, with a normal echotexture. No hepatic lymphadenopathy is observed.

The gallbladder lumen is normally distended. The wall is thin and the contents are primarily anechoic. No evident dilation of the cystic duct or common bile duct is observed.

Gastrointestinal



PATIENT

Krissy Miller

SPECIES

Canine

BREED

Golden Retriever

SEX

Spayed female

AGE

9 years

WEIGHT

58.9 lbs

INTERPRETED BY

Dr. Alicia Angosto
Guerrero

IMAGING PERFORMED BY

Nikki Wright

HOSPITAL NAME

Bush AH

REFERRING VET

Dr. Wright

INVOICE

69178

DATE

11/26/25

The stomach contains a small amount of fluid and scant partially digested food, with mural thickness of 2.44 mm and preserved wall layering.

Pylorus: 4.45 mm. Duodenum: 4.61 mm. Jejunum: 2.86 mm. Ileum: 1.80 mm. No signs of inflammation, ileus, or foreign material are identified.

Colon: wall thickness 1.09 mm, containing formed feces in several segments.

Pancreas

The pancreatic regions evaluated did not show evidence of inflammation.

Peritoneal Cavity

No abdominal effusion or peritonitis is observed. Cranial mesenteric lymph nodes are not visualized, but the surrounding regions appeared unremarkable. The iliac trifurcation is normal.

ULTRASONOGRAPHIC FINDINGS

No significant abnormalities were detected.

INTERPRETATION OF THE FINDINGS & FURTHER RECOMMENDATIONS

A small amount of gastric fluid and residual digesta is common in healthy dogs and reflects normal secretory activity and variable gastric emptying times.

The left adrenal gland was only partially visualized, which represents a technical limitation and not a pathological change.

Overall, this scan is consistent with a normal pre-operative abdominal ultrasound in a clinically healthy patient.





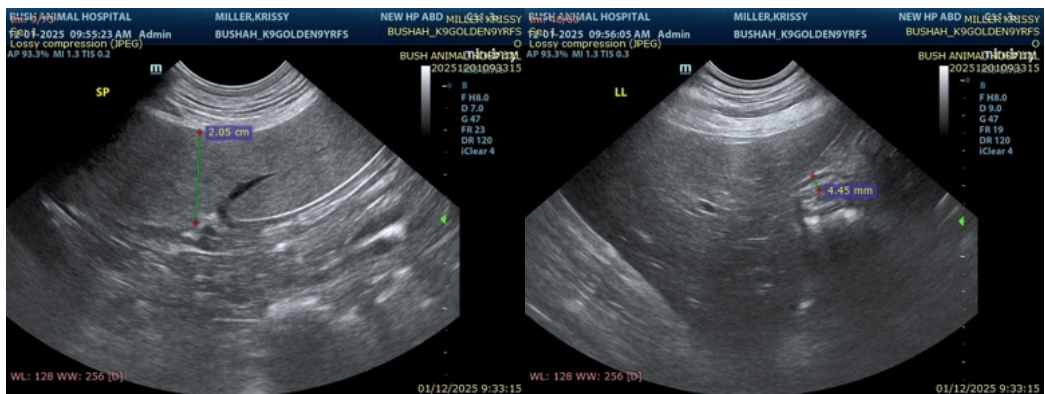

PATIENT

Krissy Miller

SPECIES

Canine

BREED

Golden Retriever

SEX

Spayed female

AGE

9 years

WEIGHT

58.9 lbs

INTERPRETED BY

Dr. Alicia Angosto Guerrero

IMAGING PERFORMED BY

Nikki Wright

HOSPITAL NAME

Bush AH

REFERRING VET

Dr. Wright

INVOICE

69178

DATE

11/26/25



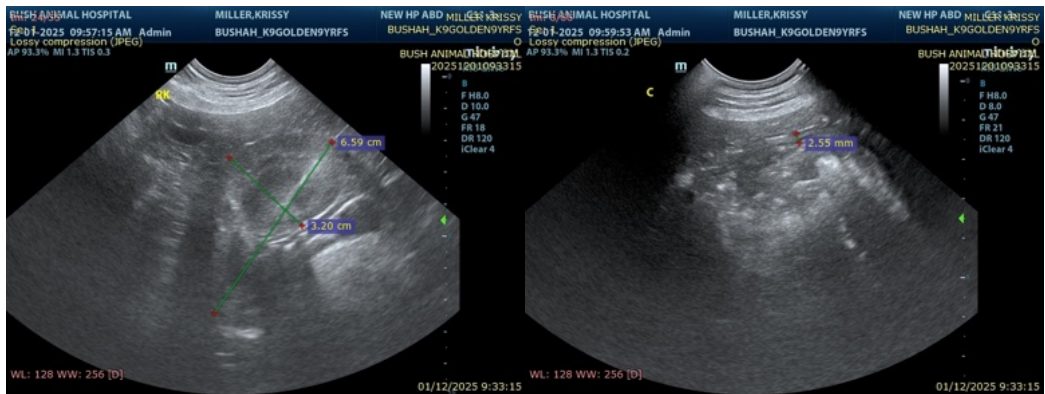

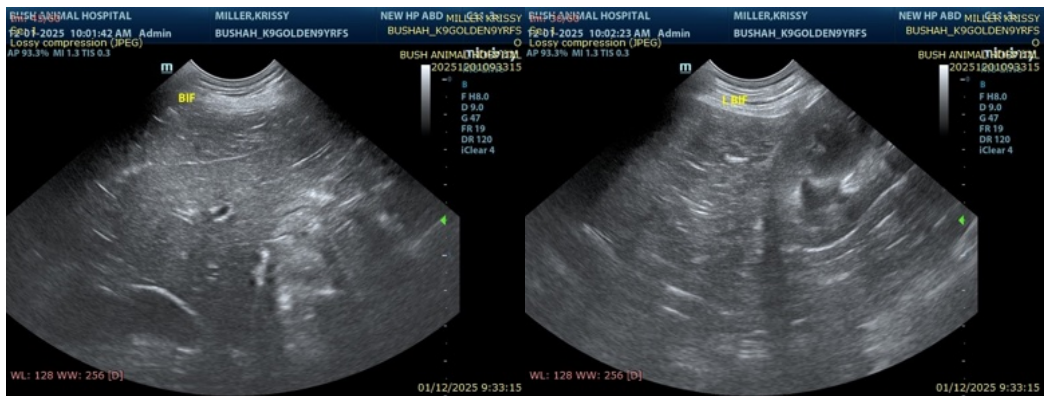

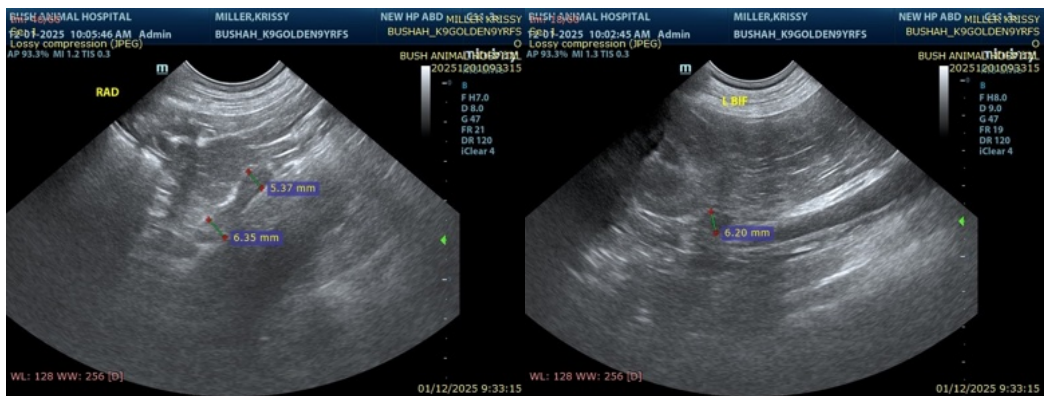

The information and recommendations provided are based on the images presented by the referring veterinarian/sonographer. No evaluation can be communicated regarding pathology that was not visible in the image/video clips provided.

Thank you for this referral. If the clinical or image interpretation does not parallel your findings or if I can be of any further assistance please contact me.

Alicia Angosto Guerrero, DMV, PgDip, MSc.

MV Esp Ultrasound in Domestic and Wild Animals



PATIENT

info@SonoPath.com

Krissy Miller

SPECIES

Canine

BREED

Golden Retriever

SEX

Spayed female

AGE

9 years

WEIGHT

58.9 lbs

INTERPRETED BY

Dr. Alicia Angosto
Guerrero

**IMAGING
PERFORMED BY**

Nikki Wright

HOSPITAL NAME

Bush AH

REFERRING VET

Dr. Wright

INVOICE

69178

DATE

11/26/25