



DATE 9/9/22
PRESENTING CLINICAL SIGNS
Mass along pad digit 3 right front
History of spinal cord injury and chronic urinary tract infections

INTERPRETED BY L.D. McGill, DVM, Ph.D, DACVP
CYTOLOGY SUBMISSION
FNA of Dermal

PATIENT
Nelson Macfadyen

OBSERVATIONS
Digital mass: Submitted are 5 excellent videos of moderate collections of cells from the digital mass along the pad on Nelson. The cellularity is mixed including neutrophils, lymphocytes, and scattered macrophages. There are scattered aggregates of cells that suggest macrophages and spindle cells. Characteristics of malignancy are not identified. The cellularity is most characteristic of chronic inflammation.

SPECIES
Canine

INTERPRETATION OF THE FINDINGS & FURTHER RECOMMENDATIONS
Digital mass - Pyogranulomatous inflammation with large numbers of lymphocytes.

BREED
French Bulldog

COMMENTS
The cellularity is most characteristic of an inflammatory process which is quite chronic in nature. The lymphocytes suggest chronicity and possible antigenicity from some type of infection or inflammatory agent. There are no changes that suggest sepsis or malignancy. Treatment with anti-inflammatory products or excision would be encouraged. A good prognosis is expected particularly if there is a good response to therapy.

SEX
Male Neutered

AGE
8y

WEIGHT
33 lbs

HOSPITAL NAME
Green Mountain Veterinary Hospital

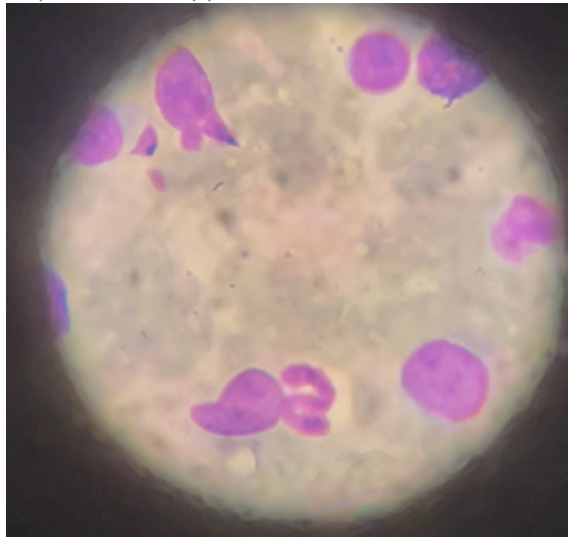

REFERRING VET
Dr. Robert Treat Jr.

Image shows a mixed collection with lymphocytes and a neutrophil collected from the digital lesion on Nelson. All of the cells support inflammation.

INVOICE NUMBER
40598



DATE 9/9/22 The information and recommendations provided are based on the images presented by the referring veterinarian. No evaluation can be communicated regarding pathology that was not visible in the image/video clips provided.

INTERPRETED BY L.D. McGill, DVM, Ph.D., DACVP Thank you for this referral. If the clinical or image interpretation does not parallel your findings or if I can be of any further assistance, please contact me.

L.D. McGill, DVM,
Ph.D., DACVP

L.D. McGill, DVM, Ph.D., DACVP
8288 Top of the World Drive
Cottonwood Heights, UT 84121
ldmcgill.vetpath@gmail.com
cell: 801-865-1220

PATIENT

Nelson Macfadyen

SPECIES

Canine

BREED

French Bulldog

SEX

Male Neutered

AGE

8y

WEIGHT

33 lbs

HOSPITAL NAME

Green Mountain
Veterinary Hospital

REFERRING VET

Dr. Robert Treat Jr.

INVOICE NUMBER

40598