



DATE **PRESENTING CLINICAL SIGNS**
5/4/22 Current meds: vetoryl 60mg 1C SID

CYTOLOGY SUBMISSION
FNA of Spleen

INTERPRETED BY

L.D. McGill, DVM,
Ph.D, DACVP

OBSERVATIONS

Spleen: Submitted are 6 excellent videos of minimal collections of cells from the spleen in Quinn. The cells present are red blood cells associated with a mixture of nucleated RBCs, lymphocytes, neutrophils and eosinophils. There were aggregates of platelets. There is no suggestion of malignancy in this collection. There is mild inflammation.

PATIENT

Quinn West

INTERPRETATION OF THE FINDINGS & FURTHER RECOMMENDATIONS

Spleen - Mild splenitis with a mixture of cells.

COMMENTS

SPECIES The cellularity is minimal but certainly not specific. There is no suggestion of malignancy or sepsis. There are changes that suggest possible inflammation. This could be primary inflammation in the spleen or secondary to other problems such as pancreatitis and enteritis or inflammation in other organs. Hemosiderin was identified. Continued evaluation of other organs for the potential of other inflammatory processes is encouraged.

Canine

BREED

Lab Mix

SEX

FS

AGE

11yrs

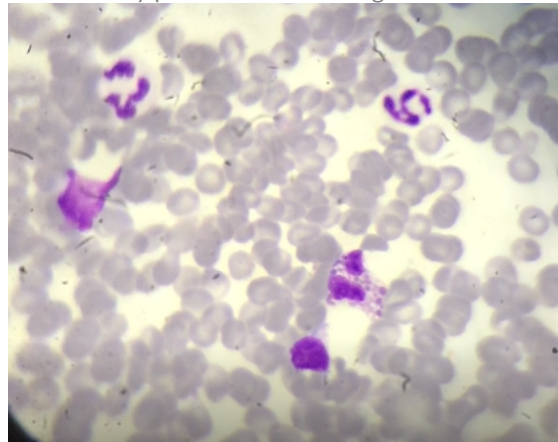

WEIGHT Image shows a representative collection of cells from the spleen in Quinn. There are 2 neutrophils, an eosinophil and probable lymphocytes. Most fields were no more cellular than this one.

50#

The information and recommendations provided are based on the images presented by the referring veterinarian. No evaluation can be communicated regarding pathology that was not visible in the image/video clips provided.

HOSPITAL NAME

ACC Flanders

Thank you for this referral. If the clinical or image interpretation does not parallel your findings or if I can be of any further assistance, please contact me.

REFERRING VET

Dr. Hallihan

L.D. McGill, DVM, Ph.D., DACVP
8288 Top of the World Drive
Cottonwood Heights, UT 84121
ldmcgill.vetpath@gmail.com
cell: 801-865-1220

INVOICE NUMBER

40514



DATE

5/4/22

INTERPRETED BY

L.D. McGill, DVM,
Ph.D, DACVP

PATIENT

Quinn West

SPECIES

Canine

BREED

Lab Mix

SEX

FS

AGE

11yrs

WEIGHT

50#

HOSPITAL NAME

ACC Flanders

REFERRING VET

Dr. Hallihan

INVOICE NUMBER

40514