



DATE **PRESENTING CLINICAL SIGNS**
4/18/22 Not Slightly irregular, firm, non-inflamed pink dermal mass of 4mm noted on Annual Exam. Owner noted about 1 month ago. Located on left plantar metacarpus.

INTERPRETED BY **CYTOLOGY SUBMISSION**
L.D. McGill, DVM, Ph.D., DACVP FNA of Dermal

PATIENT **OBSERVATIONS**
Calvin Harwood Dermal mass: Submitted are 7 excellent videos of minimal to moderate collections of cells from the dermal mass on Calvin. There is a mixed collection with keratinized cells and a mixture of inflammatory cells including neutrophils and macrophages. There are individualized sebaceous glands and a few small clumps of sebaceous glands. There is a background of protein and RBCs.

INTERPRETATION OF THE FINDINGS & FURTHER RECOMMENDATIONS
Dermal mass - Consistent with sebaceous gland adenoma and secondary chronic inflammation.

SPECIES **COMMENTS**
Canine The sebaceous glands are strongly suggestive of a sebaceous gland adenoma. The inflammation is likely secondary. The keratinized cells can be secondary to the inflammation from the growth. Excision of the mass is expected to result in a favorable prognosis.

BREED

LabX

SEX

Male Neutered

AGE

10y

WEIGHT

122#

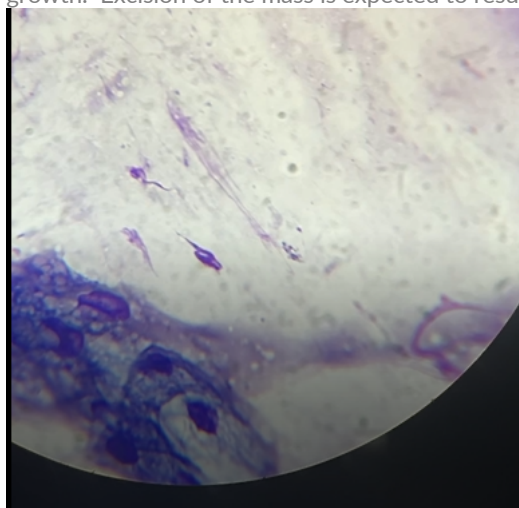

Image shows a few sebaceous gland cells collected from Calvin. The inflammation is not represented in this image.

HOSPITAL NAME **The information and recommendations provided are based on the images presented by the referring veterinarian. No evaluation can be communicated regarding pathology that was not visible in the image/video clips provided.**

Rotterdam Veterinary Hospital

Thank you for this referral. If the clinical or image interpretation does not parallel your findings or if I can be of any further assistance, please contact me.

REFERRING VET **L.D. McGill, DVM, Ph.D., DACVP**

Dr. Allyson Corr

8288 Top of the World Drive
Cottonwood Heights, UT 84121
ldmcgill.vetpath@gmail.com
cell: 801-865-1220

INVOICE NUMBER

40506



DATE

4/18/22

INTERPRETED BY

L.D. McGill, DVM,
Ph.D, DACVP

PATIENT

Calvin Harwood

SPECIES

Canine

BREED

LabX

SEX

Male Neutered

AGE

10y

WEIGHT

122#

HOSPITAL NAME

Rotterdam Veterinary
Hospital

REFERRING VET

Dr. Allyson Corr

INVOICE NUMBER

40506